

Buccinator



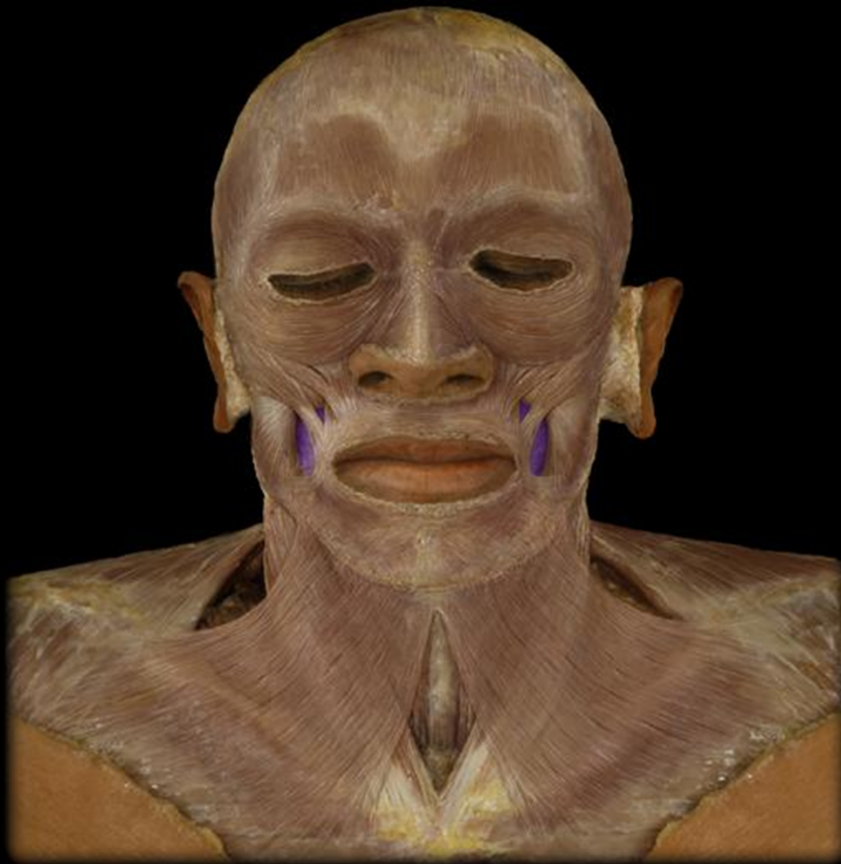

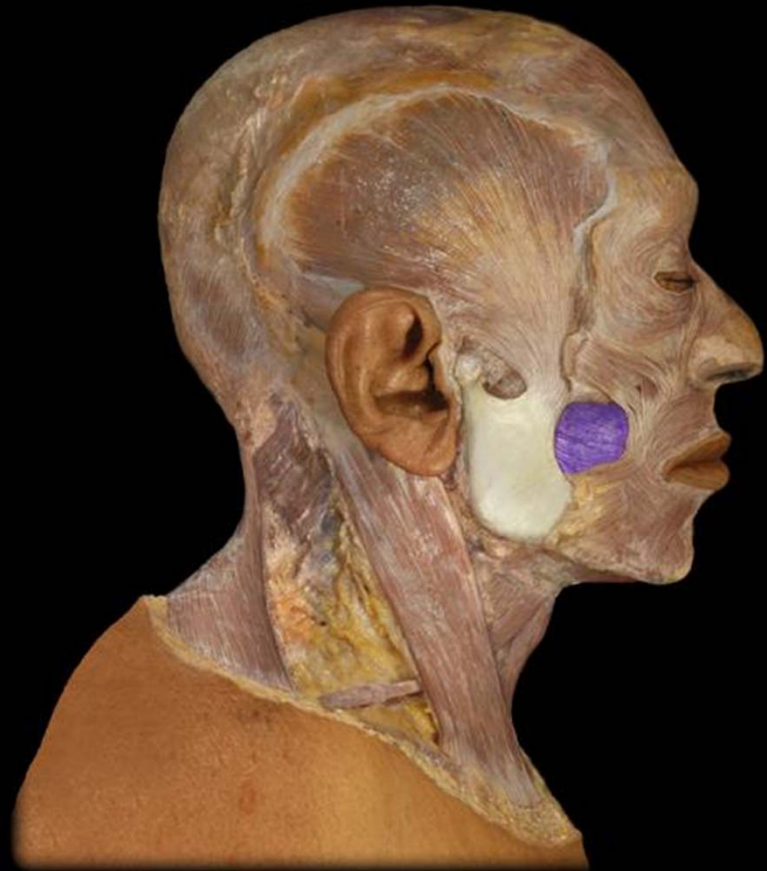

Buccinator



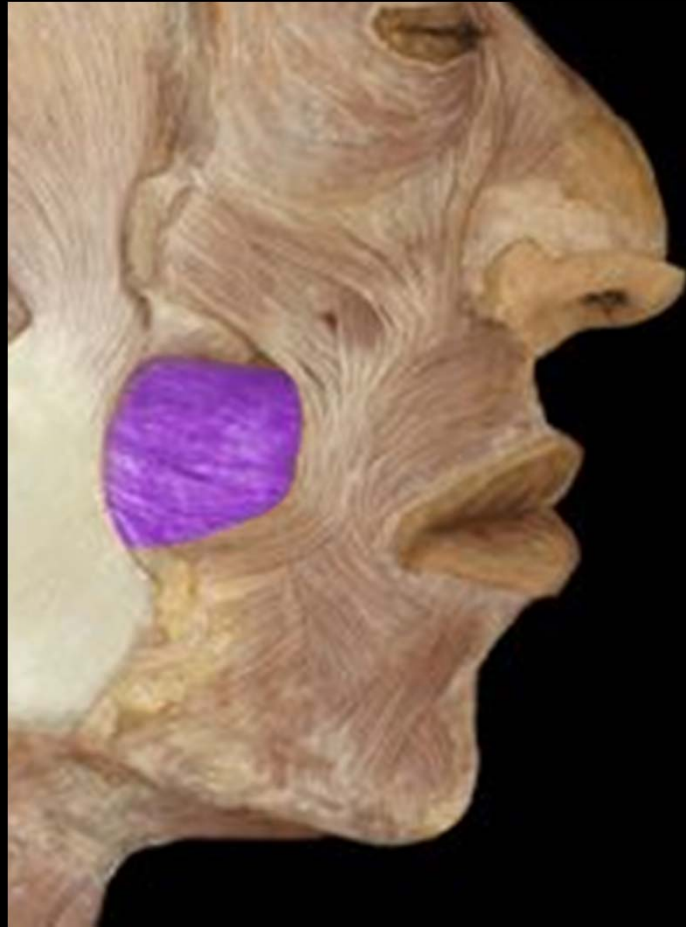

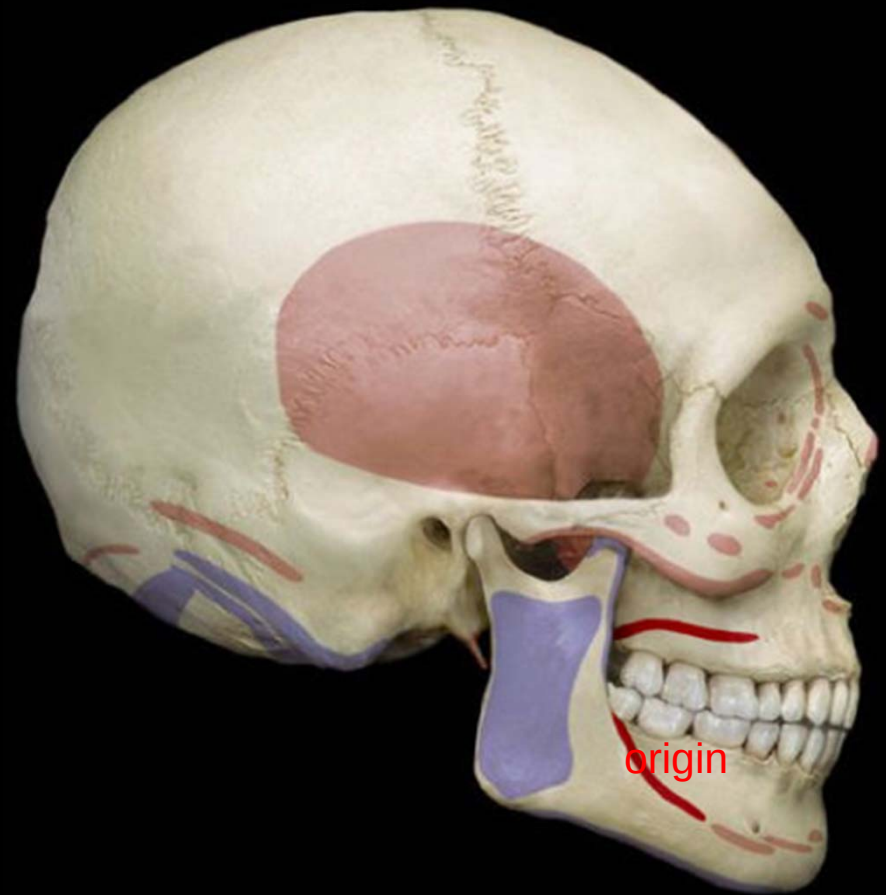

Platysma

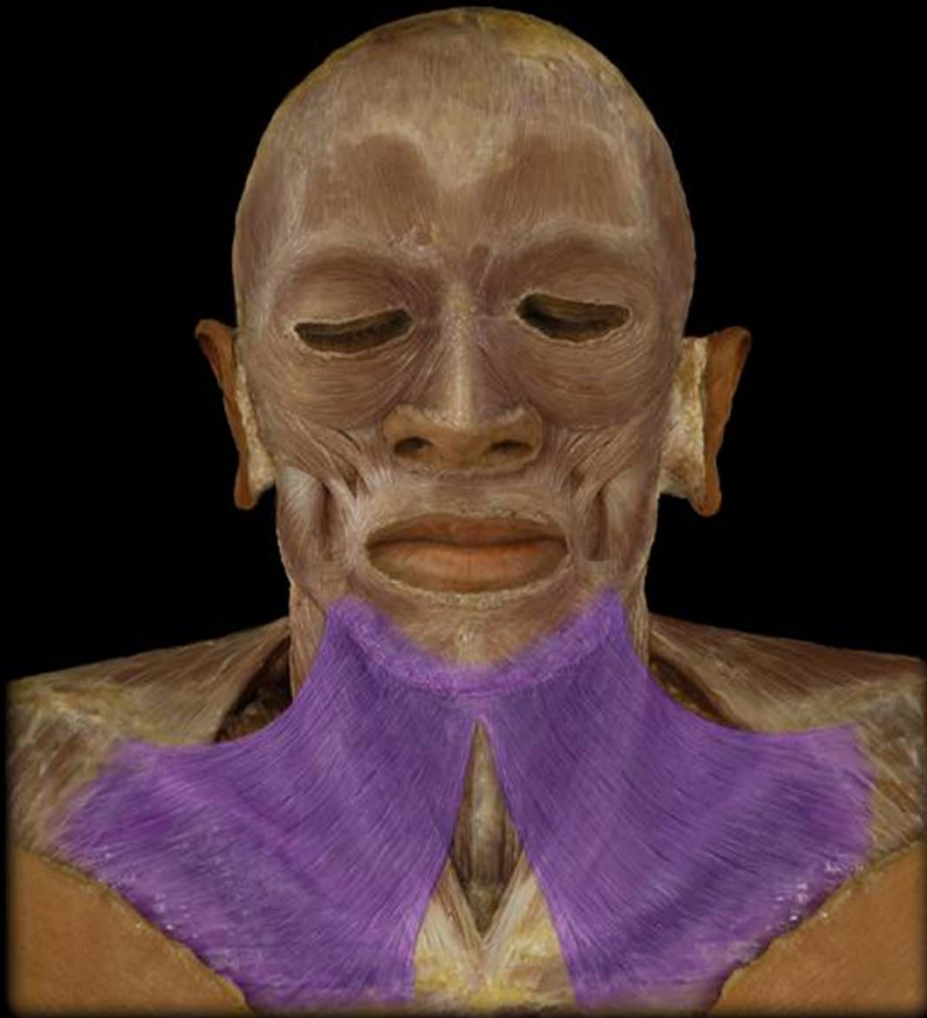

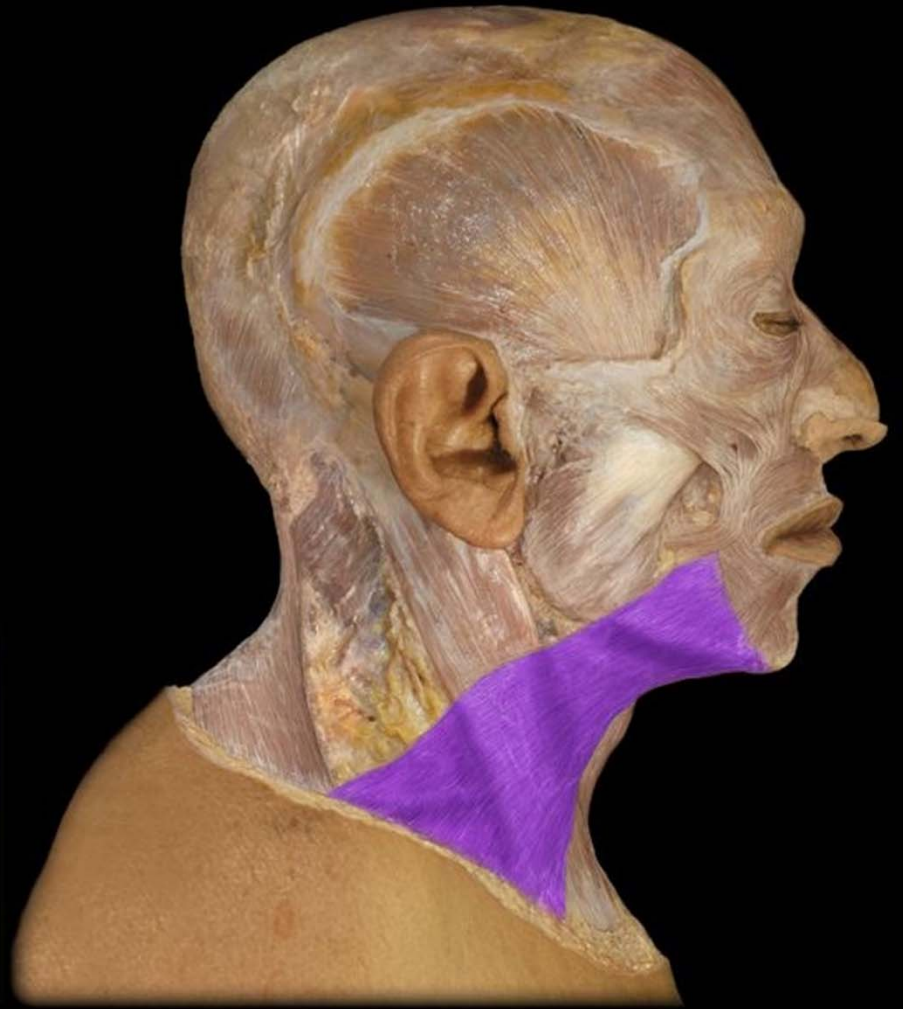

Platysma

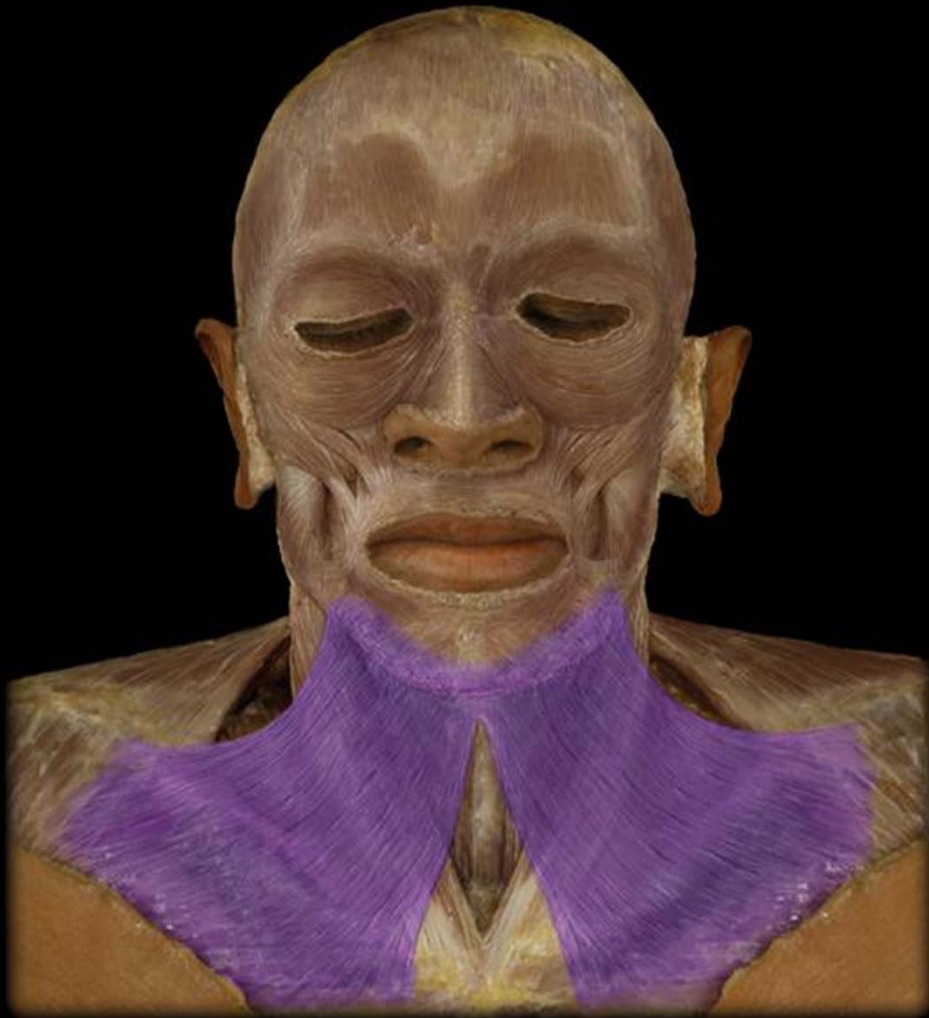

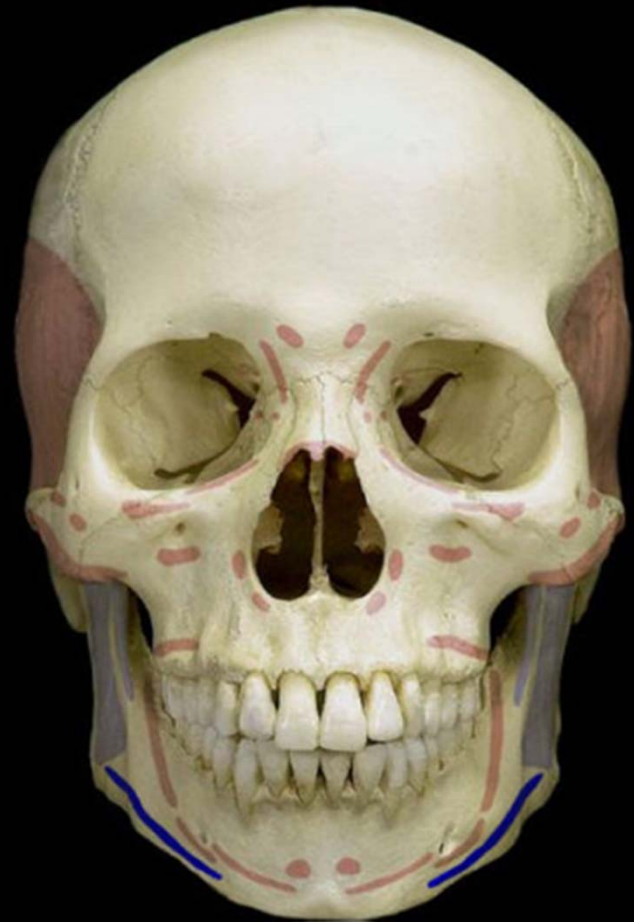

Insertion

Temporalis



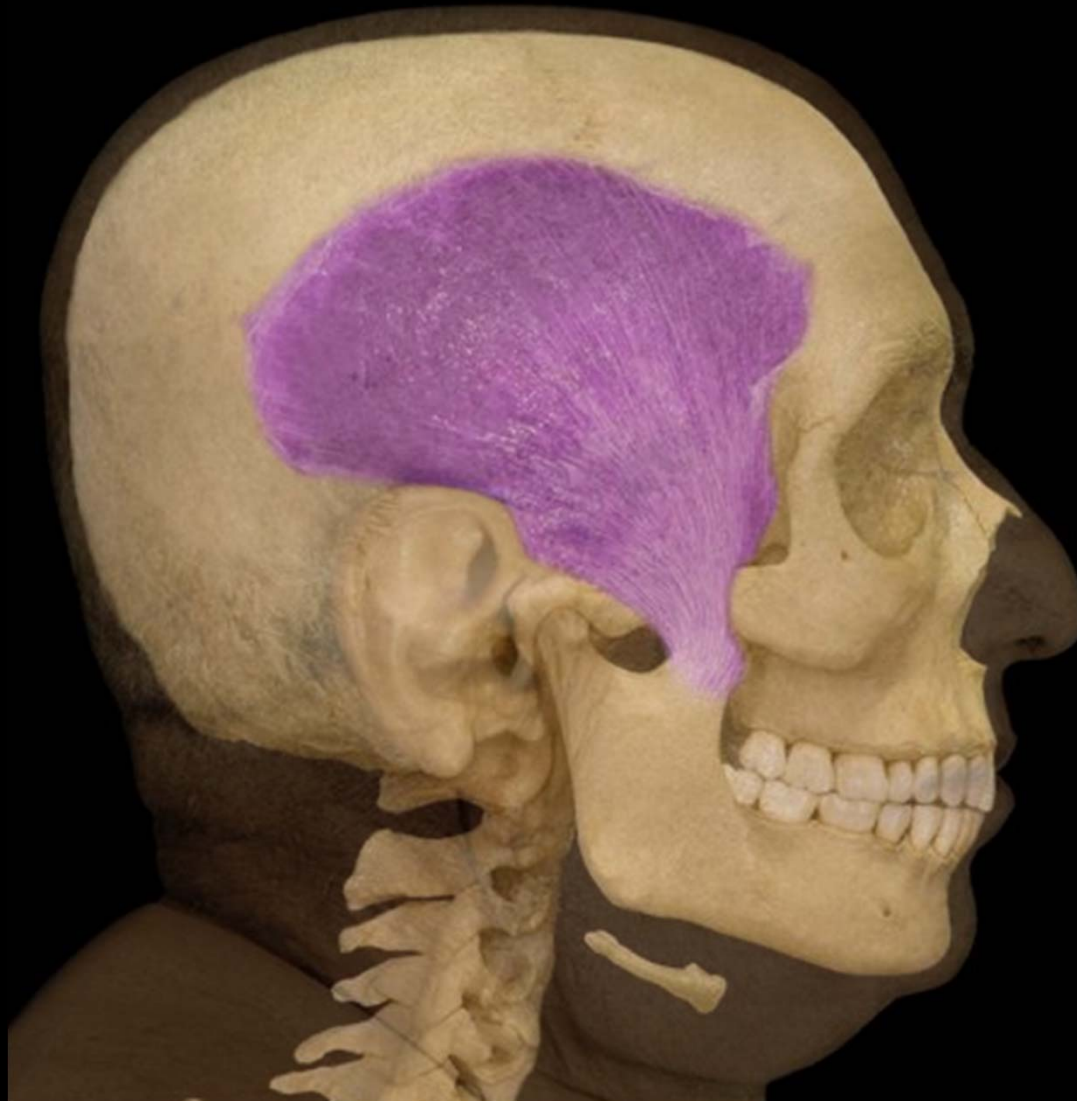

Temporalis



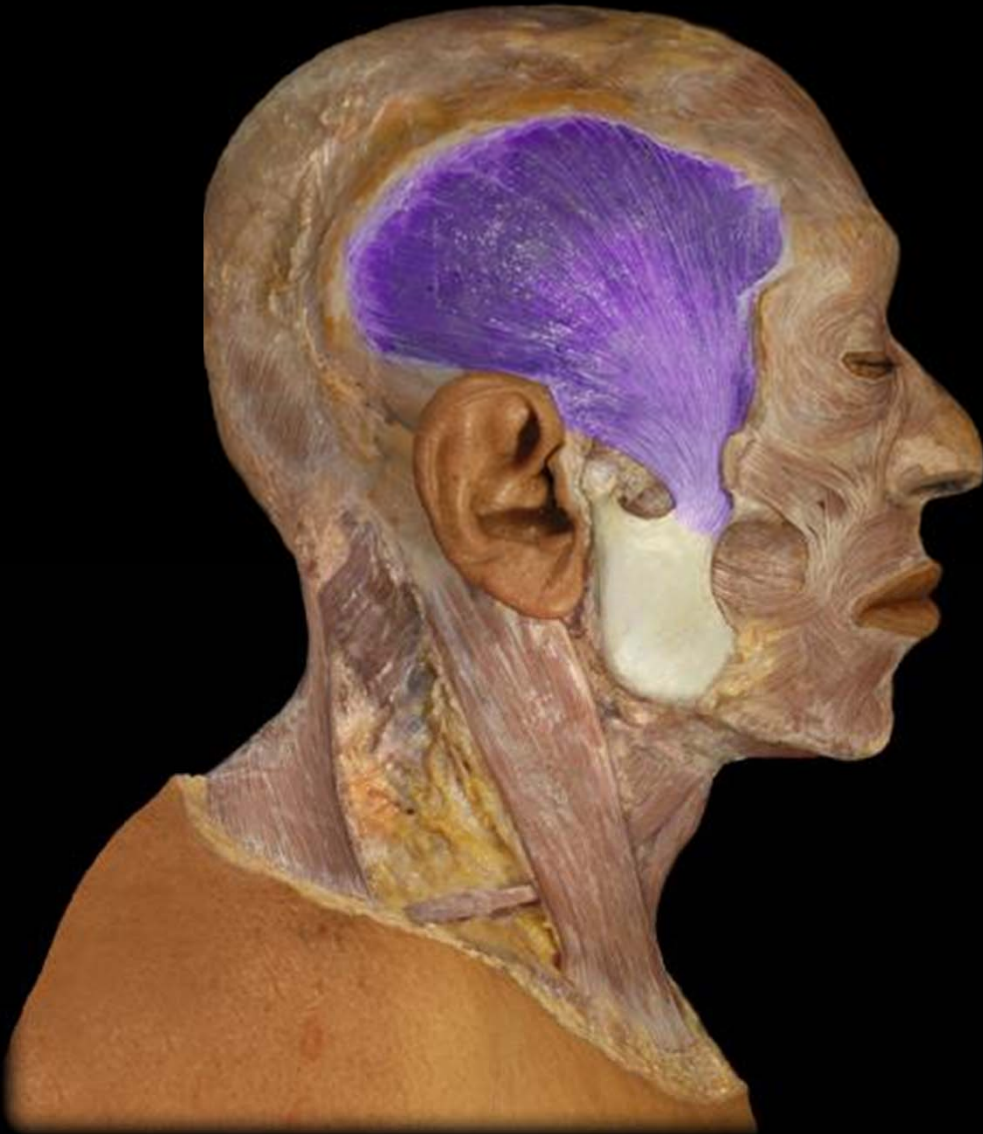

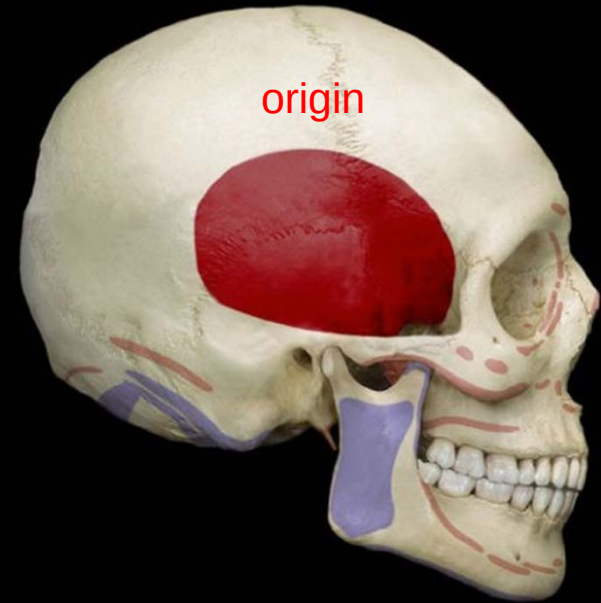

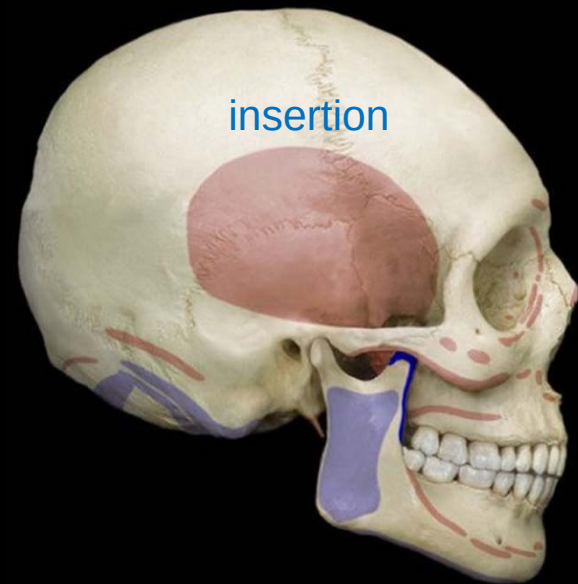

Masseter



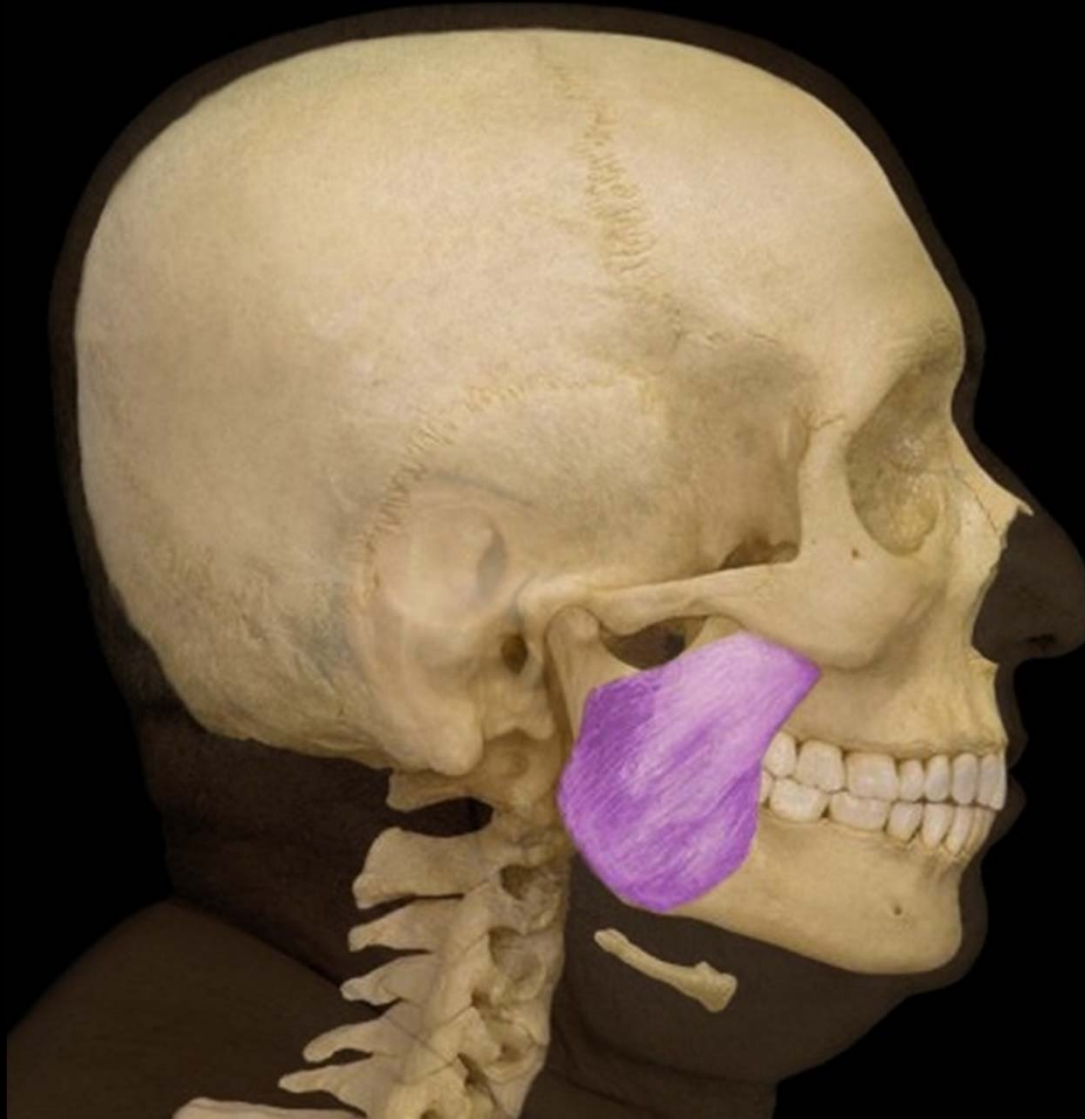

Masseter



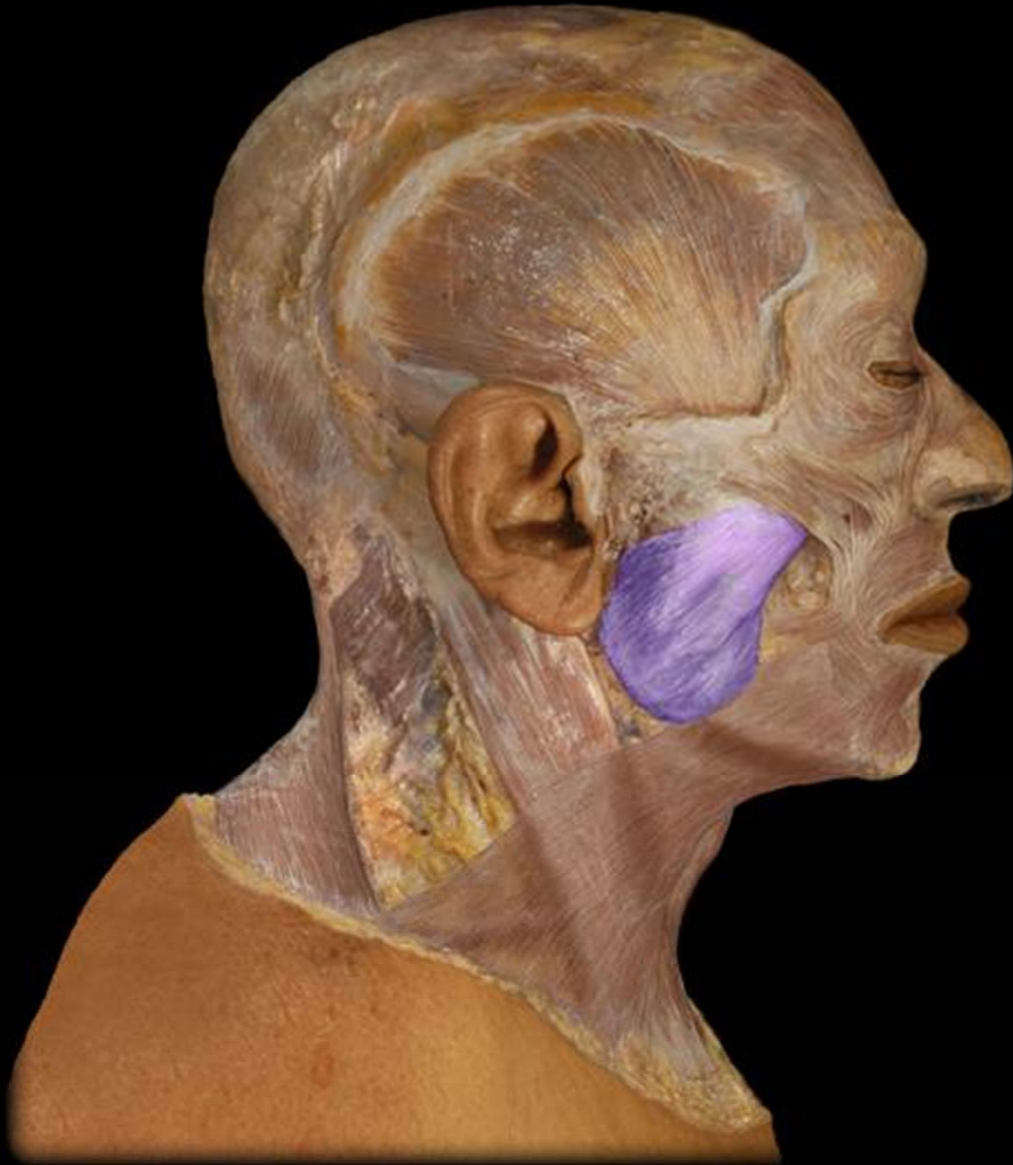

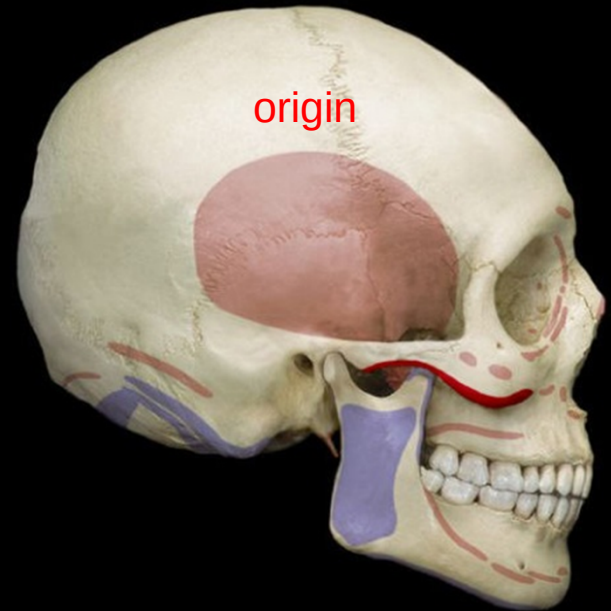

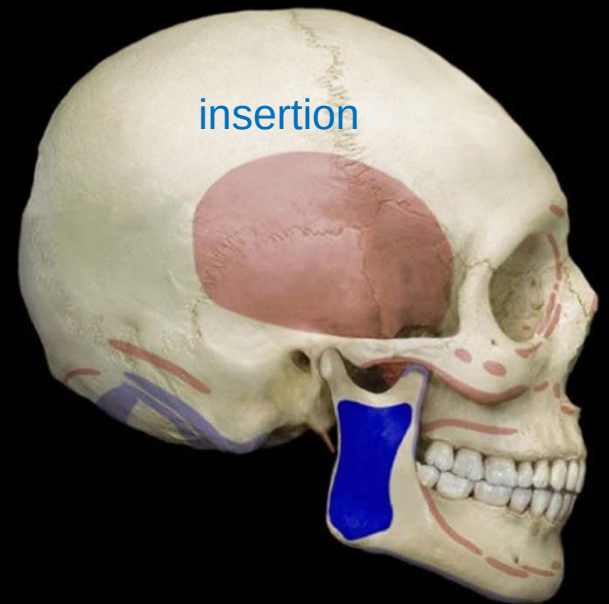

Neck Flexor - Sternocleidomastoid



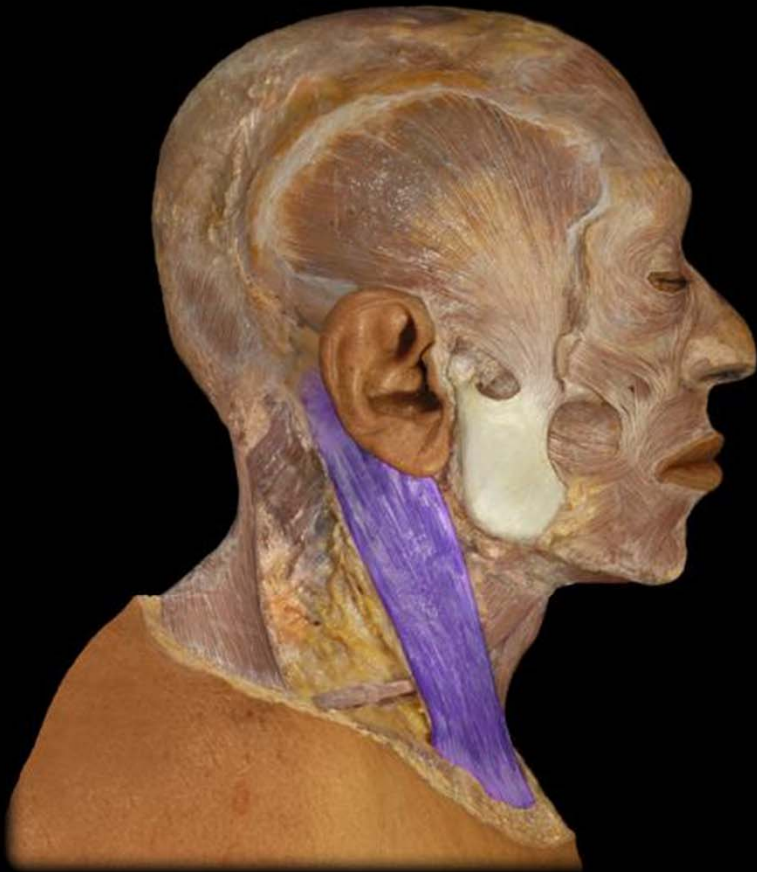

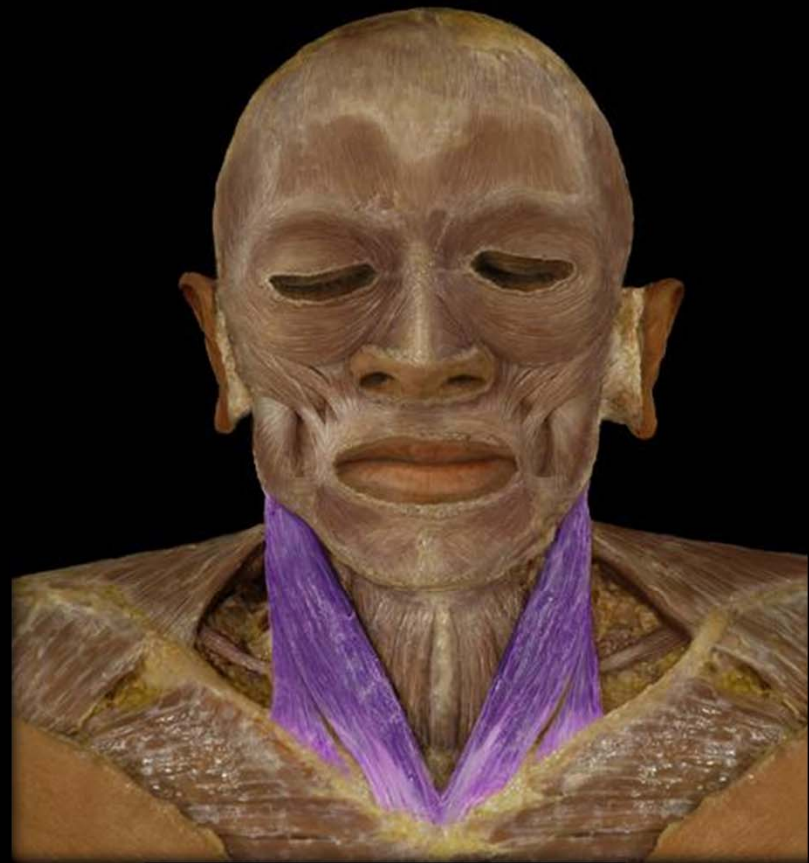

Neck Flexor - Sternocleidomastoid



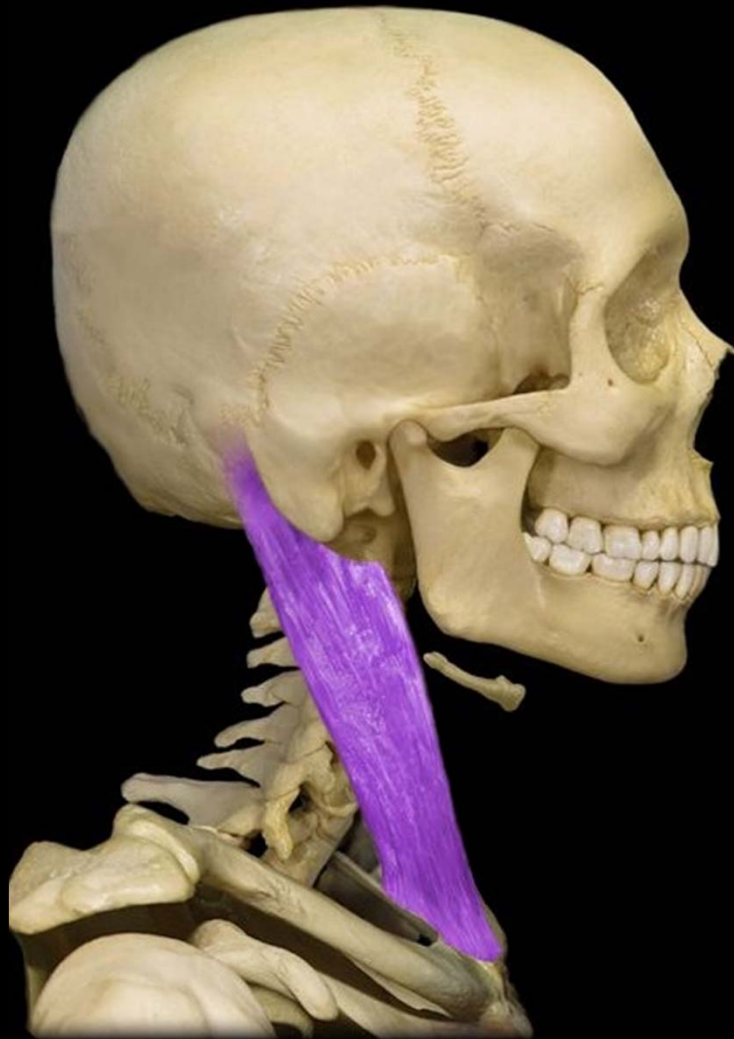

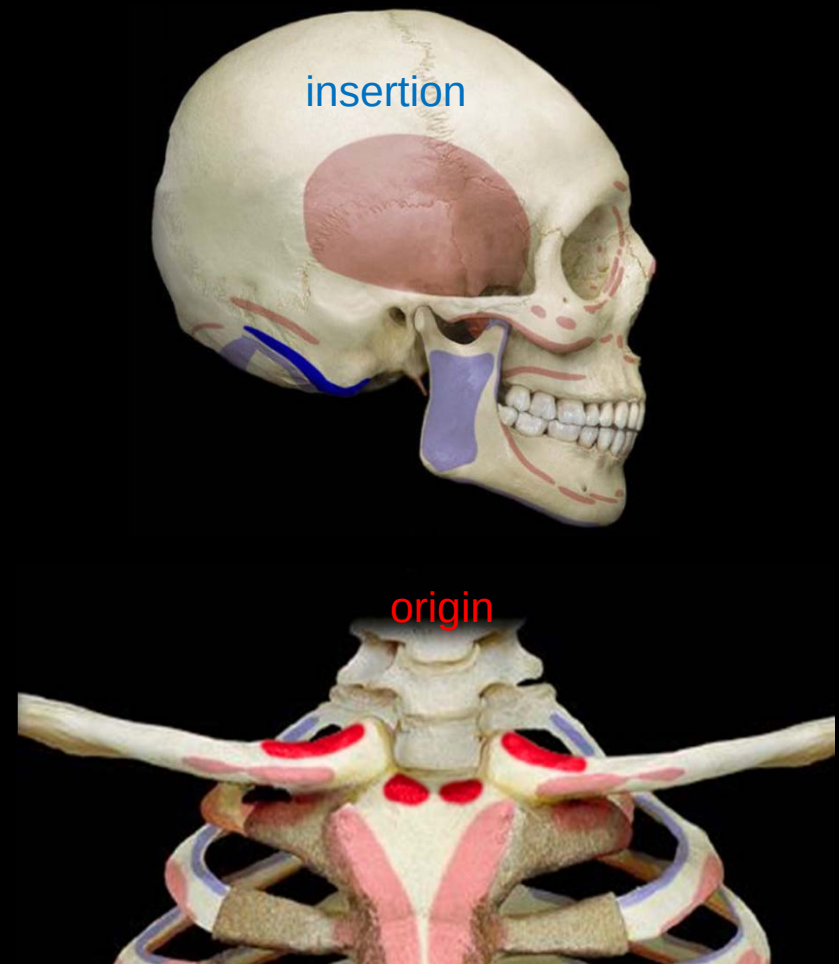

Neck Extensor - Trapezius



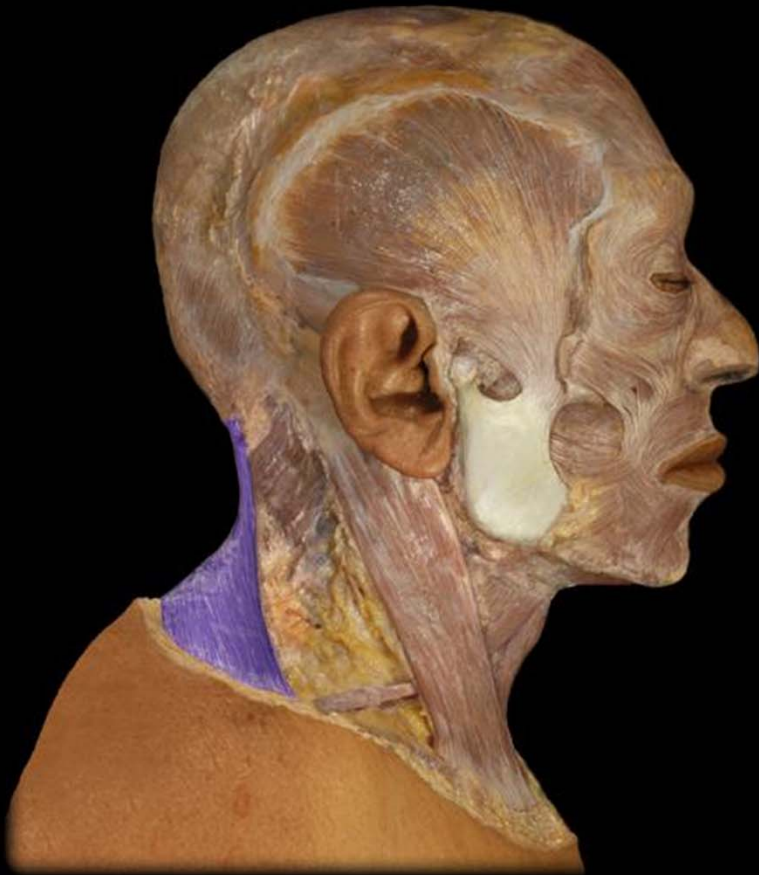

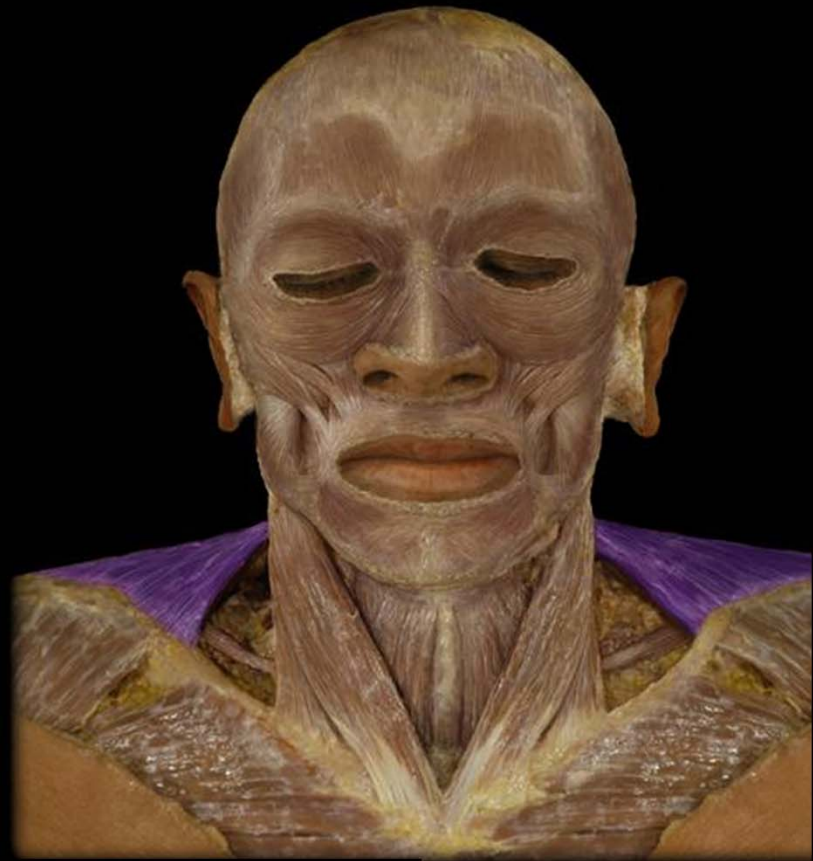

Neck Extensor - Trapezius



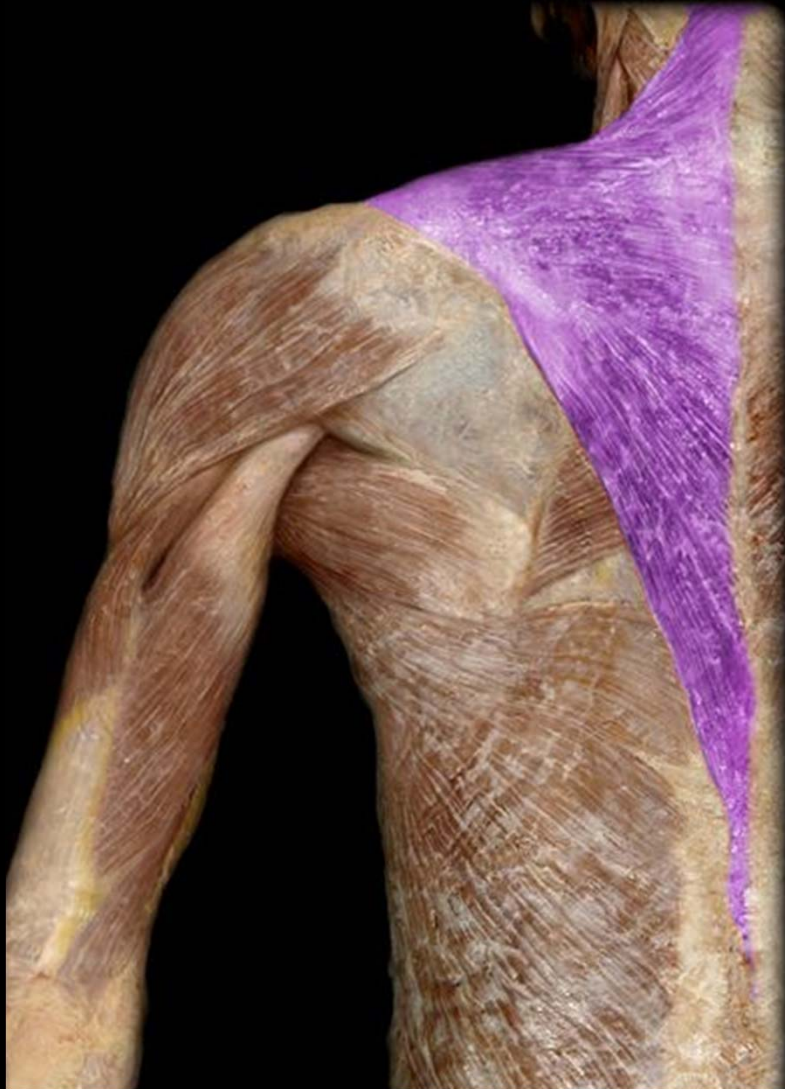

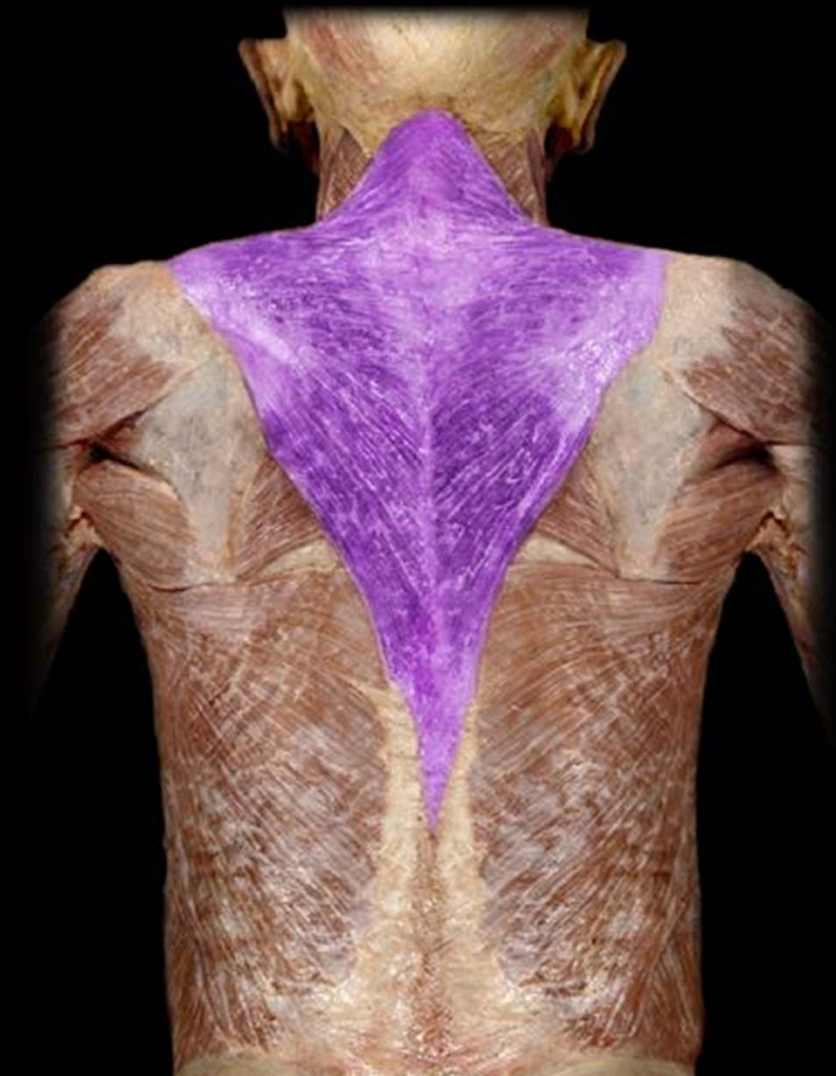

Trapezius



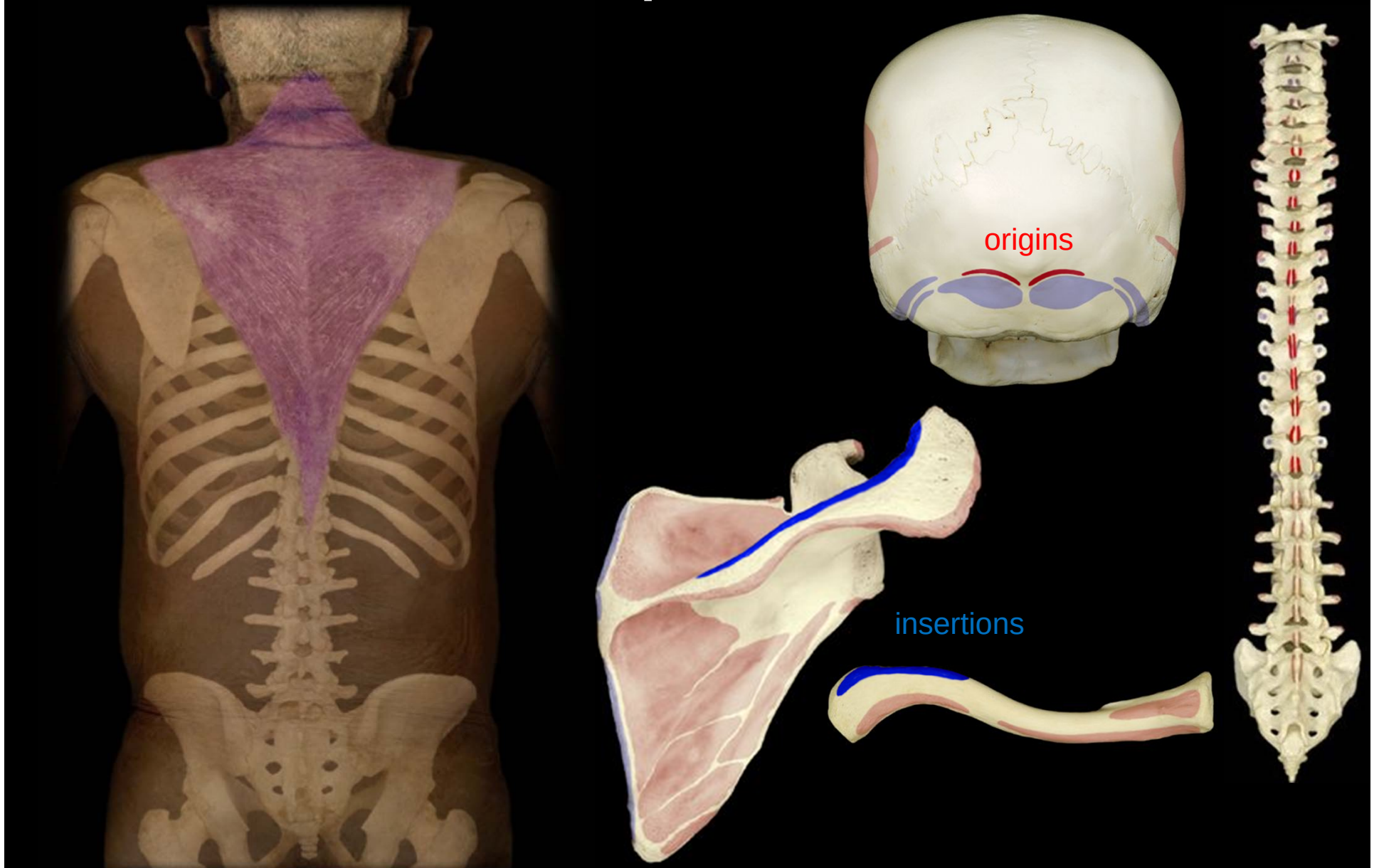

External Intercostals



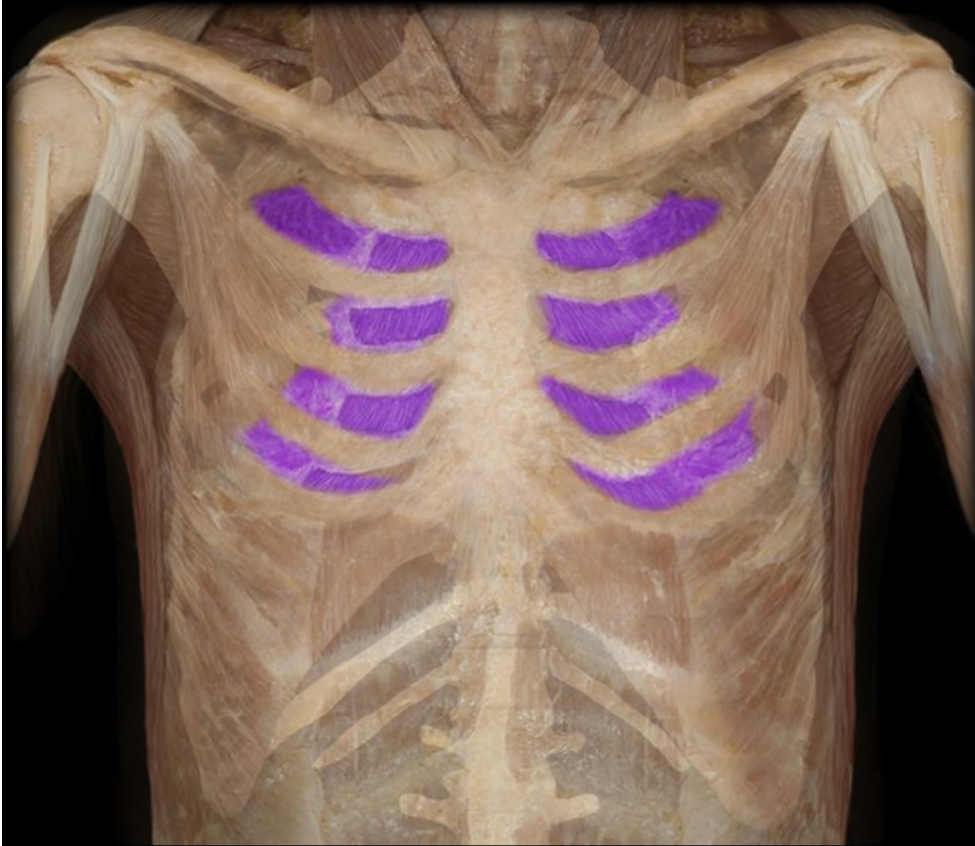

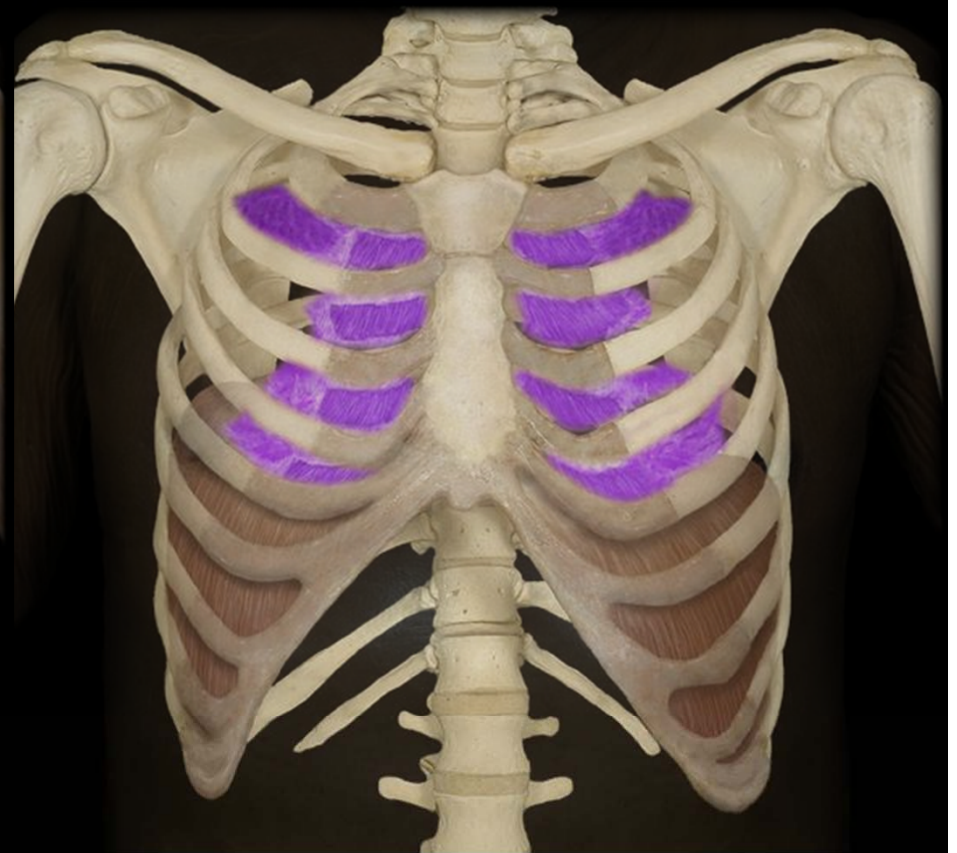

External Intercostals

origins

insertions



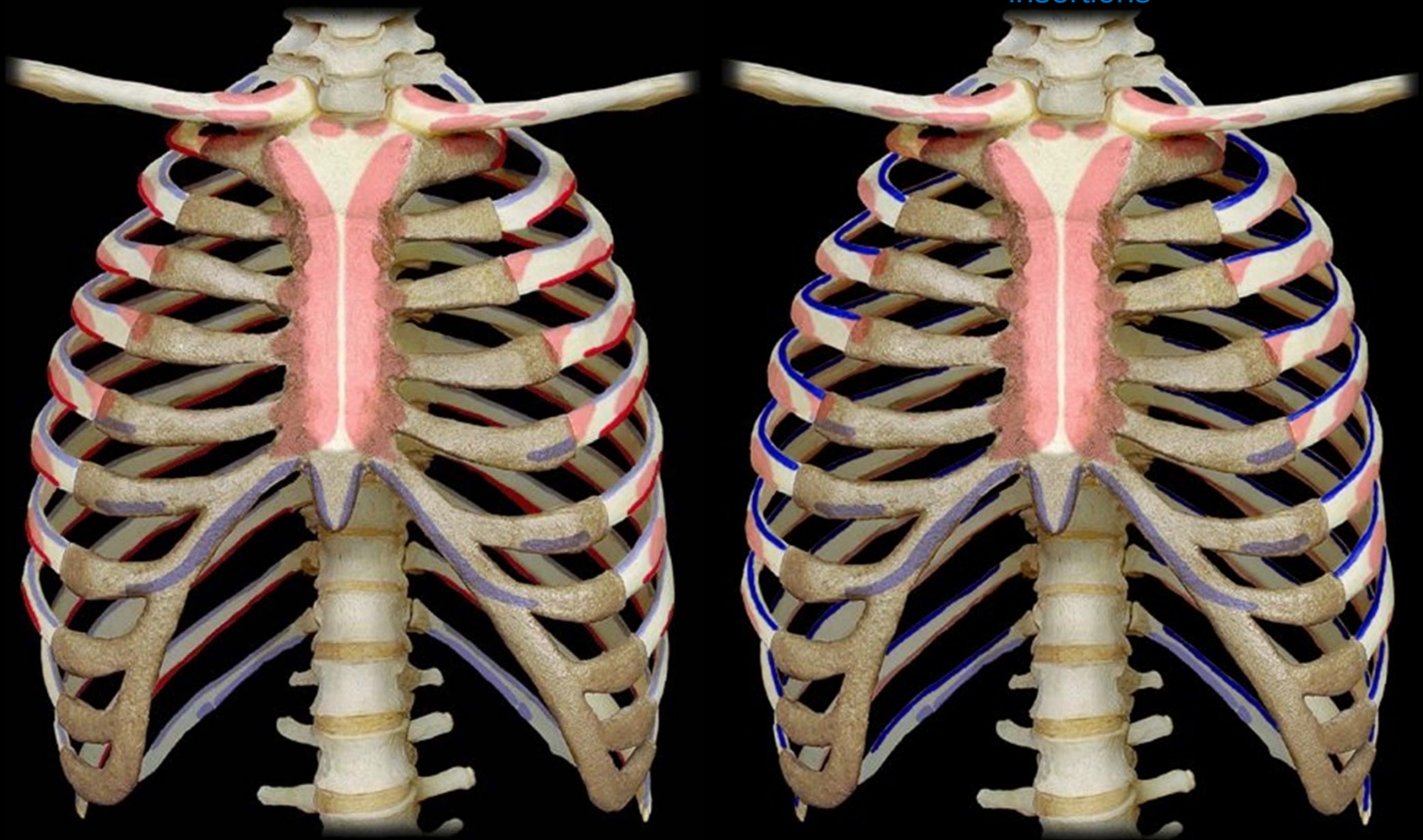

Internal Intercostals



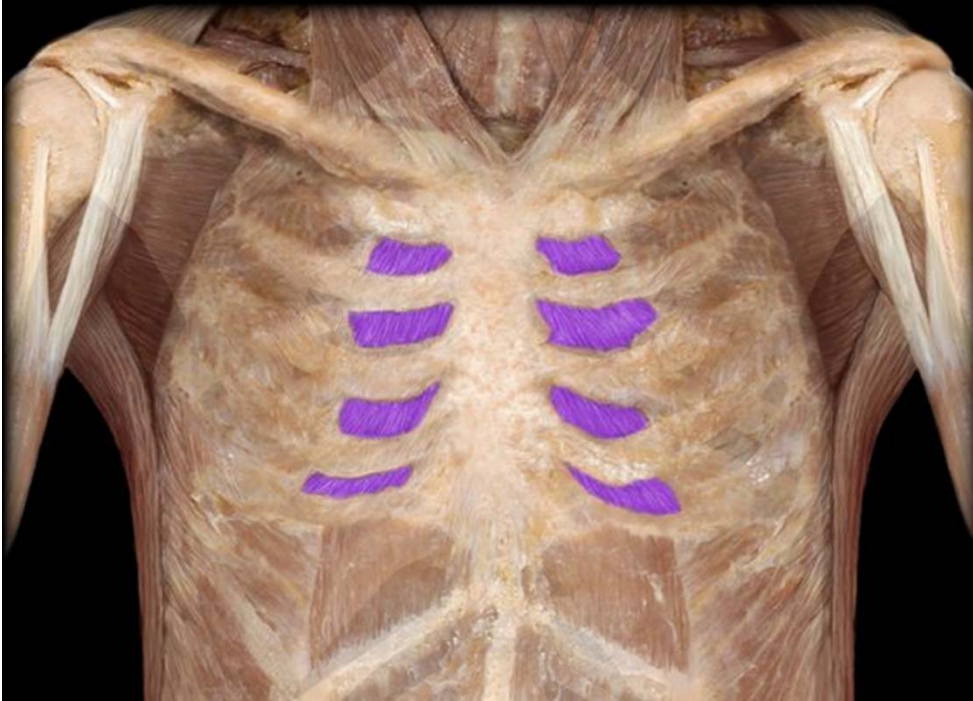

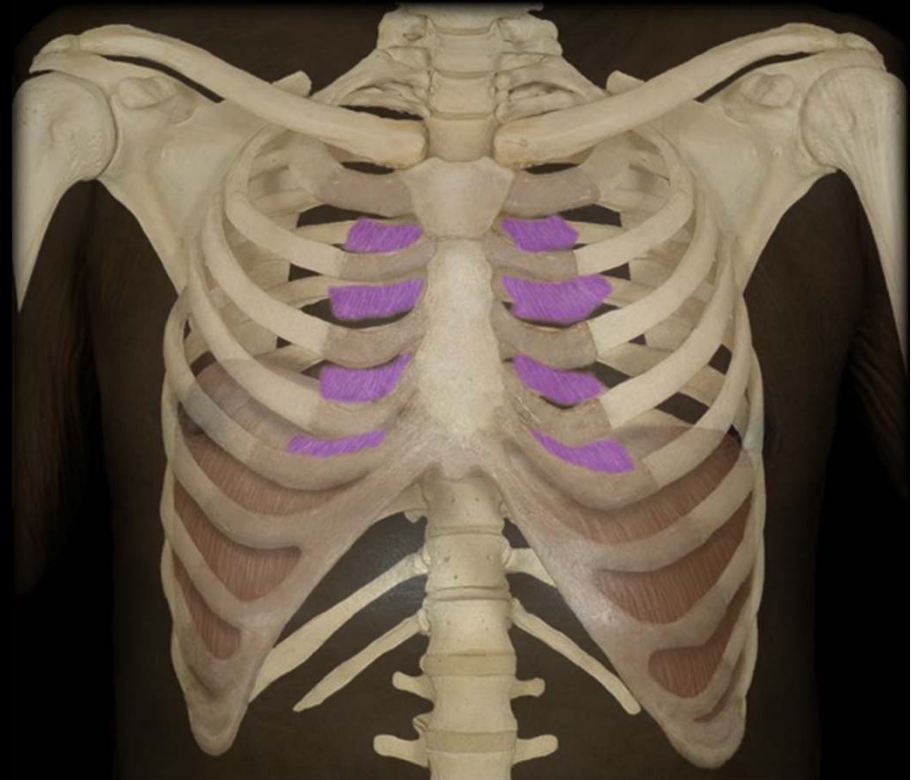

Lateral Abdominal Muscles

External abdominal
oblique



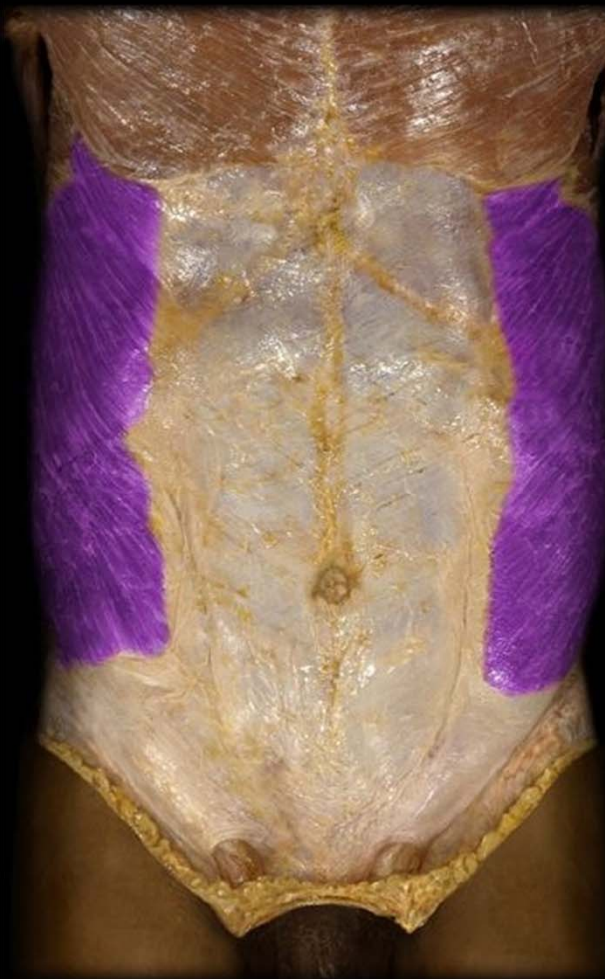

Internal abdominal
oblique



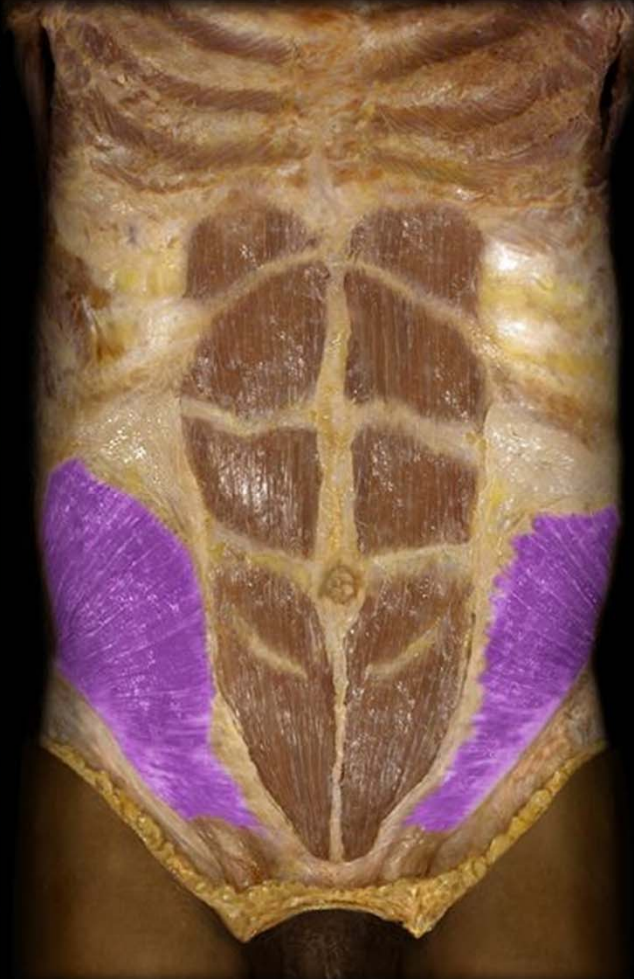

Transverse abdominis



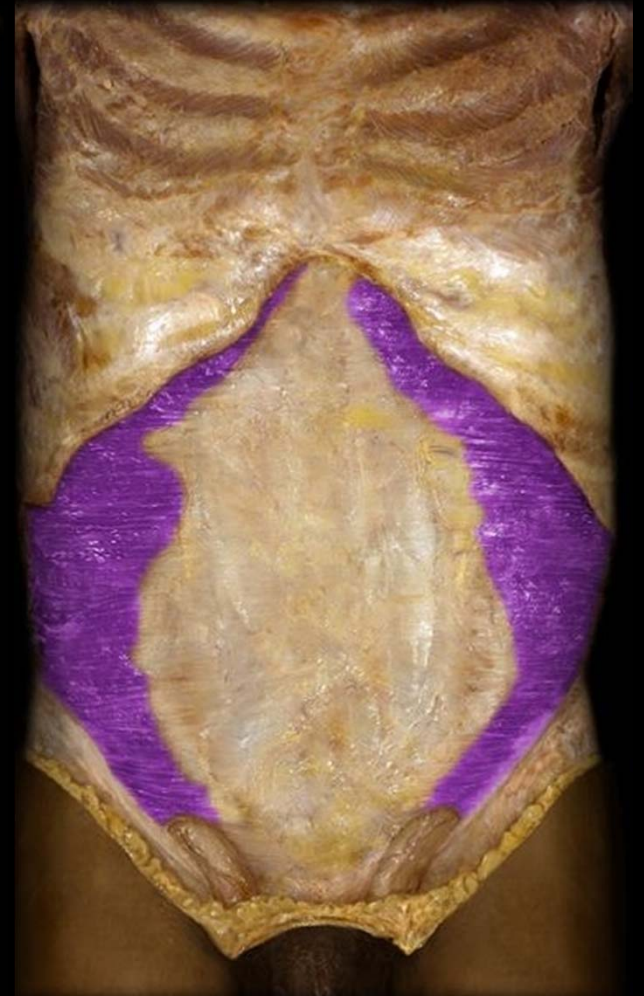

External Abdominal Oblique



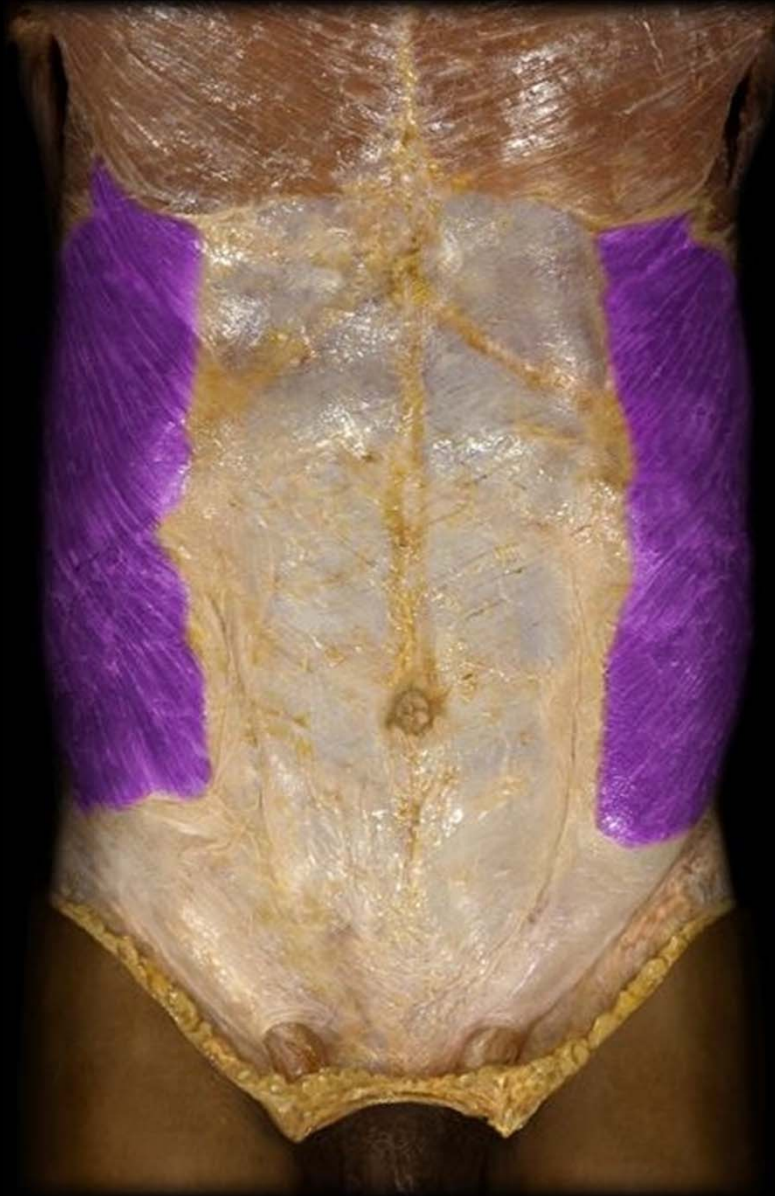

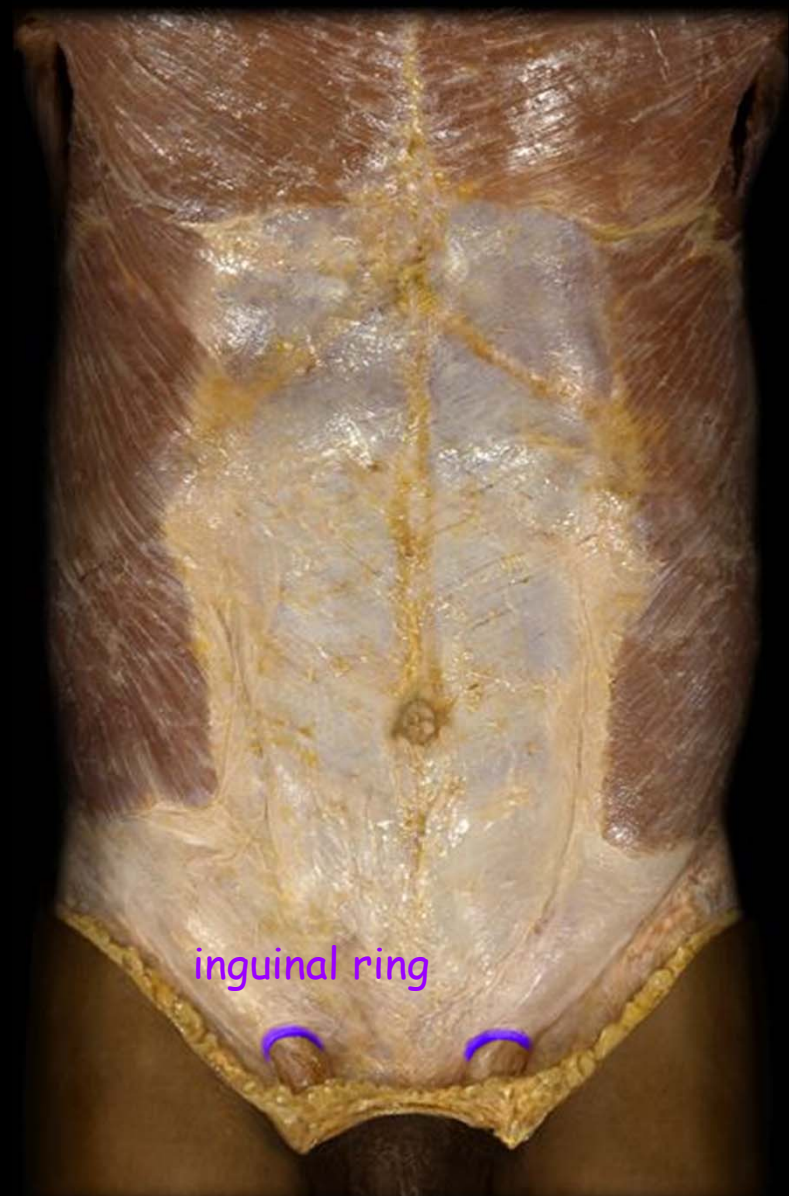

Internal Abdominal Oblique & Transversus Abdominis



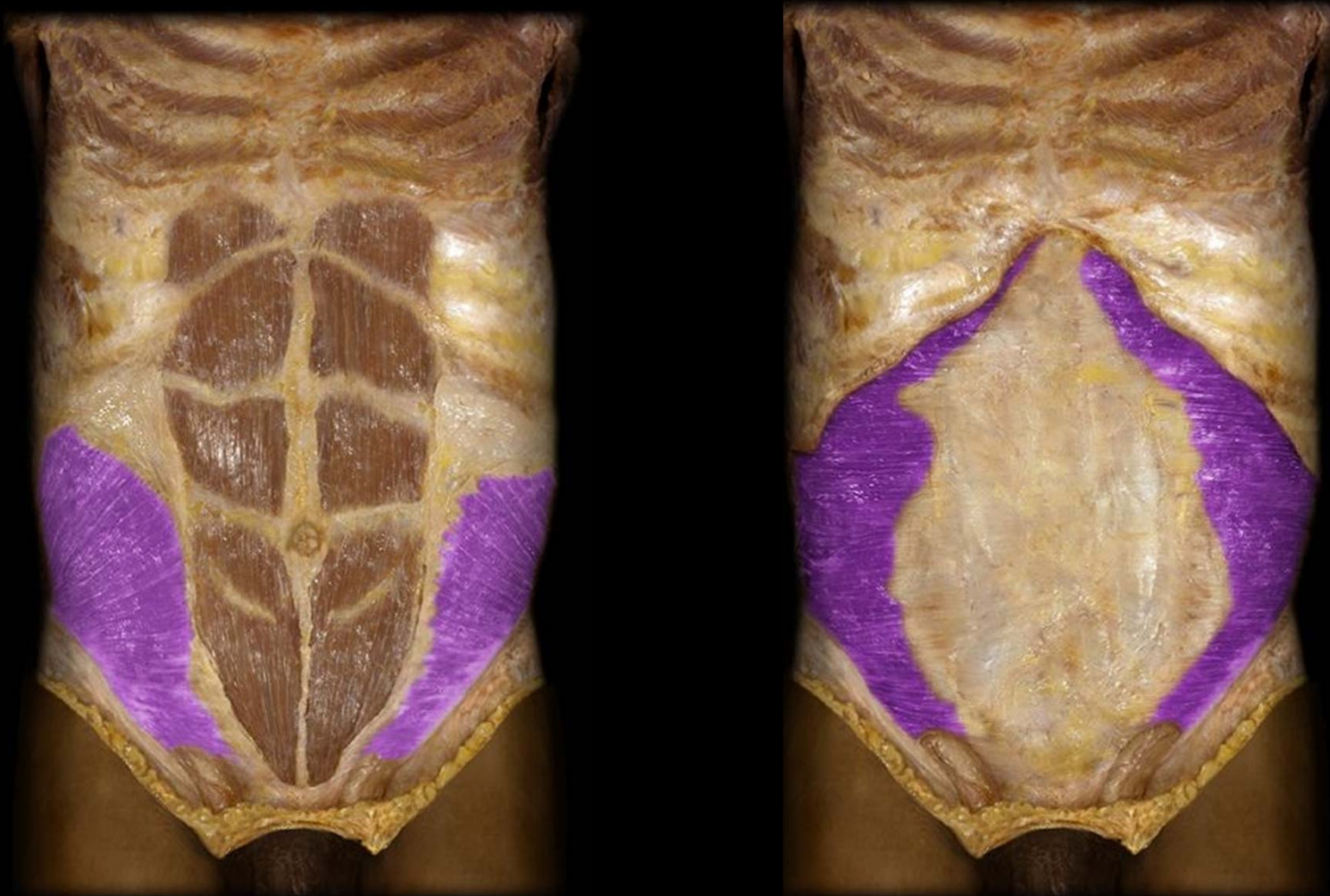

Rectus Abdominis



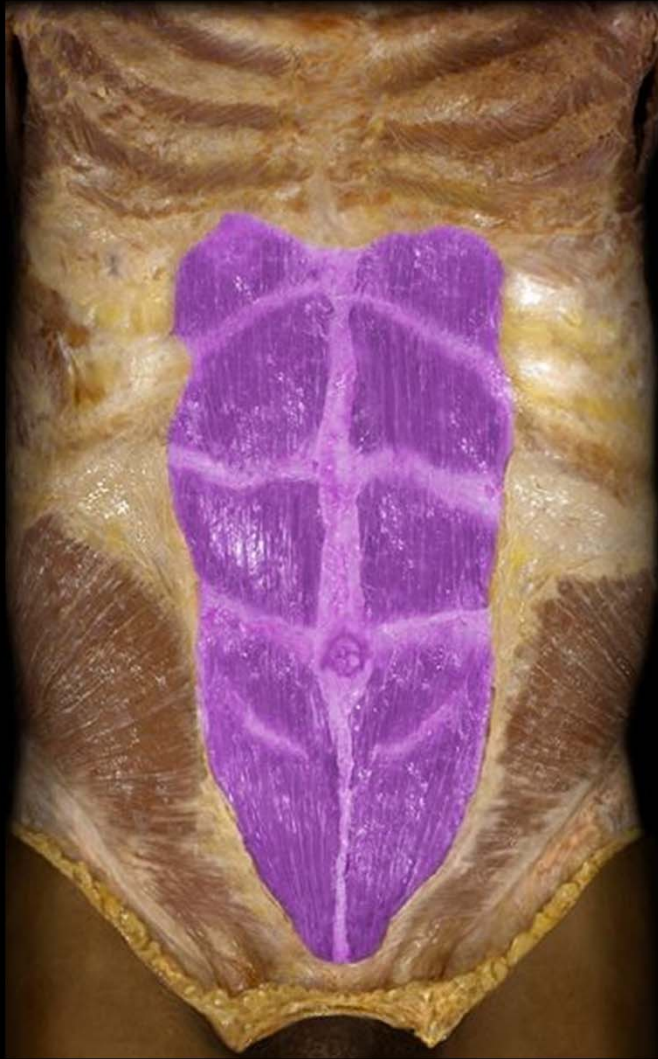

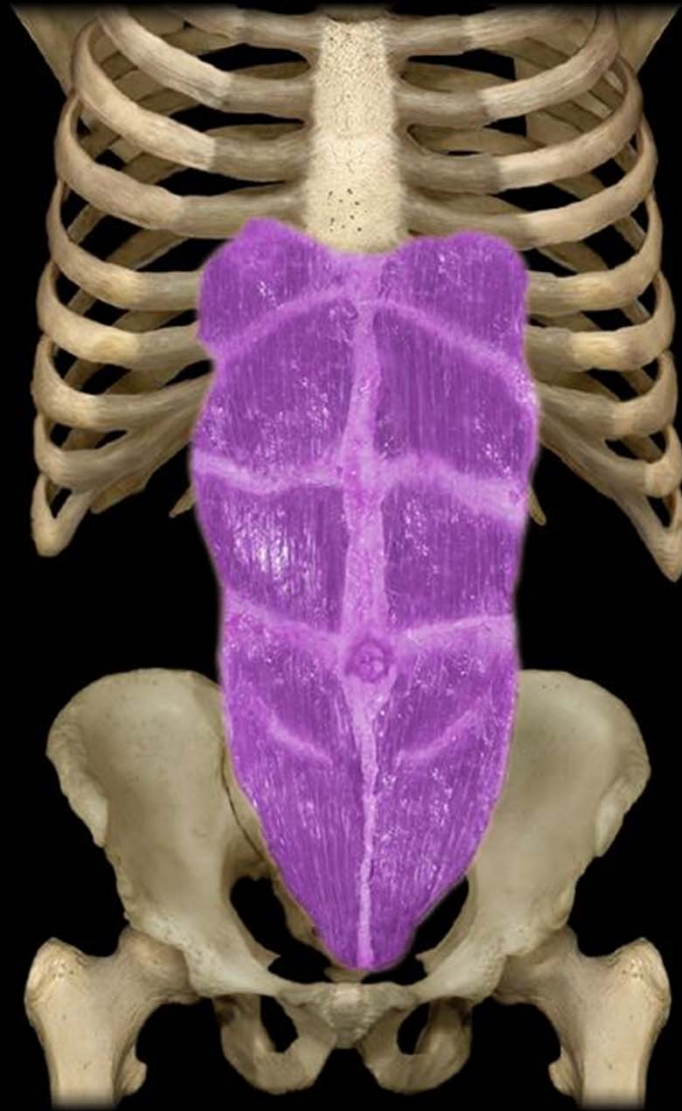

Rectus Abdominis

Tendinous intersections



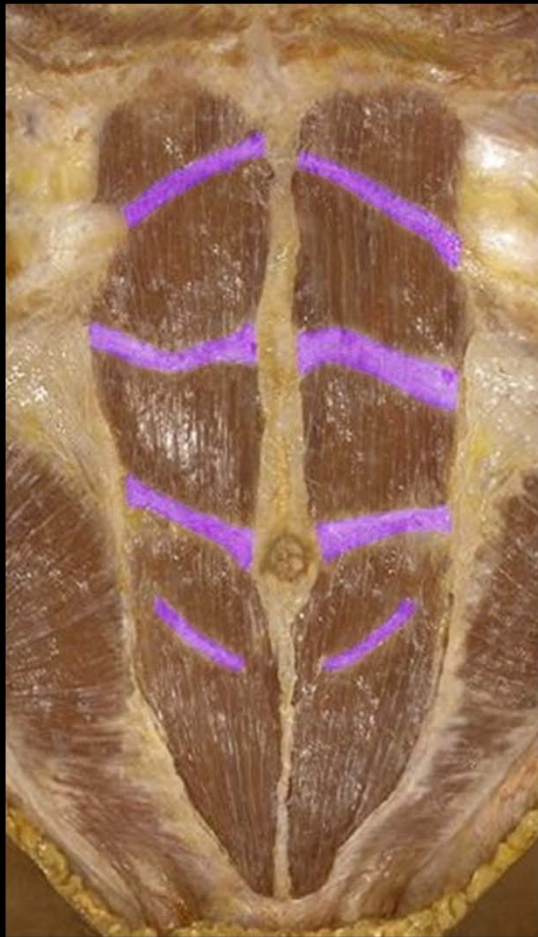

Linea alba



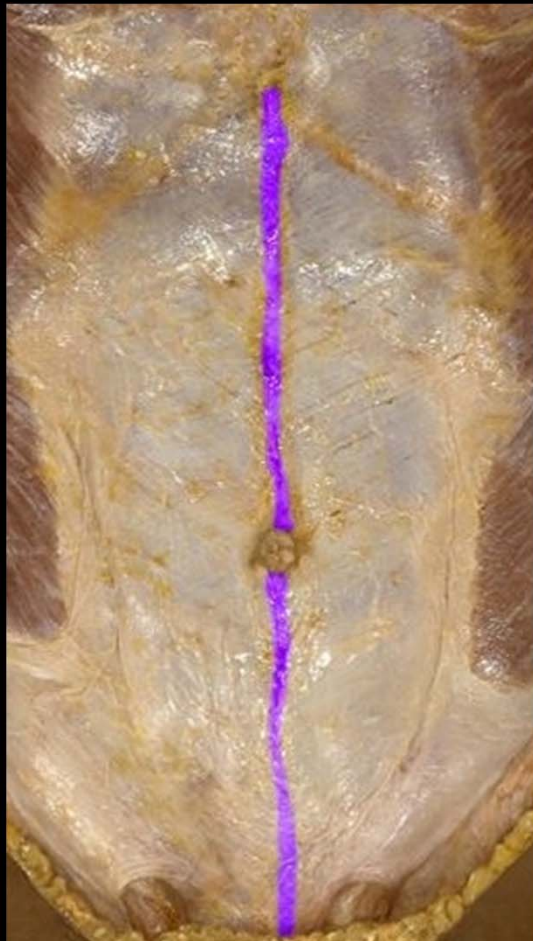

insertions



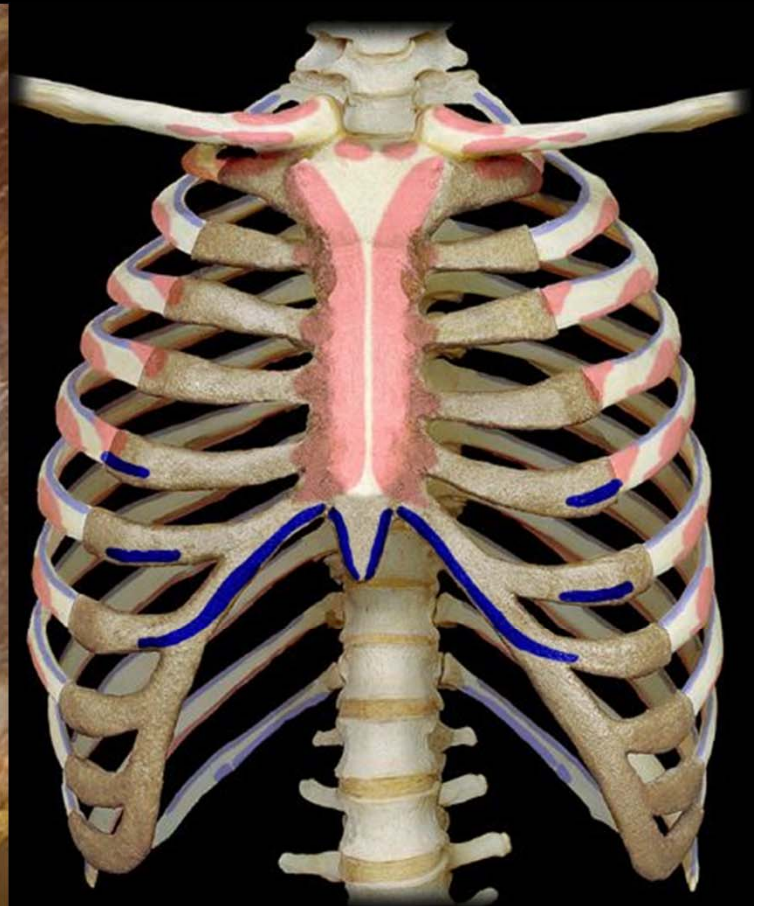

Superficial Back Muscles – Trapezius



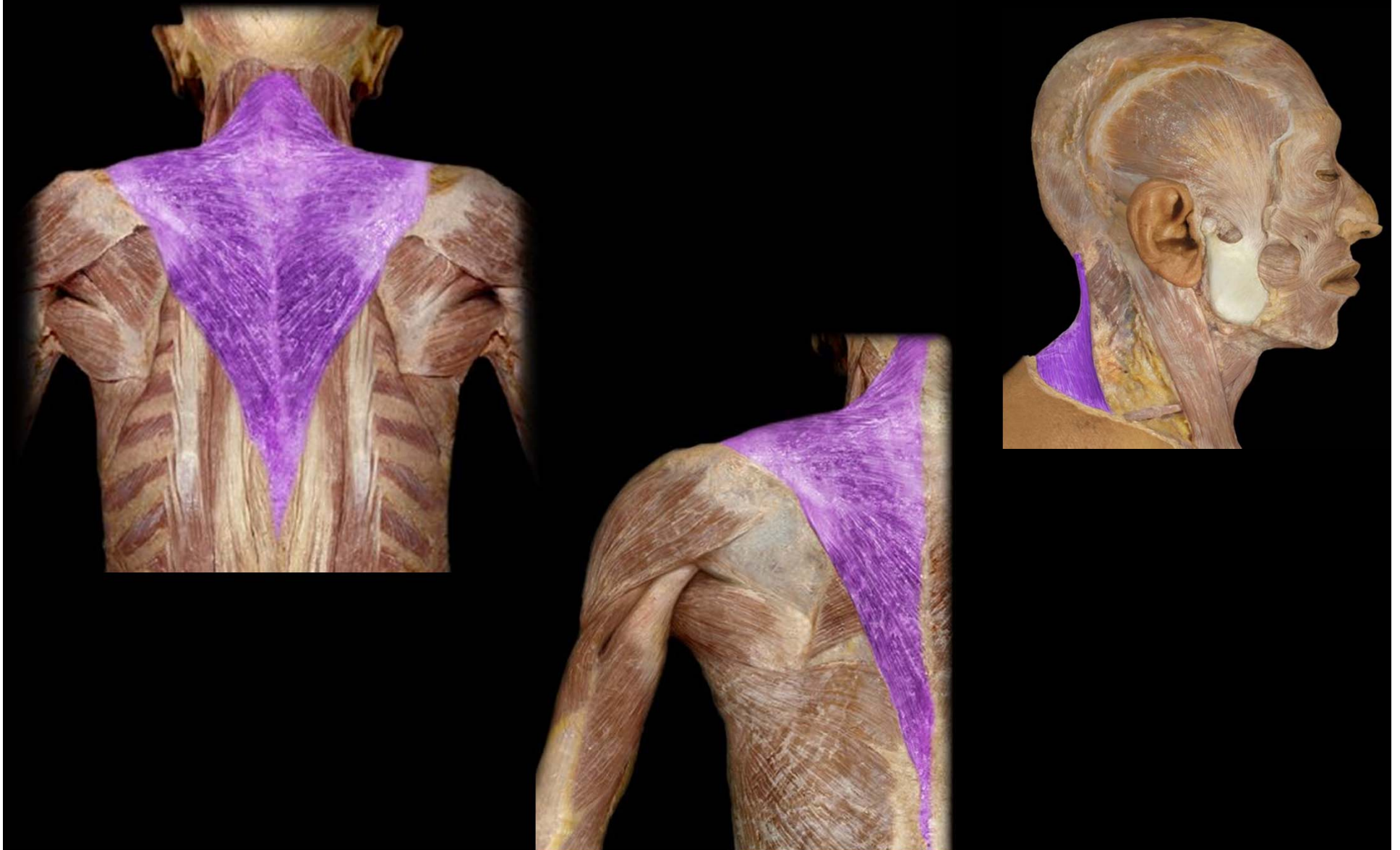

Superficial Back Muscles – Trapezius



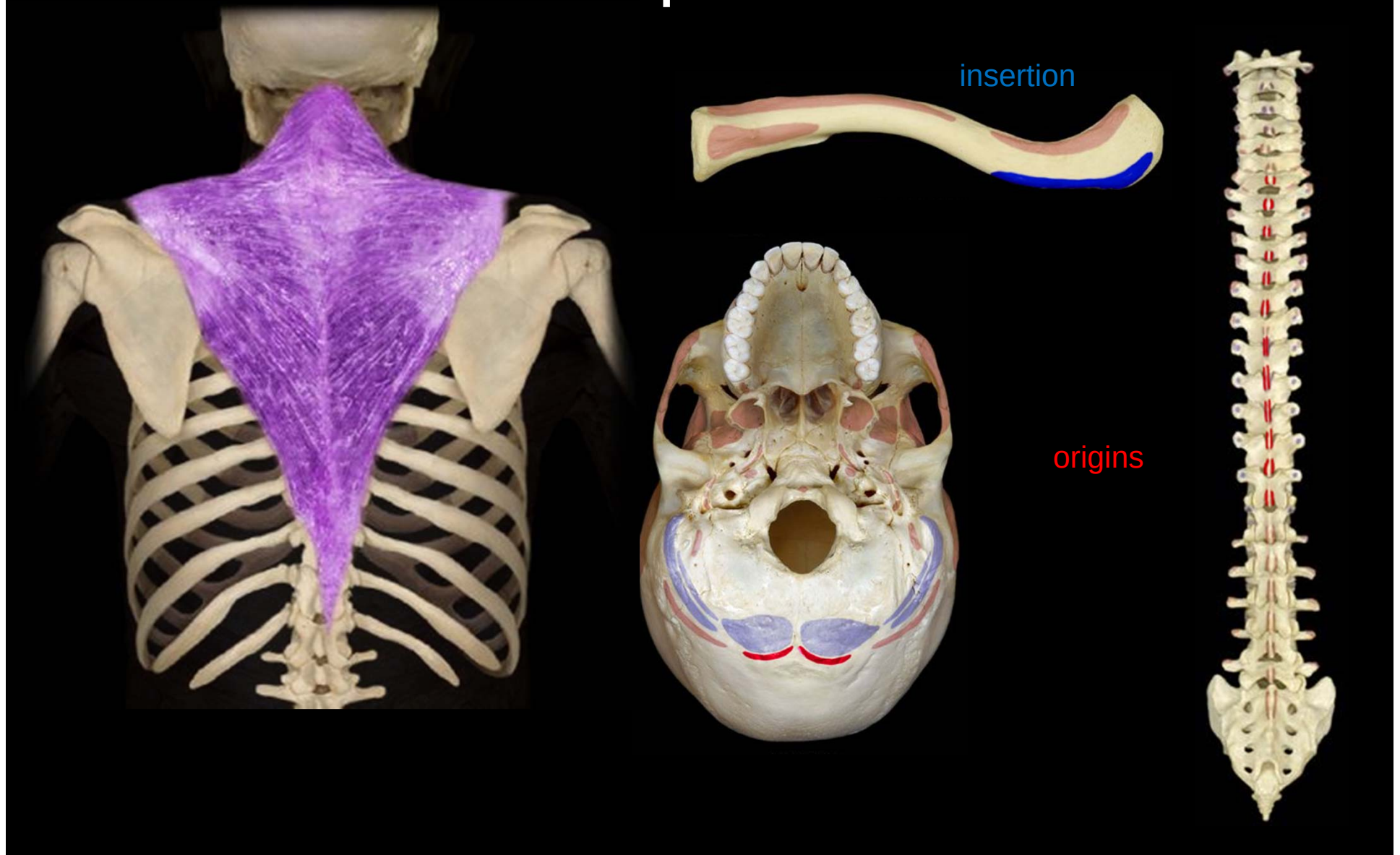

Superficial Back Muscles – Latissimus Dorsi



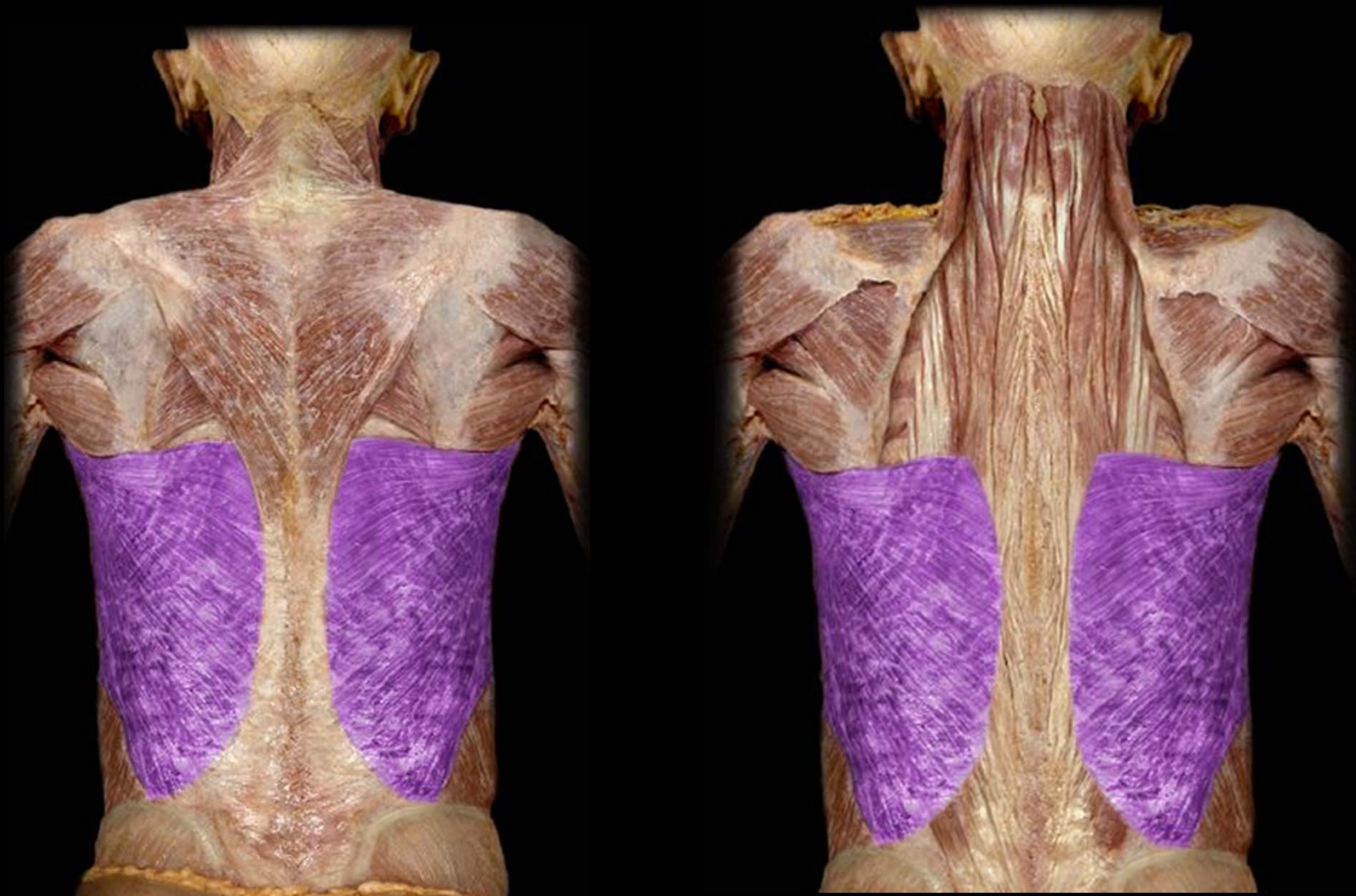

Superficial Back Muscles – Latissimus Dorsi



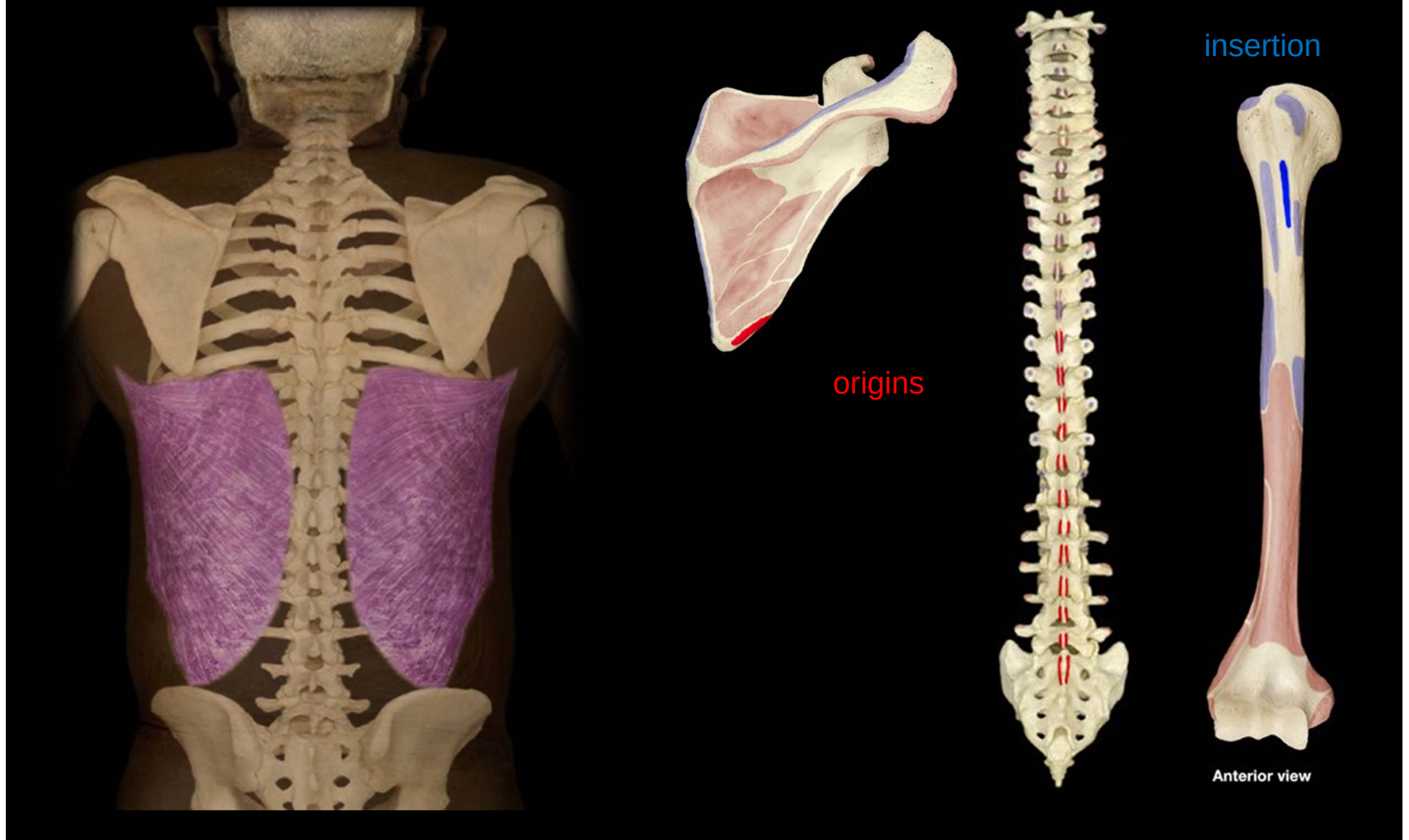

Muscles Acting on Scapula – Serratus Anterior



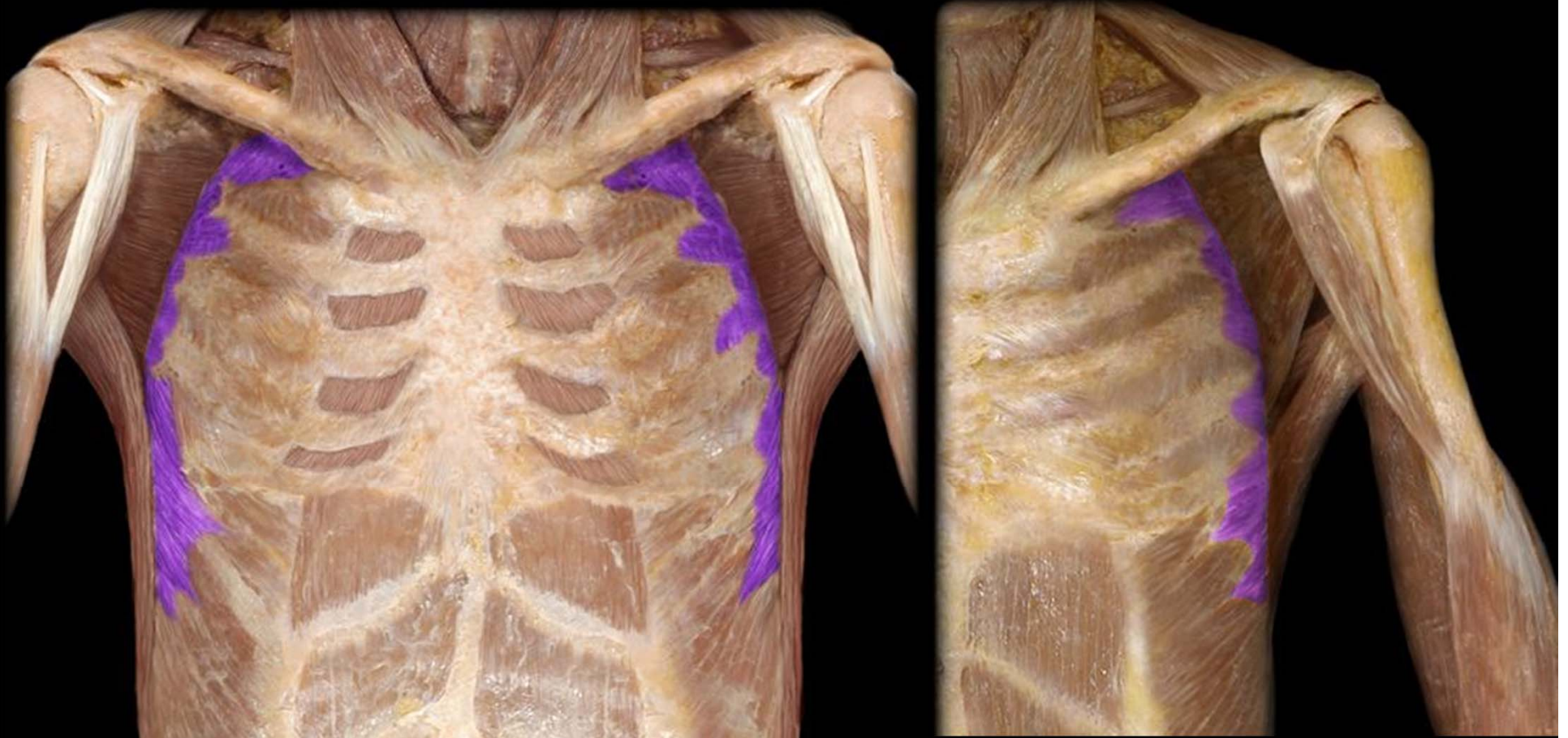

Muscles Acting on Scapula – Serratus Anterior



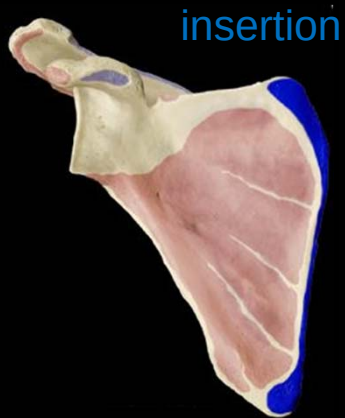

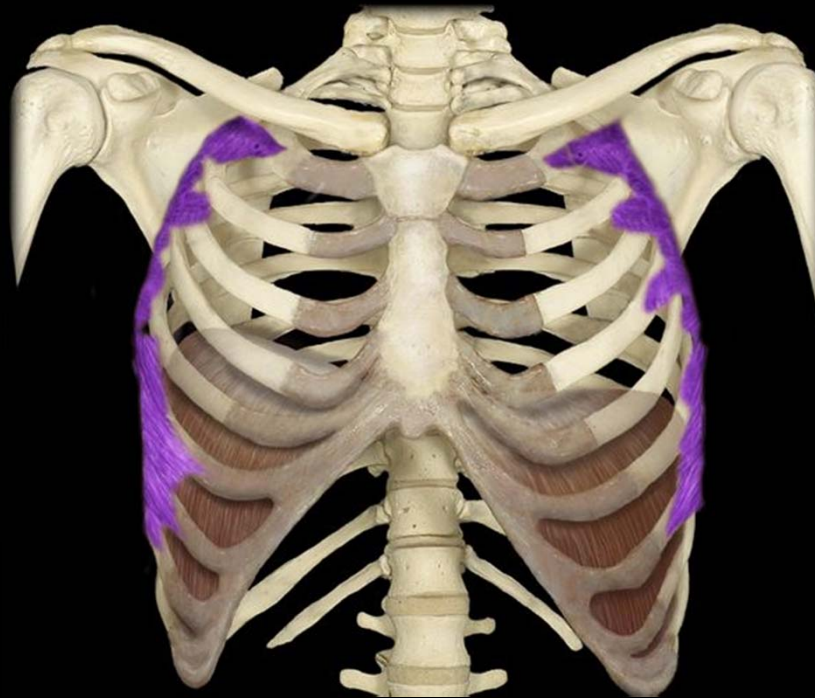

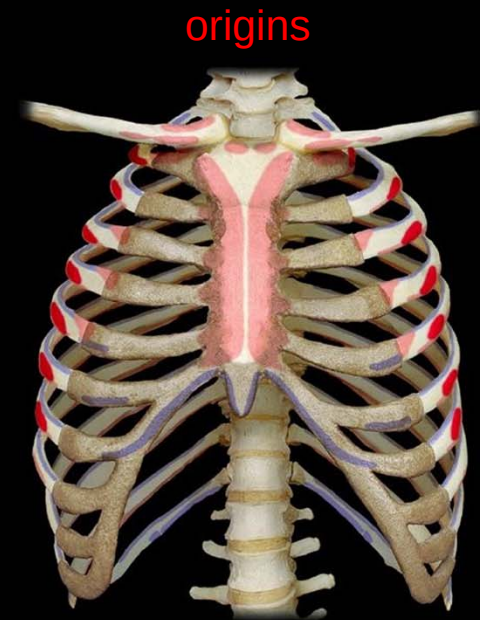

Muscles Acting on Humerus – Pectoralis Major



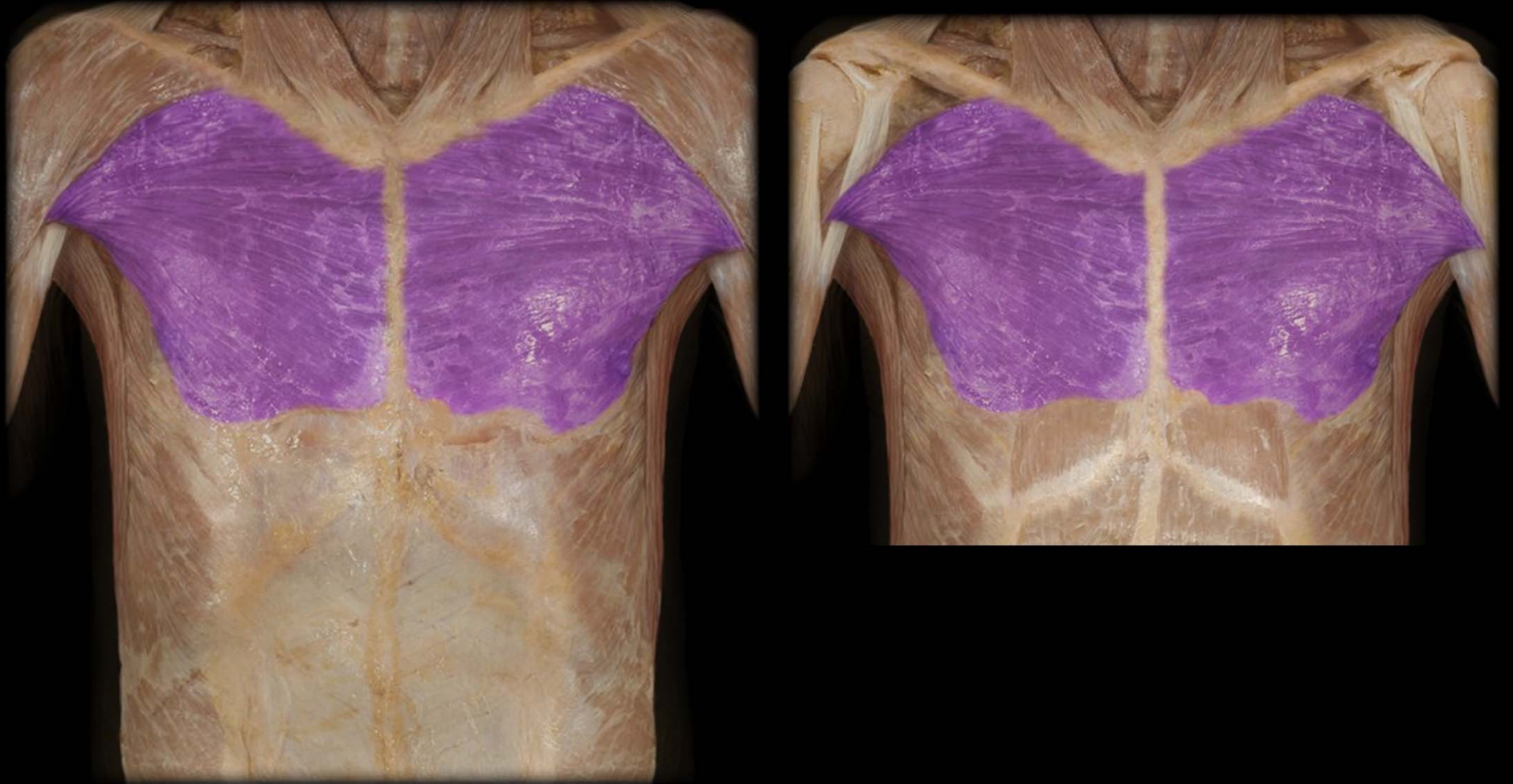

Muscles Acting on Humerus – Pectoralis Major

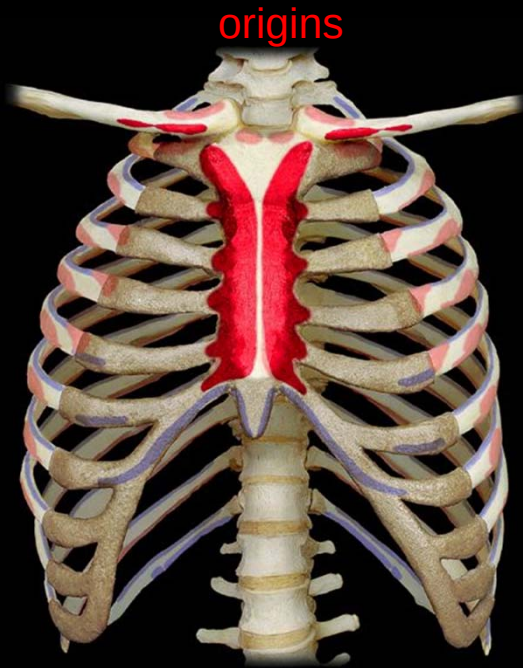

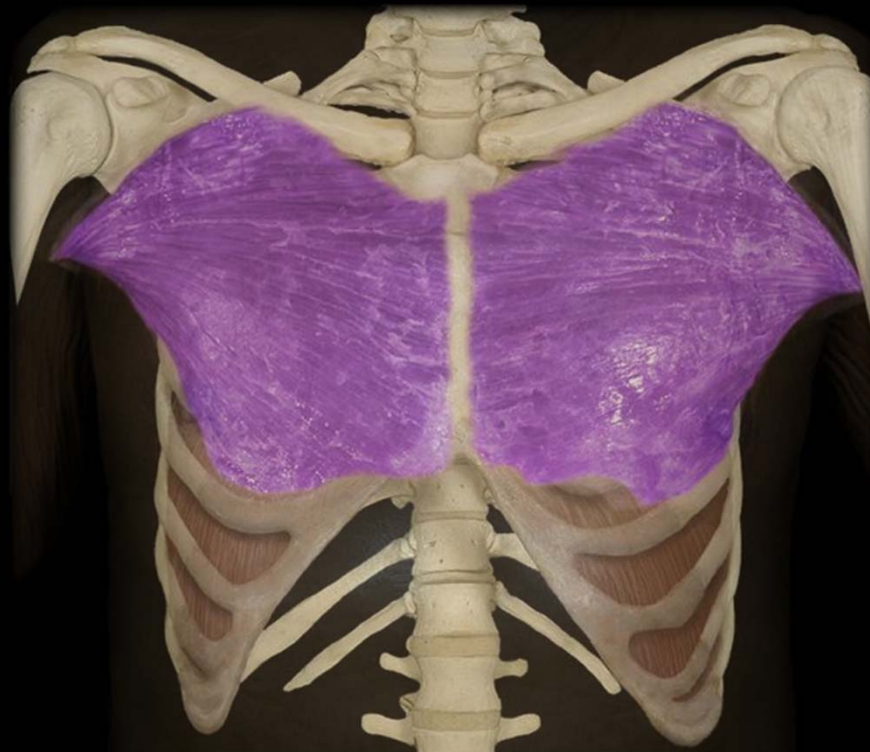

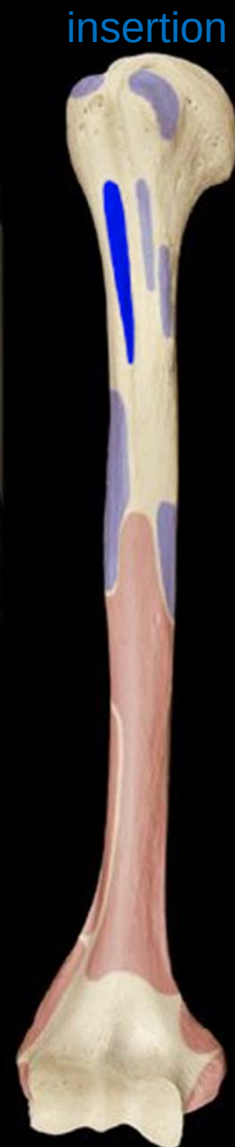

Muscles Acting on Humerus – Latissimus Dorsi



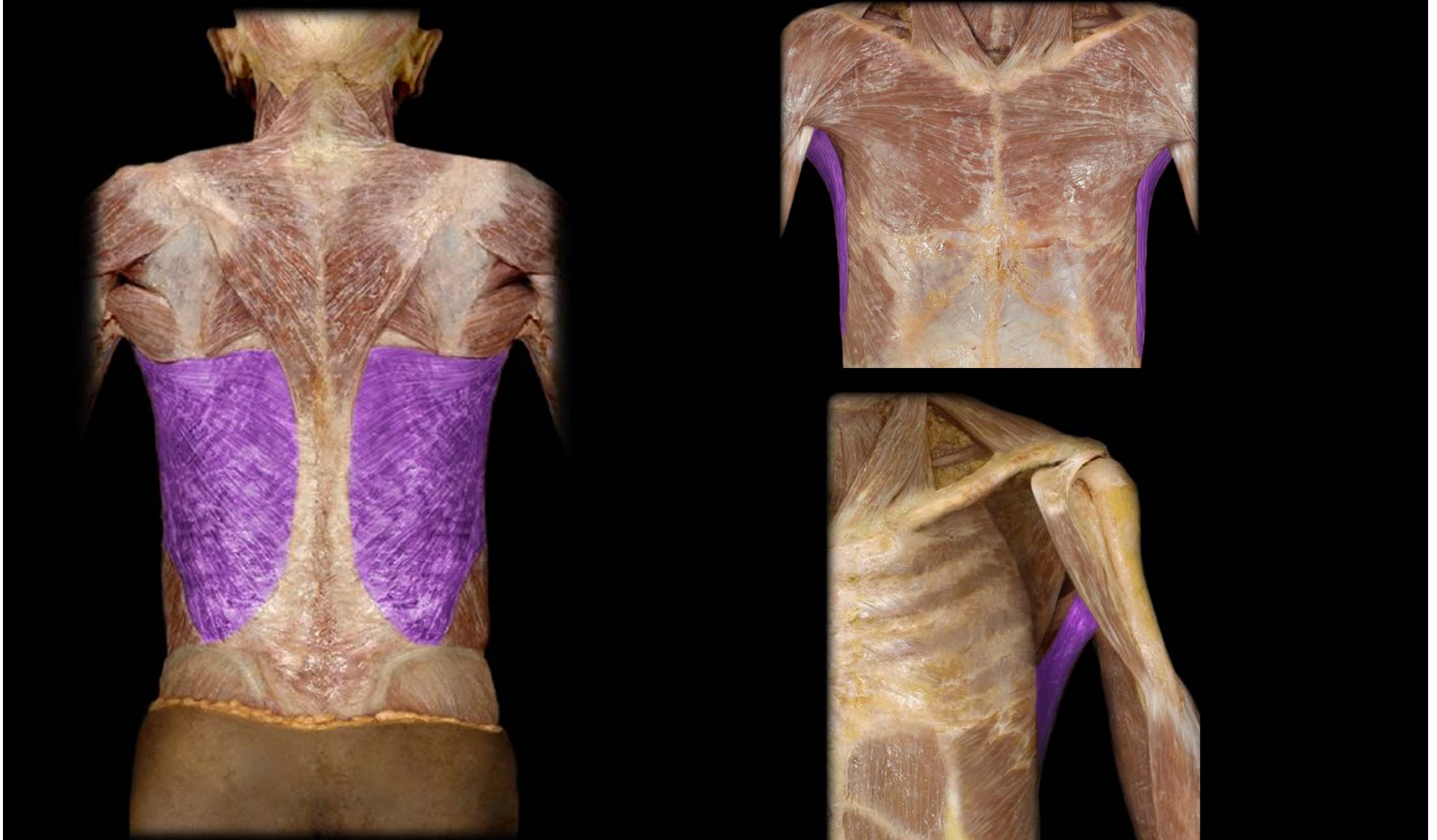

Muscles Acting on Humerus – Latissimus Dorsi

insertion



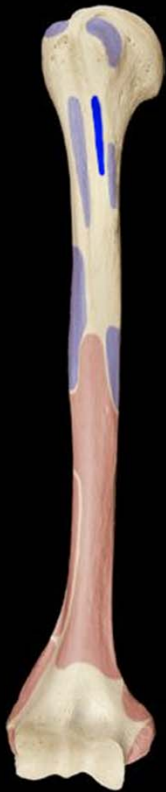

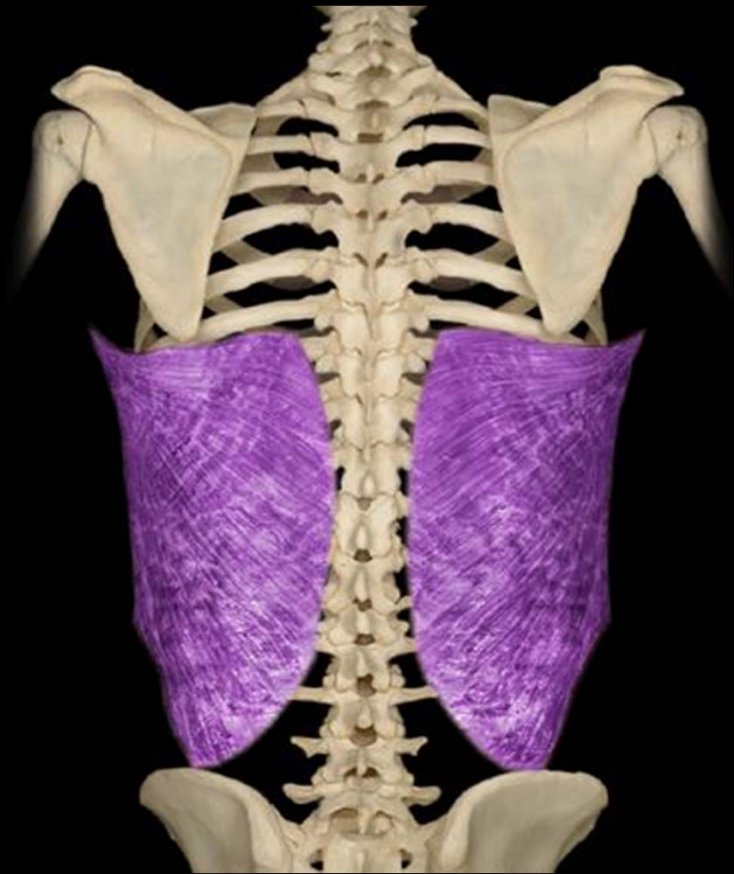

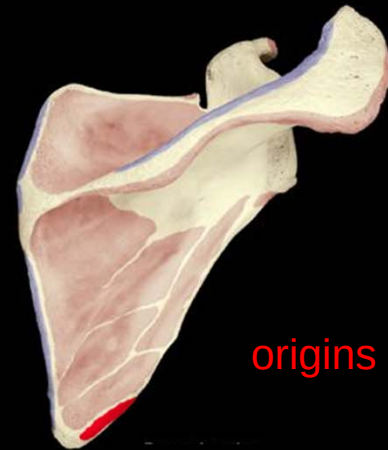

origins



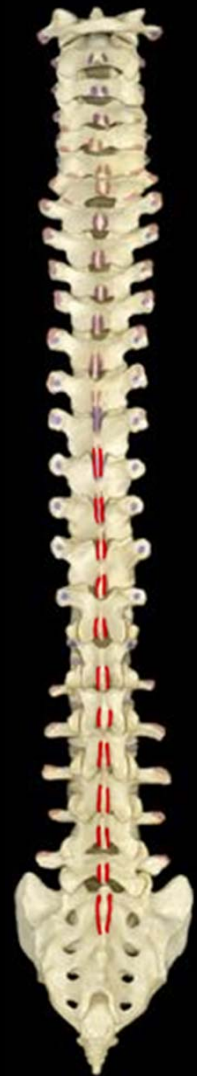

Muscles Acting on Humerus – Deltoid

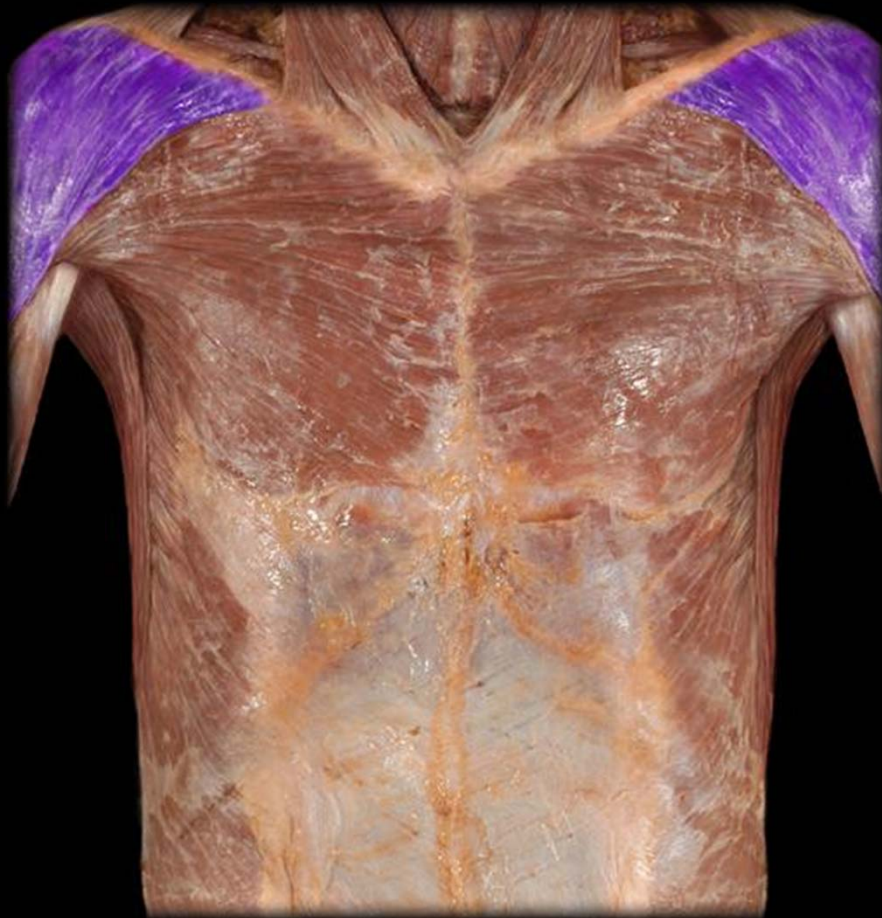

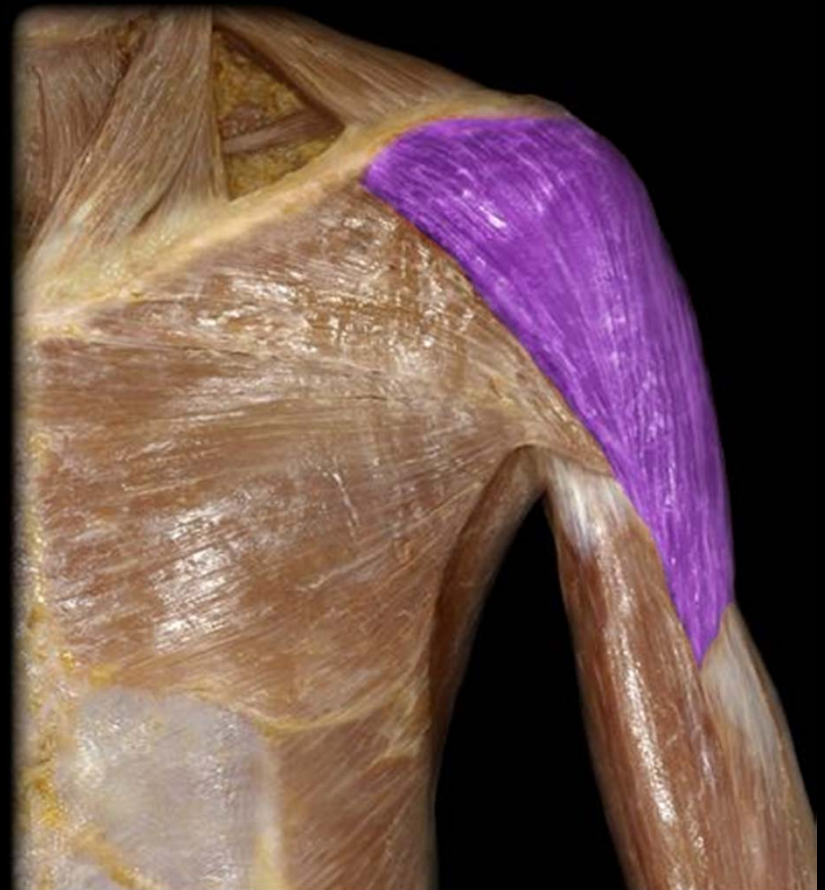

Muscles Acting on Humerus – Deltoid

insertion



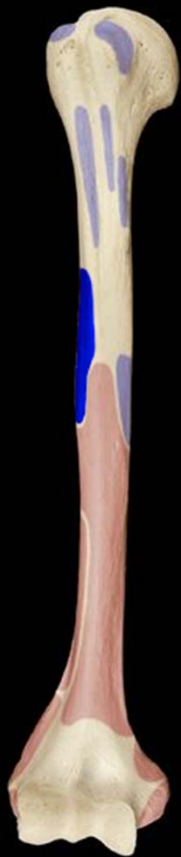

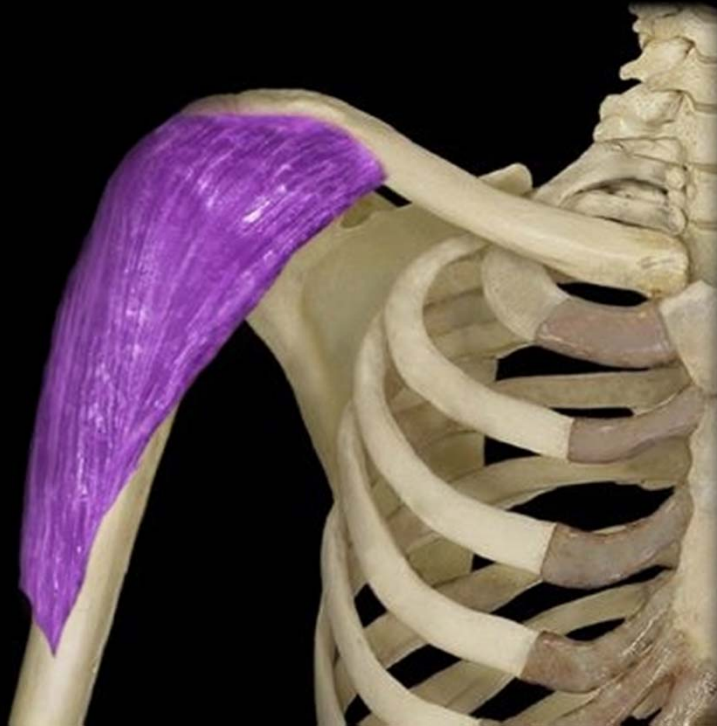

origins



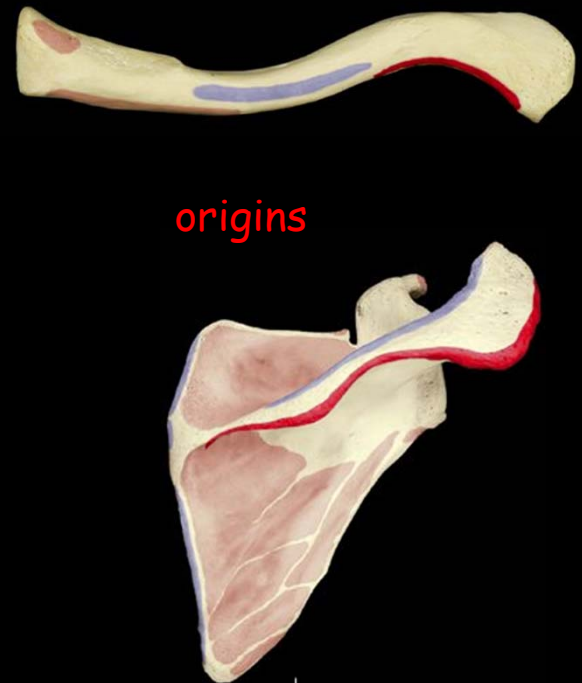

Muscles Acting on Humerus – Teres Major

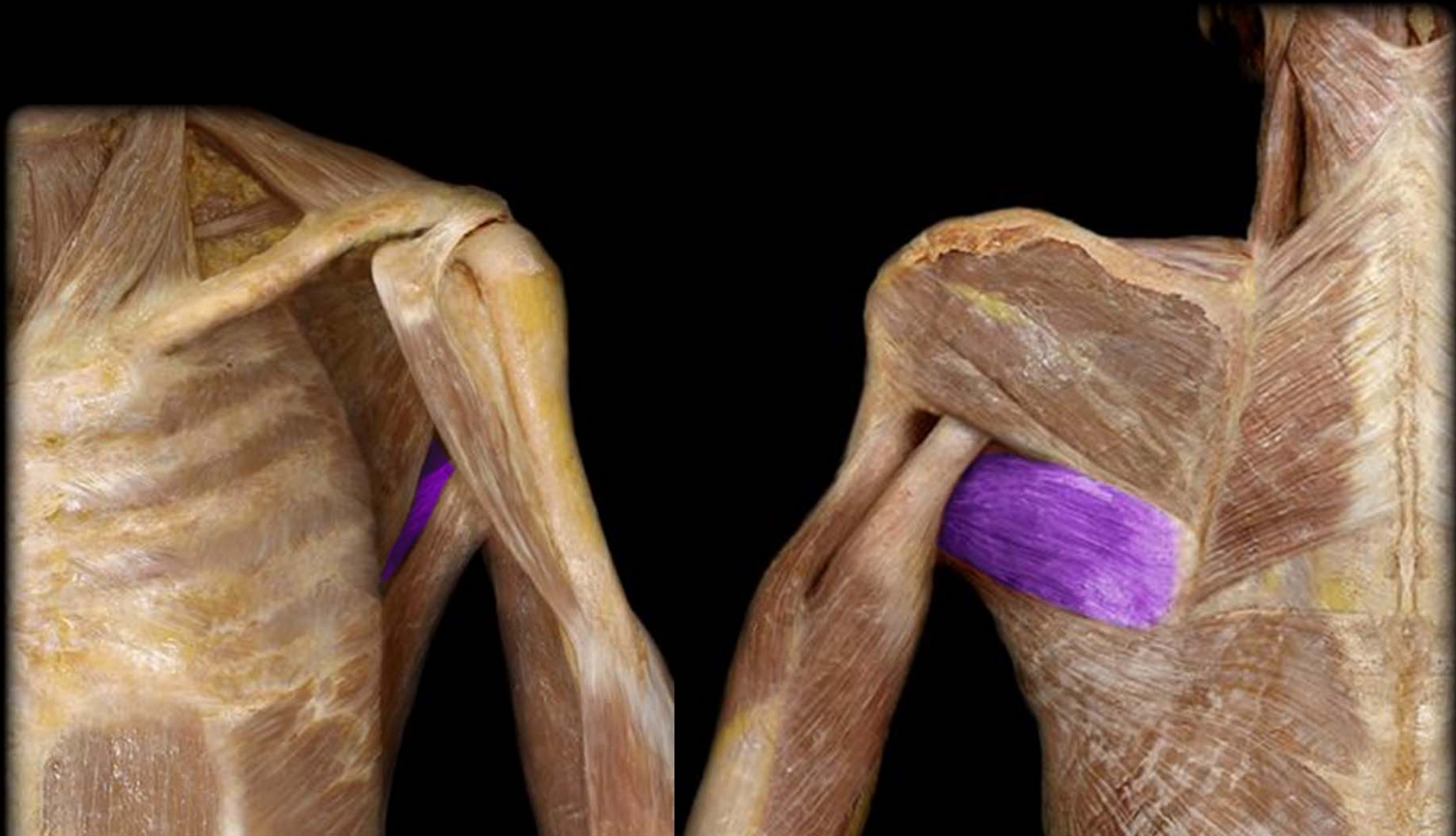

Muscles Acting on Humerus – Teres Major

insertion



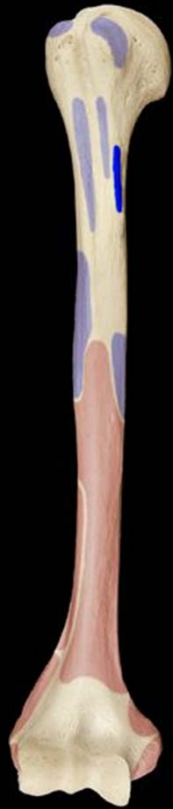

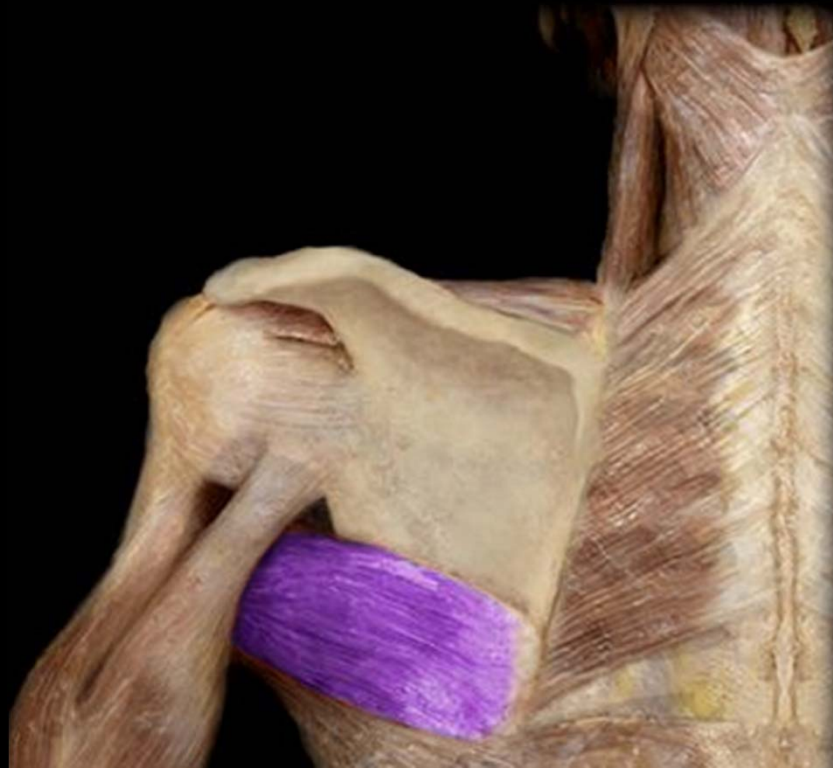

origin



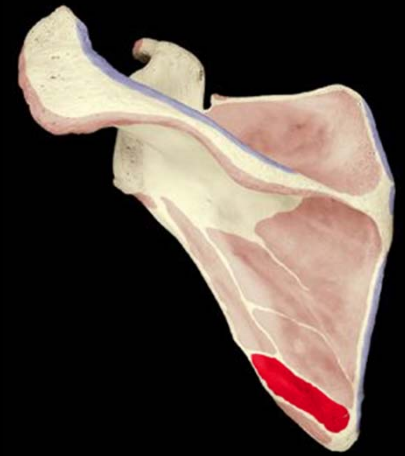

Muscles Acting on Humerus – Coracobrachialis



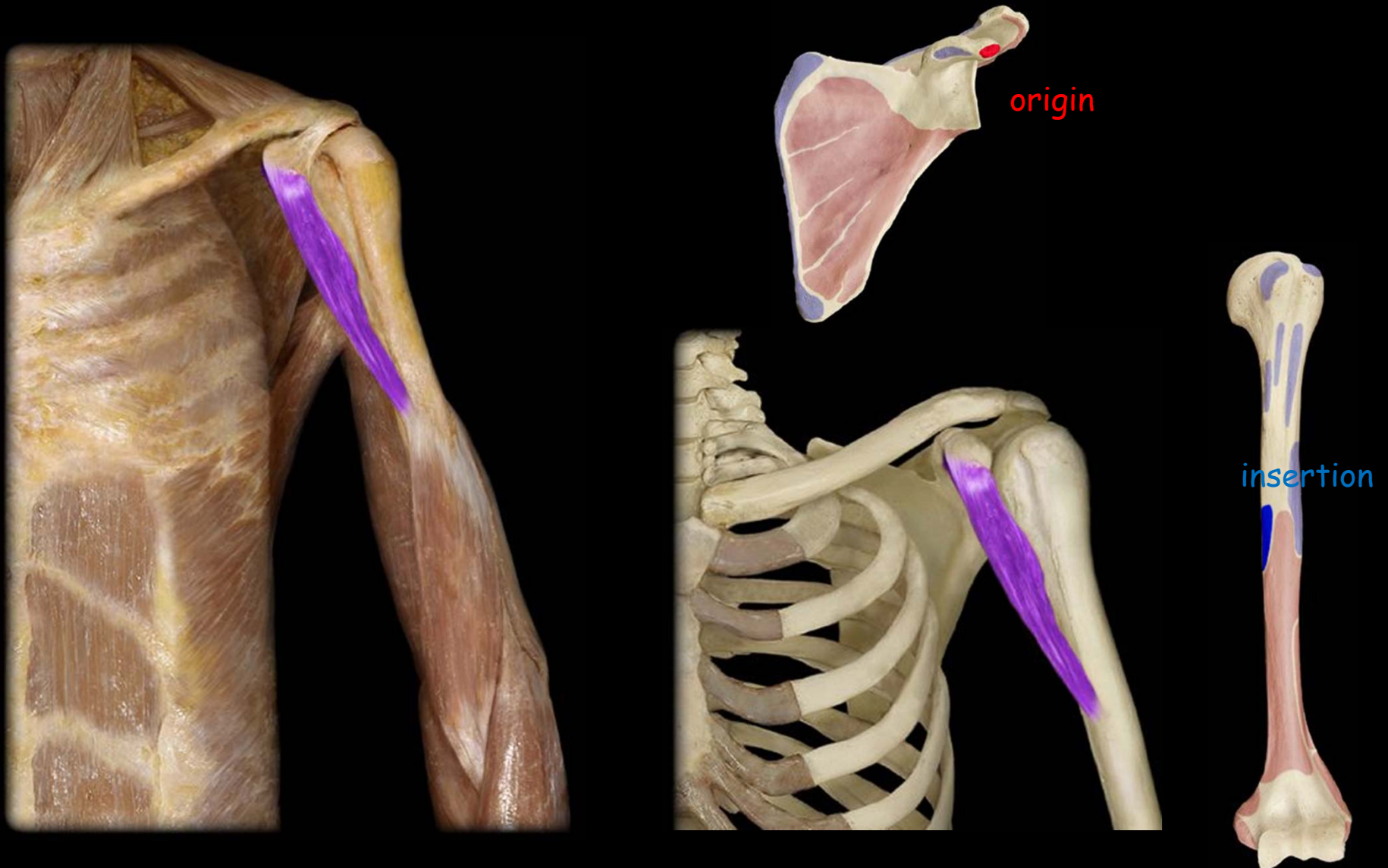

Muscles Acting on Humerus – Rotator Cuff - Supraspinatus



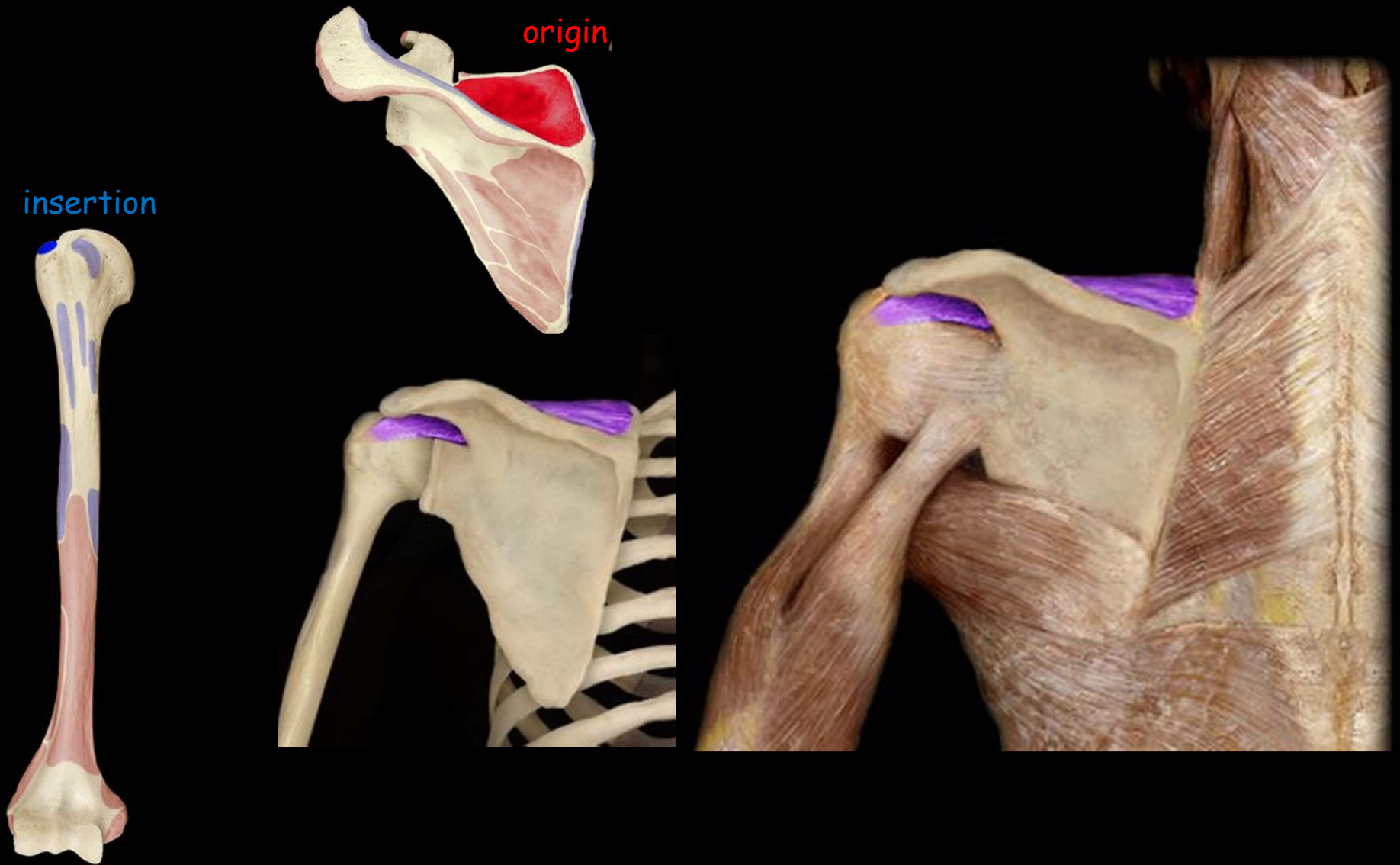

Muscles Acting on Humerus – Rotator Cuff - Infraspinatus



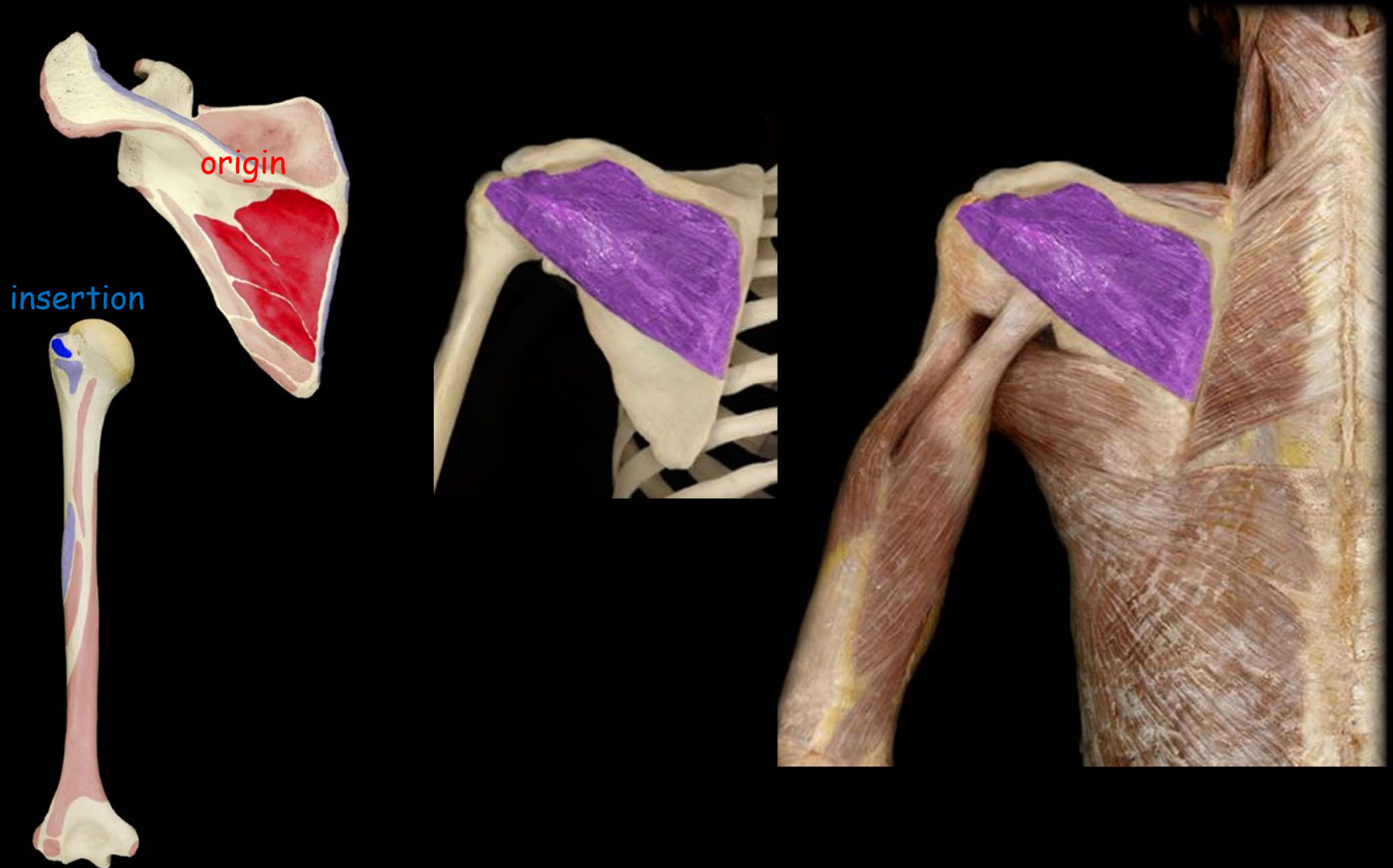

Muscles Acting on Humerus – Rotator Cuff –Teres Minor



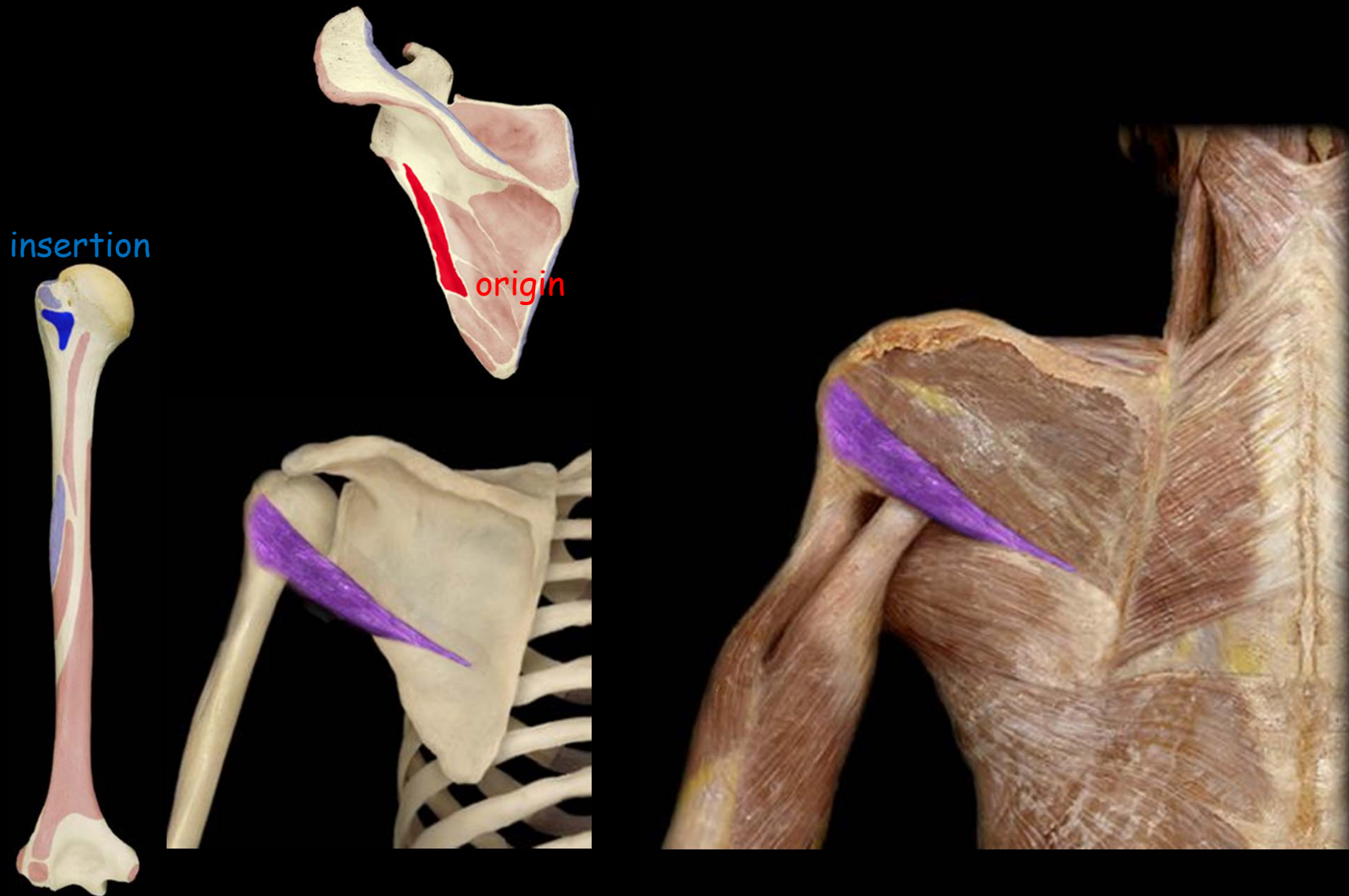

Muscles Acting on Humerus – Rotator Cuff - Subscapularis



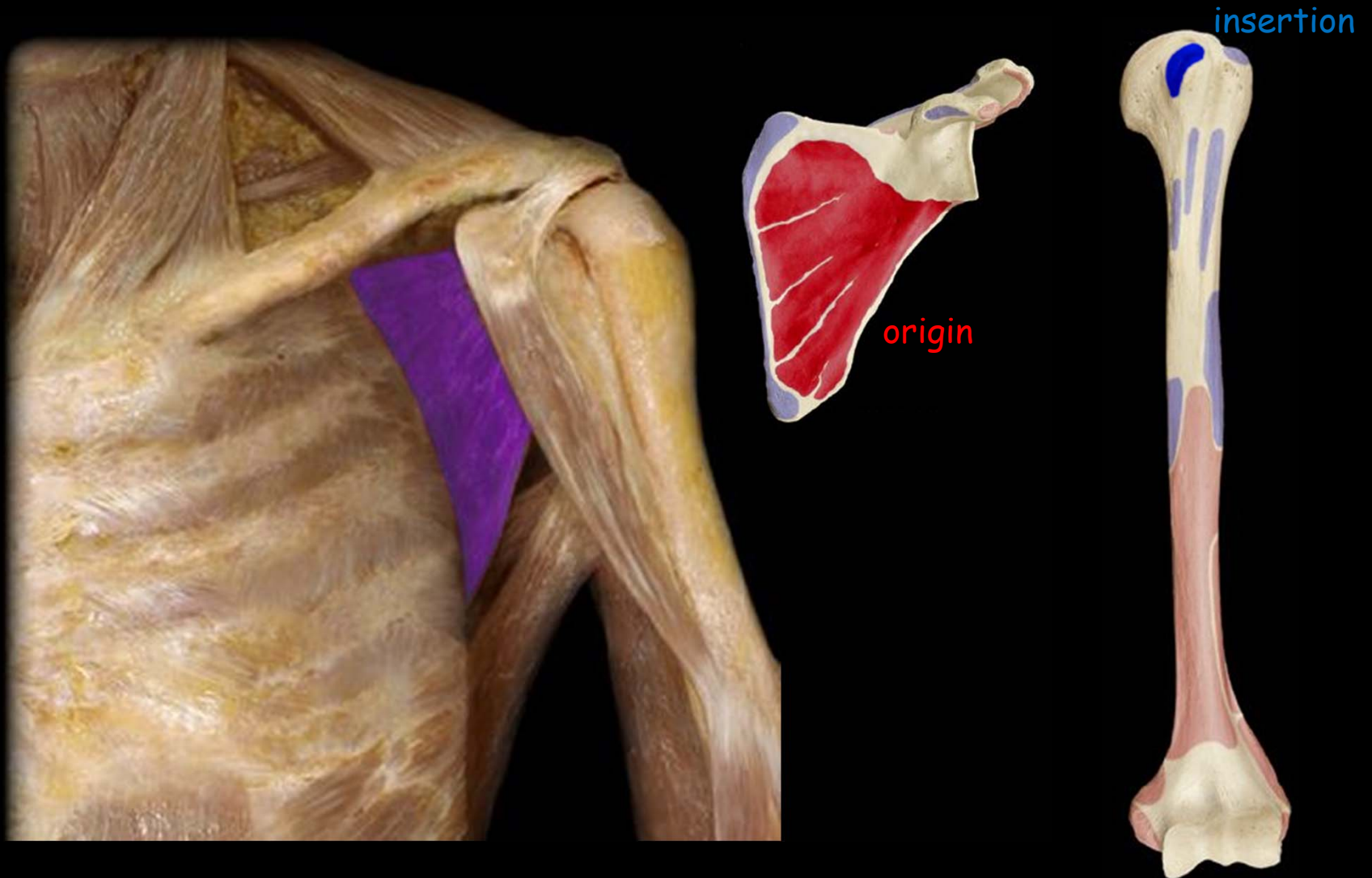

Muscles Acting on Forearm

Bellies in Brachium - Biceps Brachii



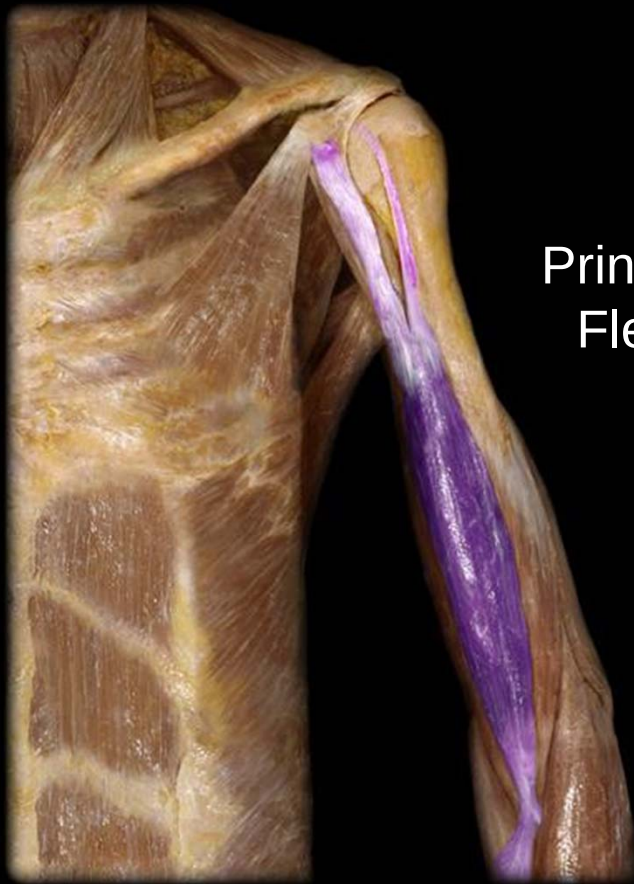

Principal
Flexor



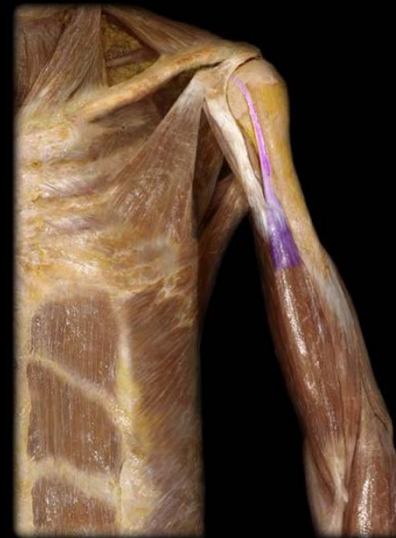

Long Head



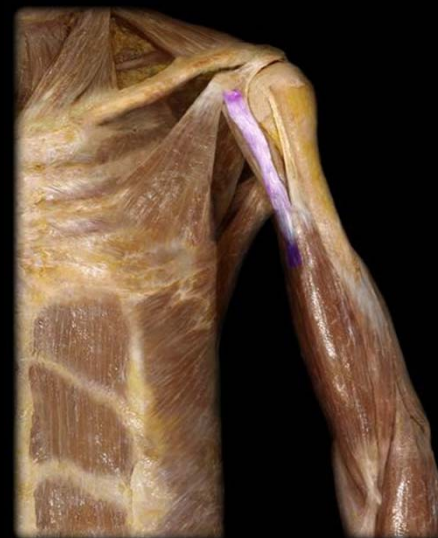

Short Head

Muscles Acting on Forearm

Bellies in Brachium - Biceps Brachii



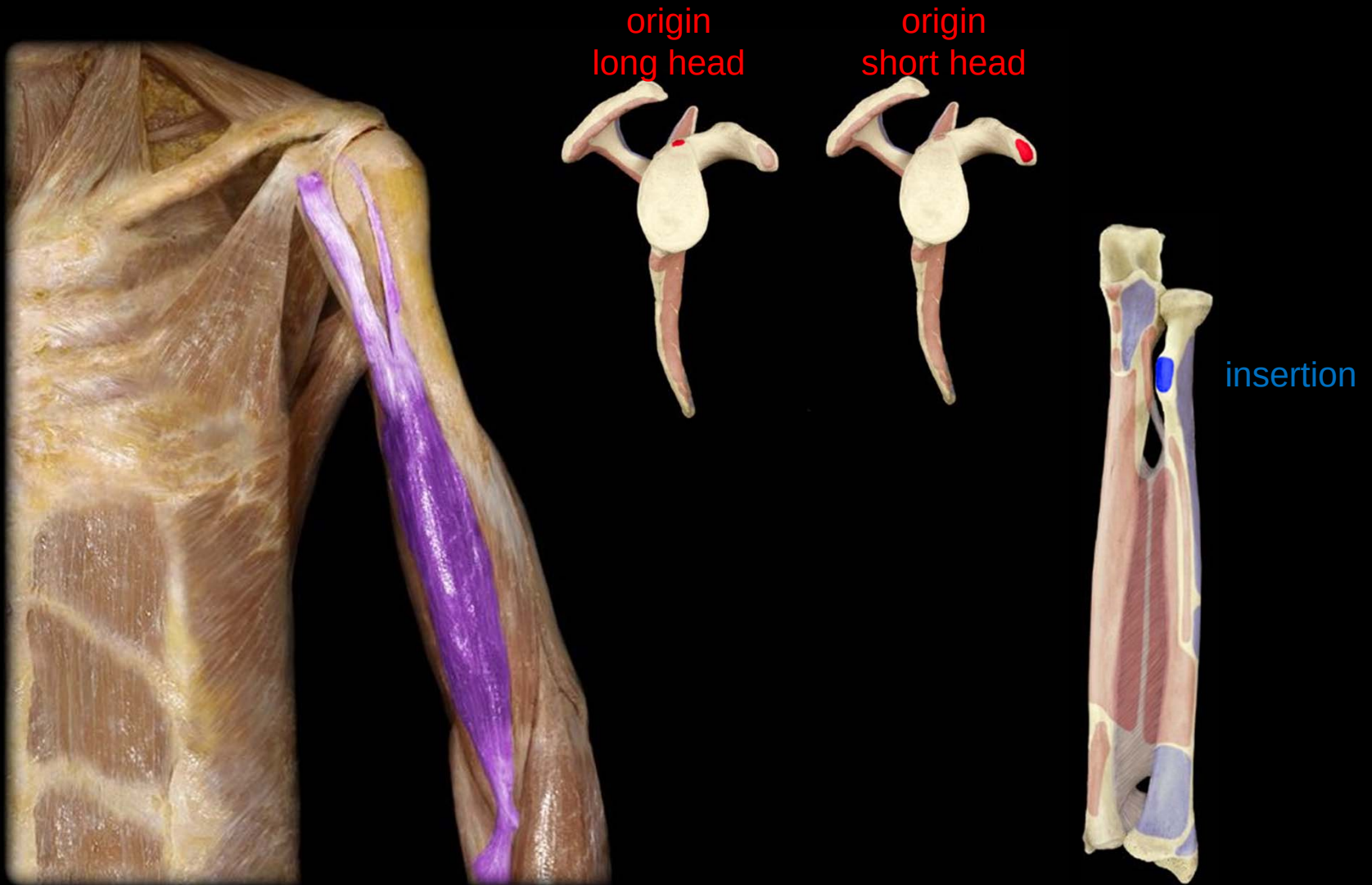

Muscles Acting on Forearm

Bellies in Brachium - Brachialis



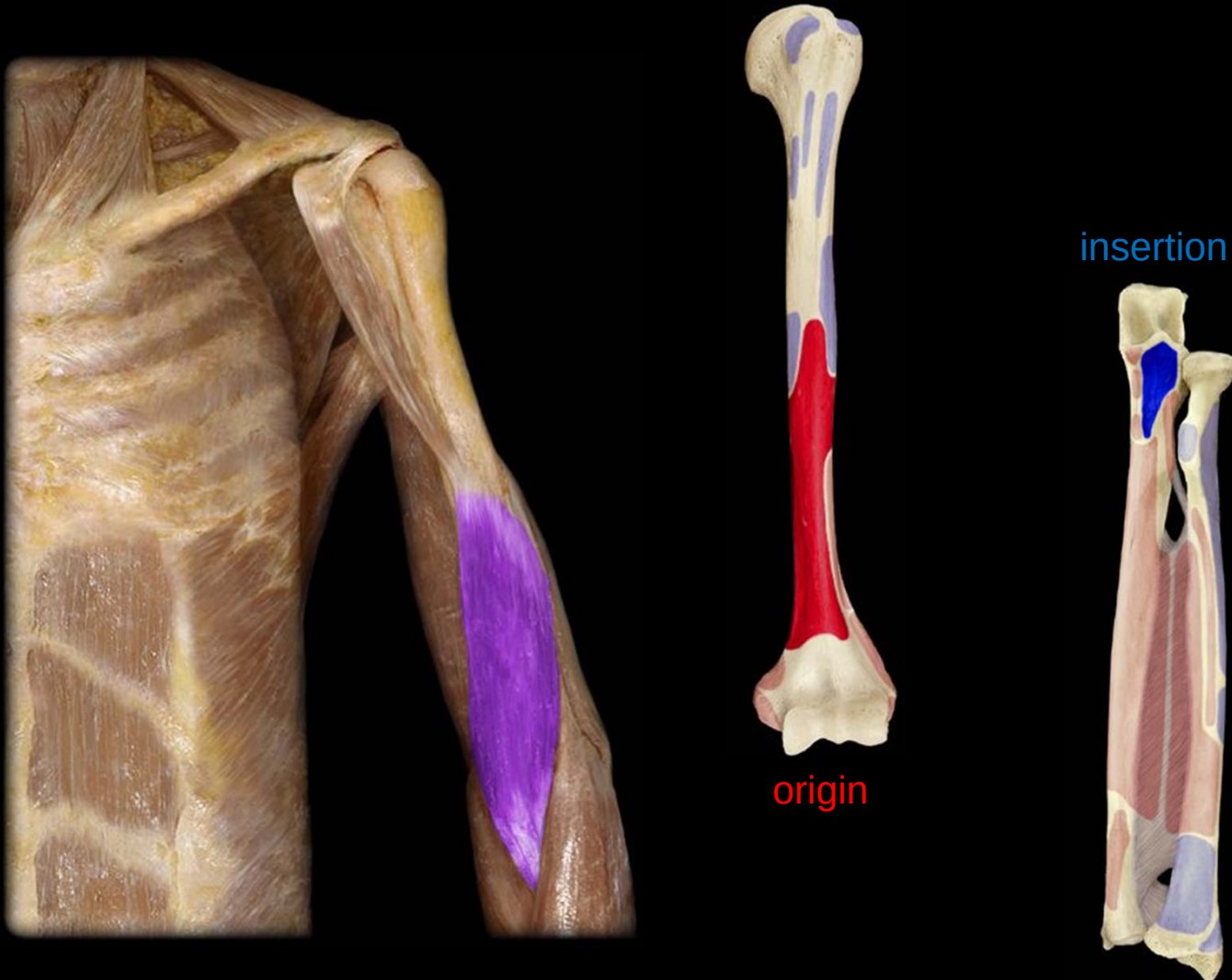

Muscles Acting on Forearm

Bellies in Brachium — Triceps Brachii



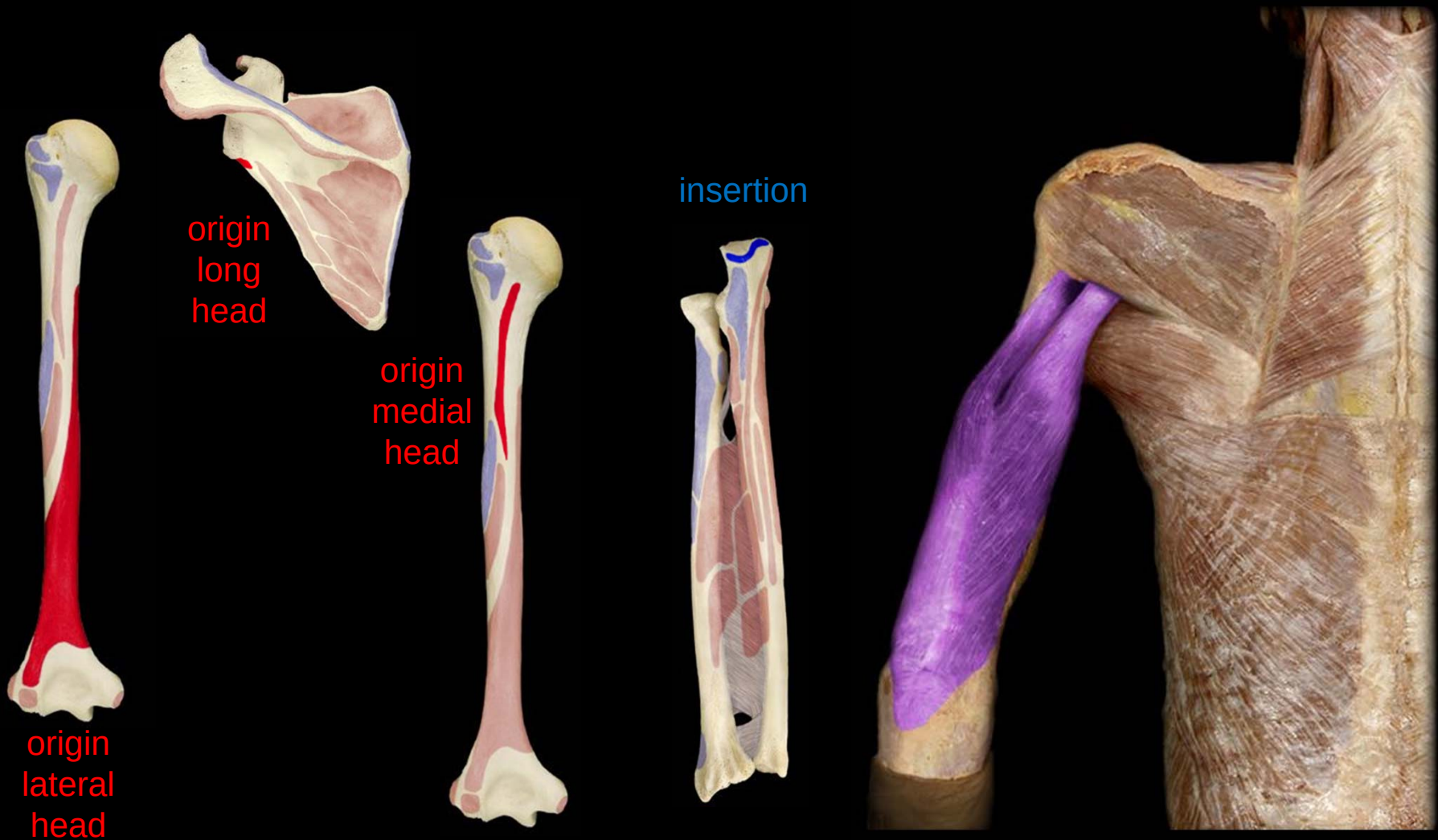

Muscles Acting on Forearm

Bellies in Antebrachium — Brachioradialis



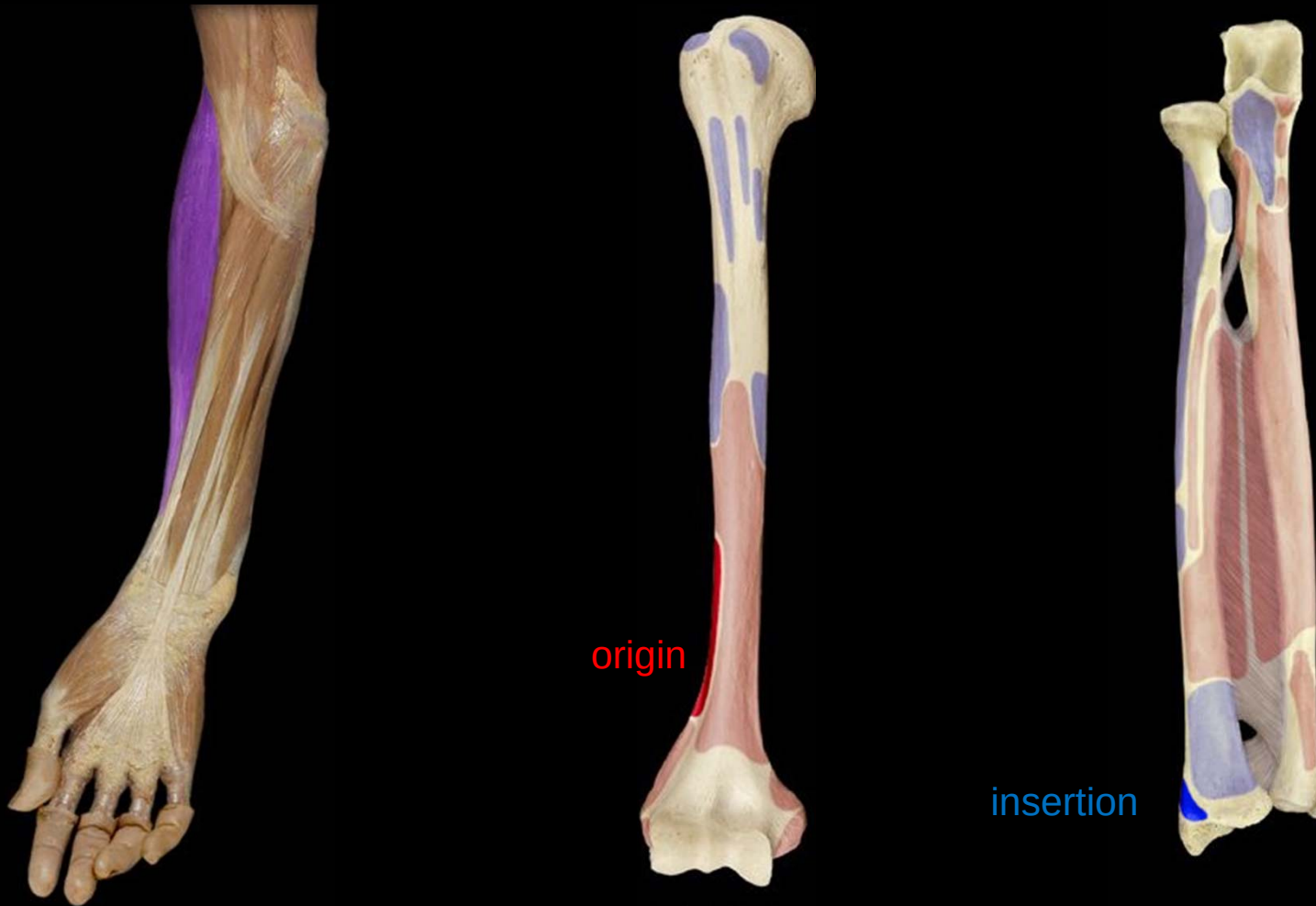

Pronator Teres

insertion

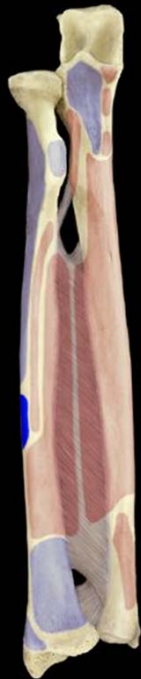

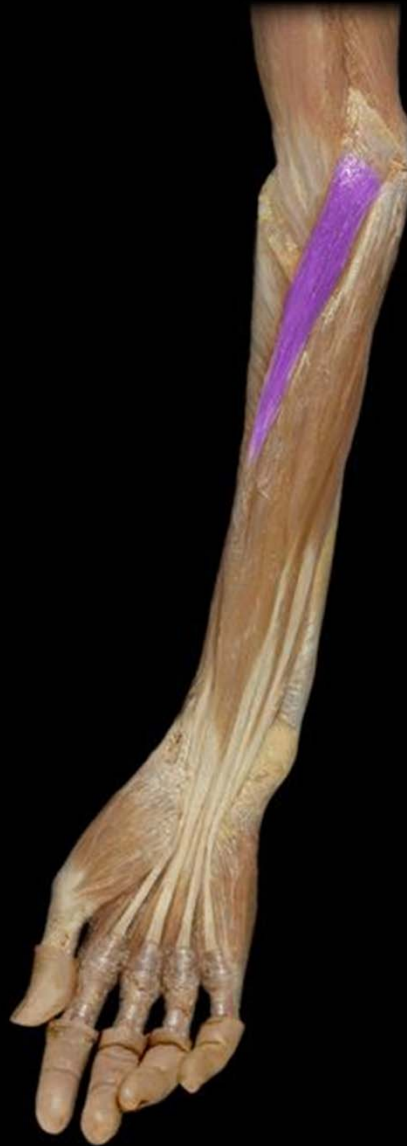

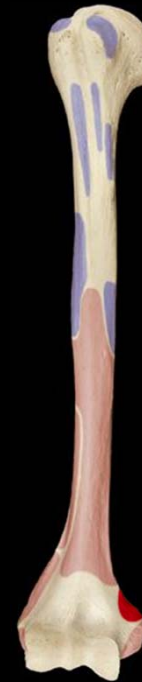

origins



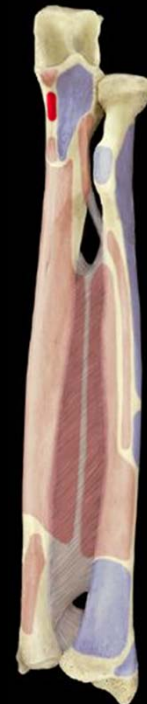

Muscles Acting on the Hip & Femur – Iliopsoas

insertion



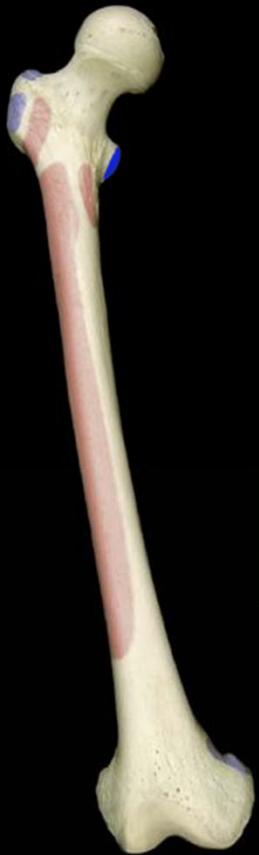

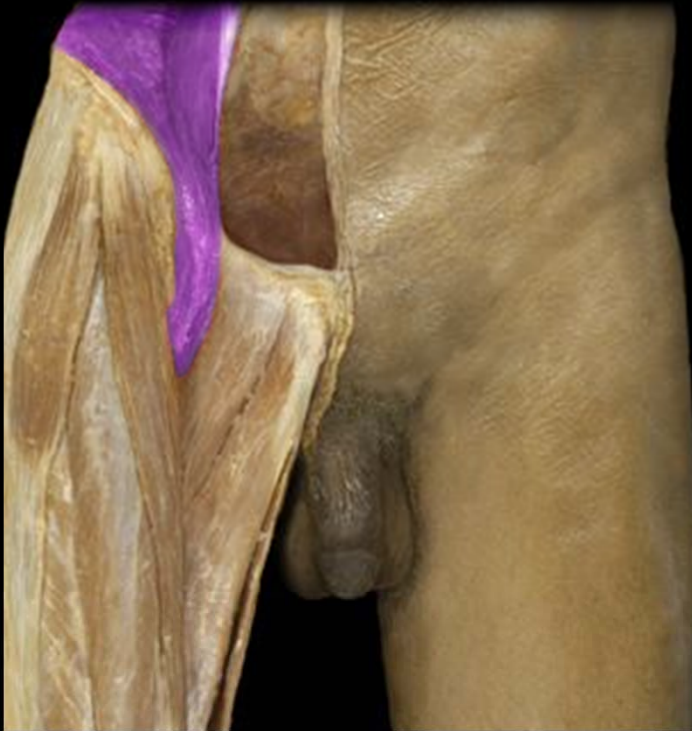

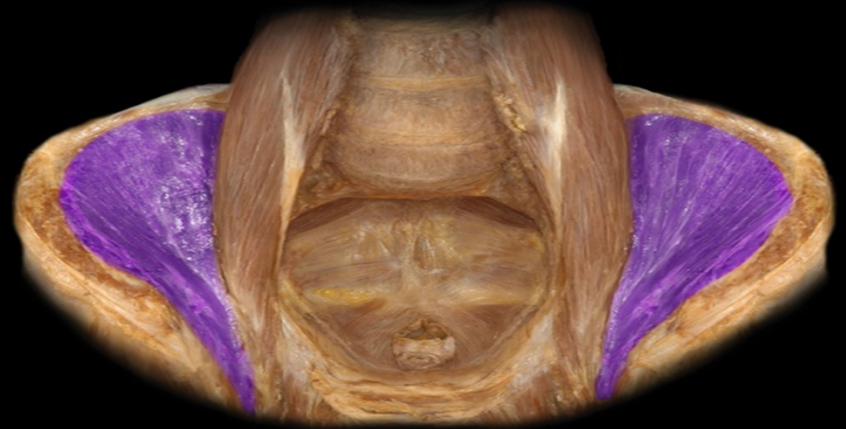

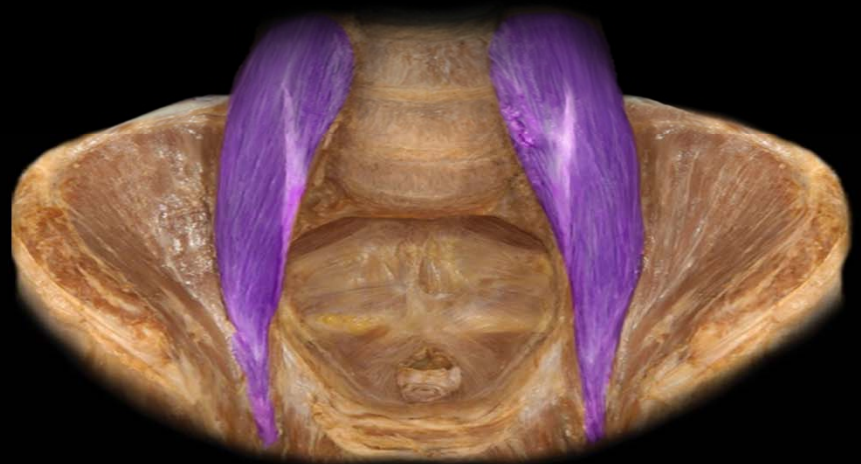

Muscles Acting on the Hip & Femur

– Iliacus



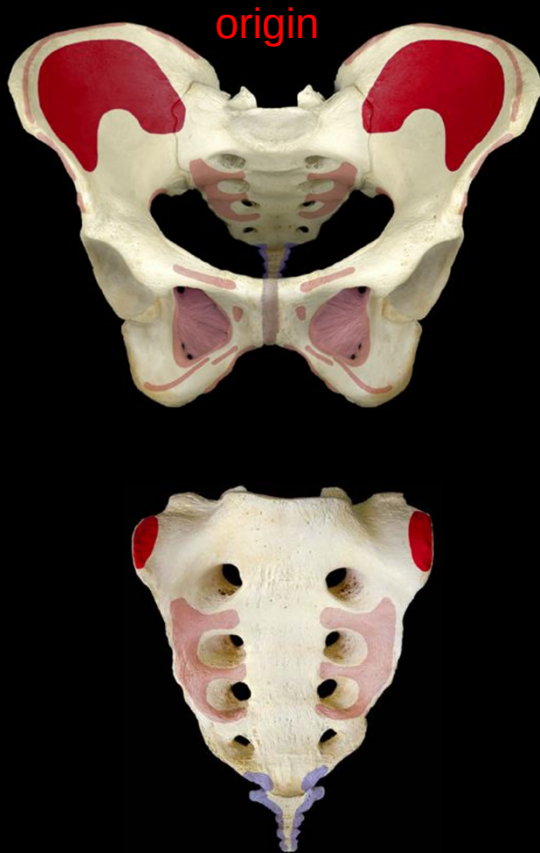

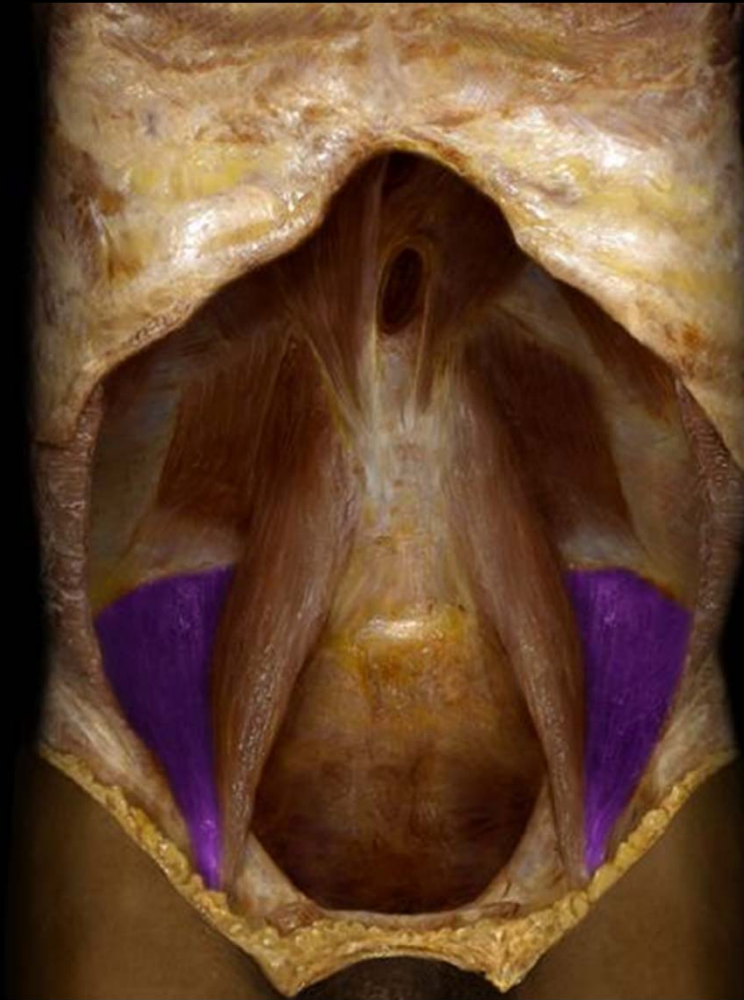

Muscles Acting on the Hip & Femur

– Psoas Major



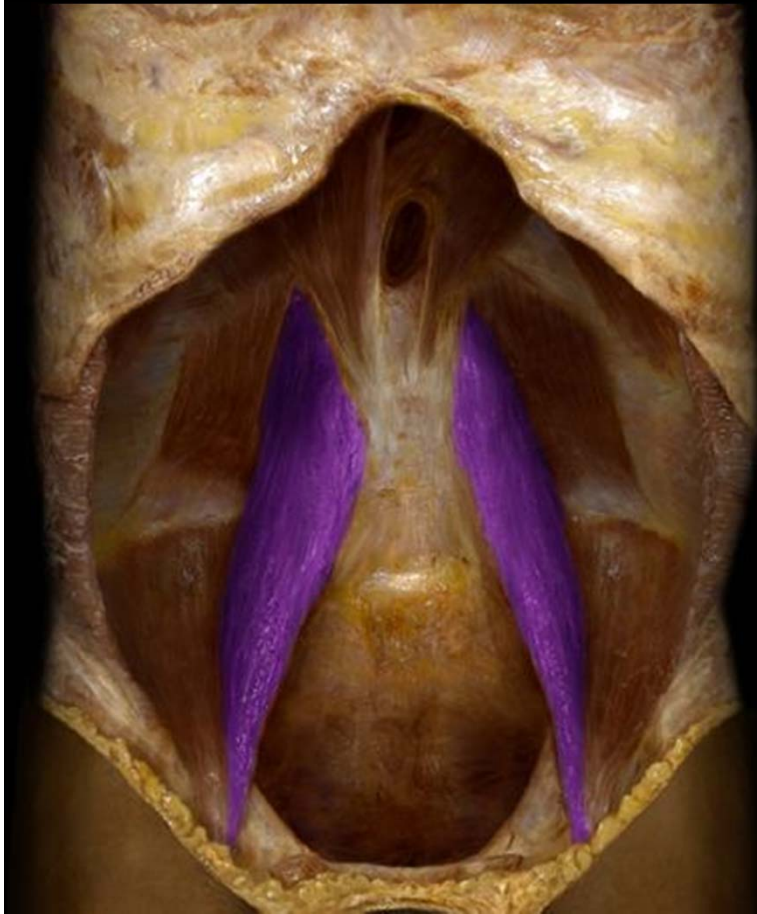

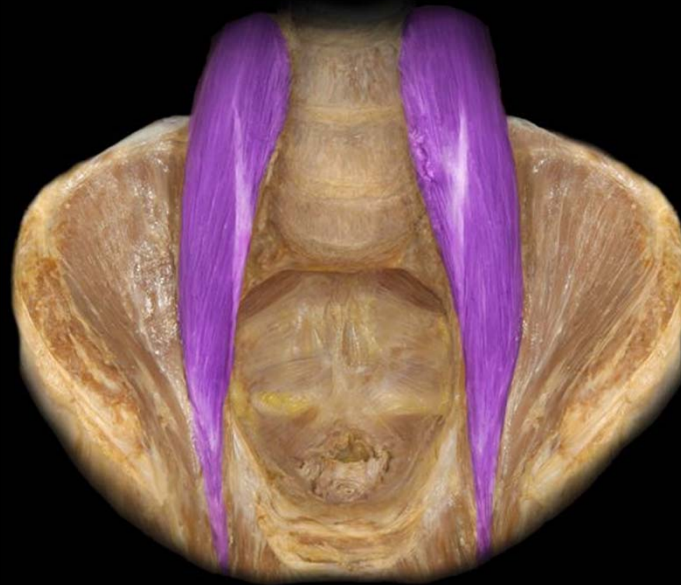

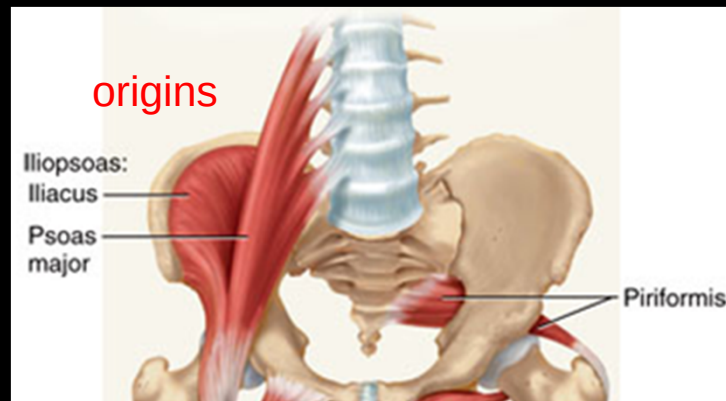

Muscles Acting on the Hip & Femur

– Deep Gluteal Muscles



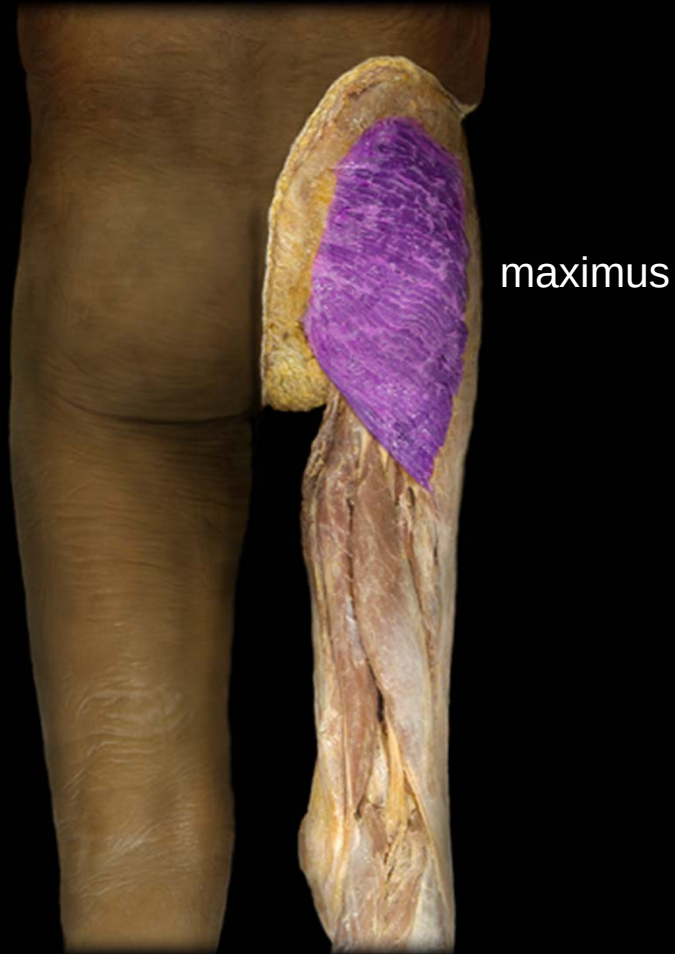

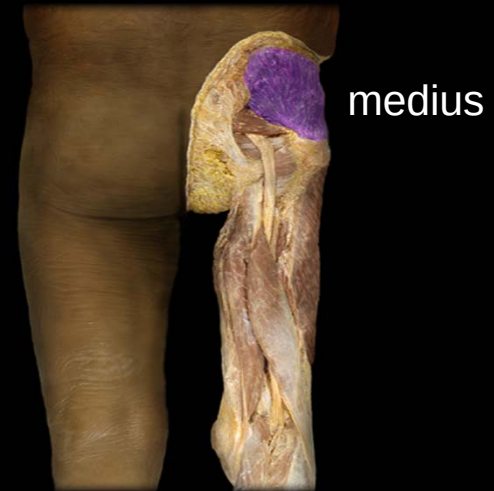

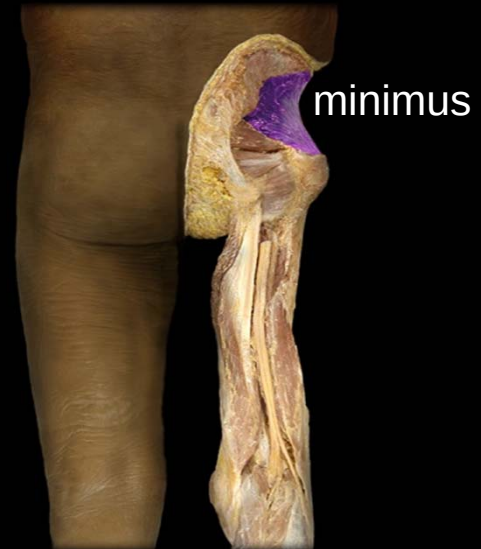

Muscles Acting on the Hip & Femur

– Gluteus Maximus



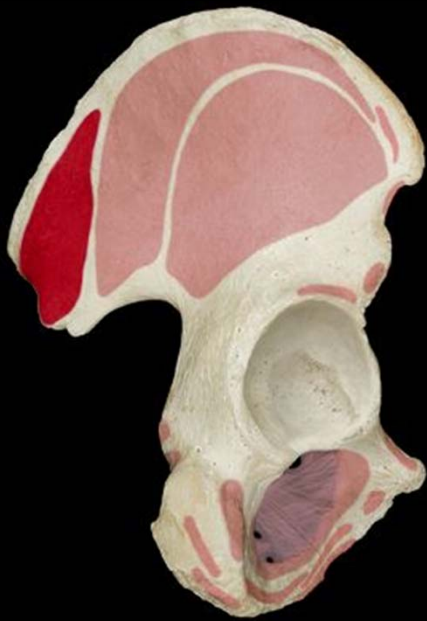

origin

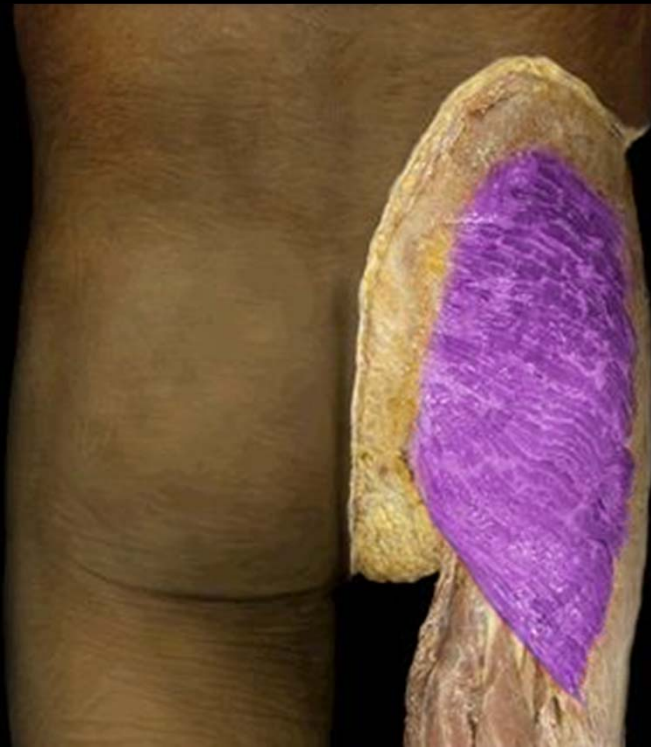

insertion

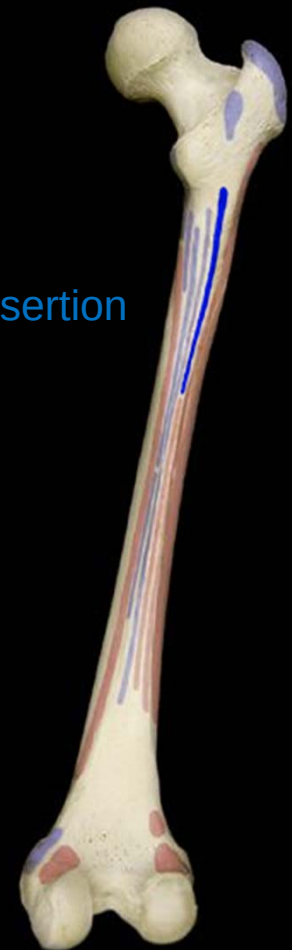

Muscles Acting on the Hip & Femur

– Gluteus Medius



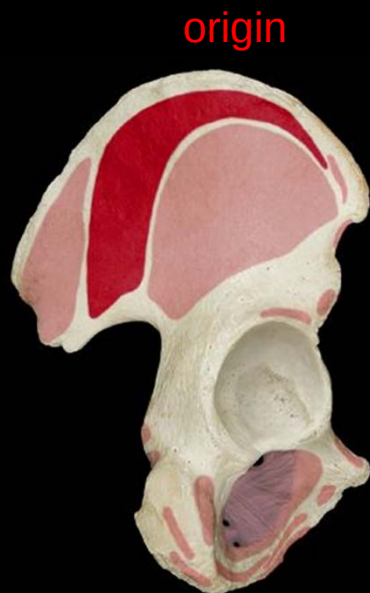

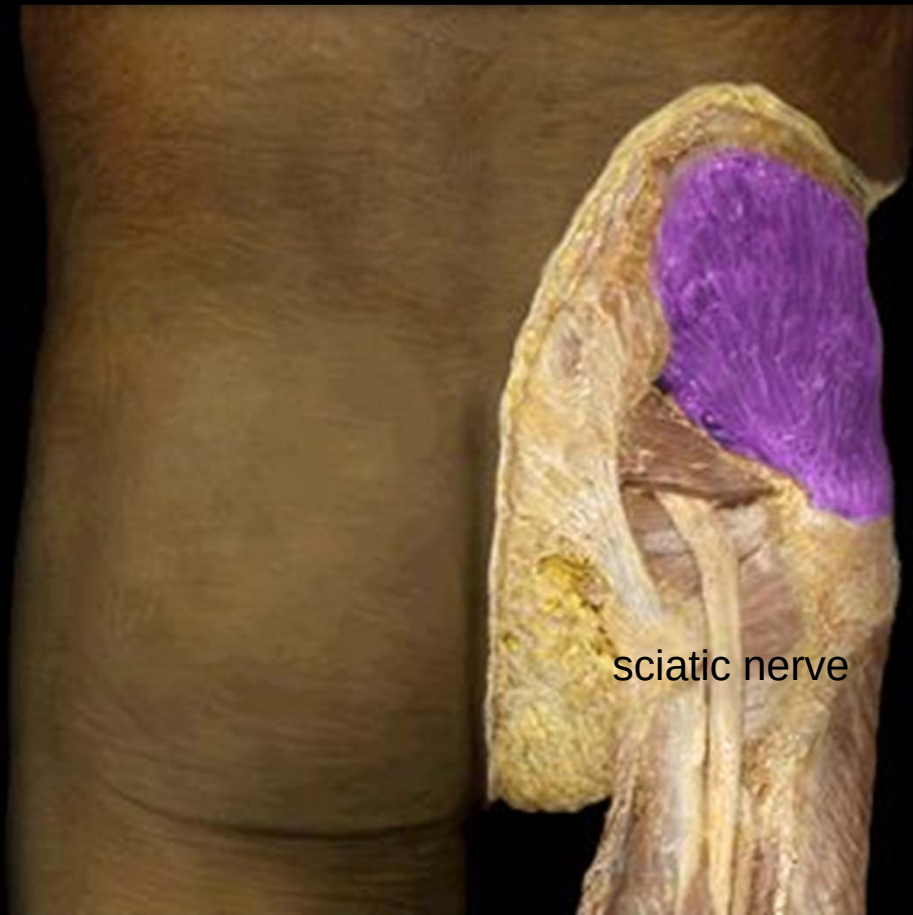

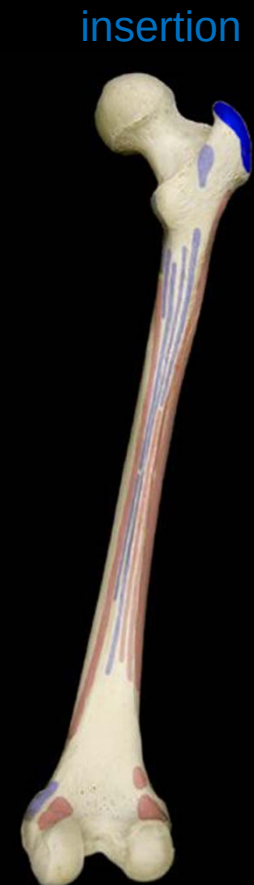

Muscles Acting on the Hip & Femur – Adductor Longus

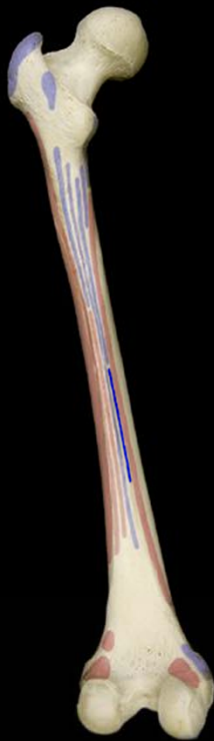

insertion

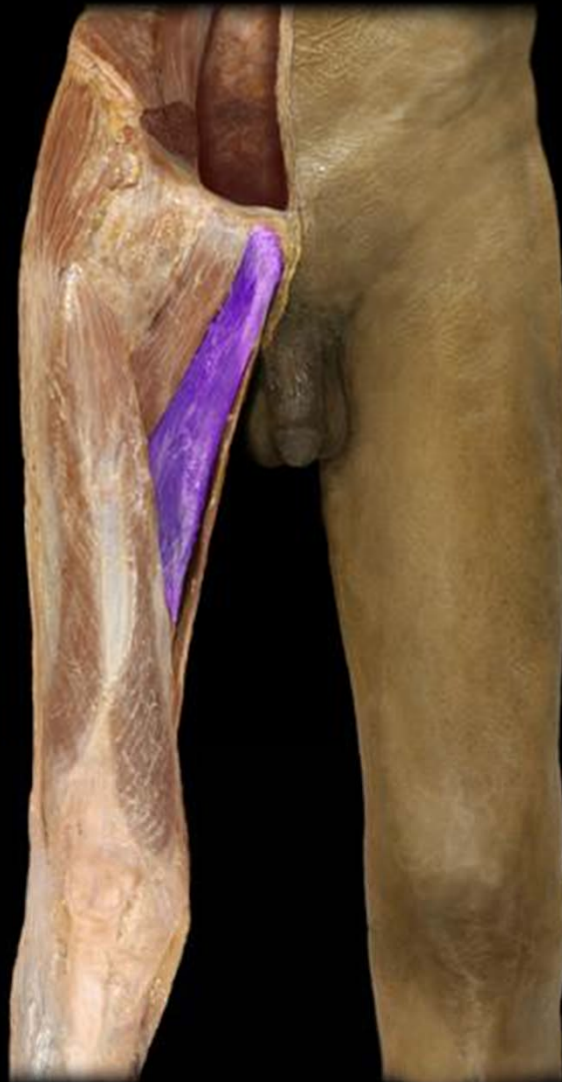

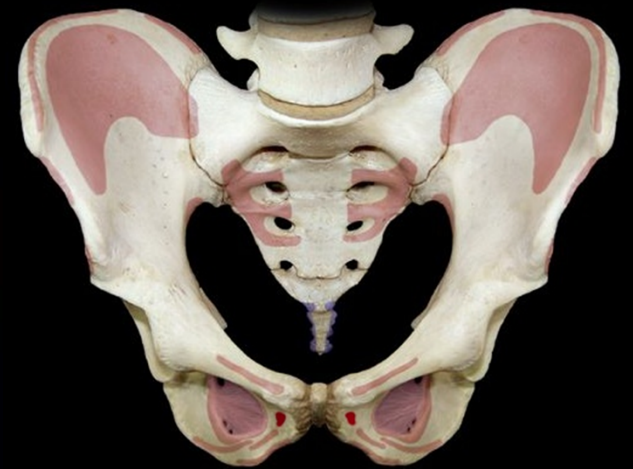

origin

Muscles Acting on the Hip & Femur – Adductor Magnus



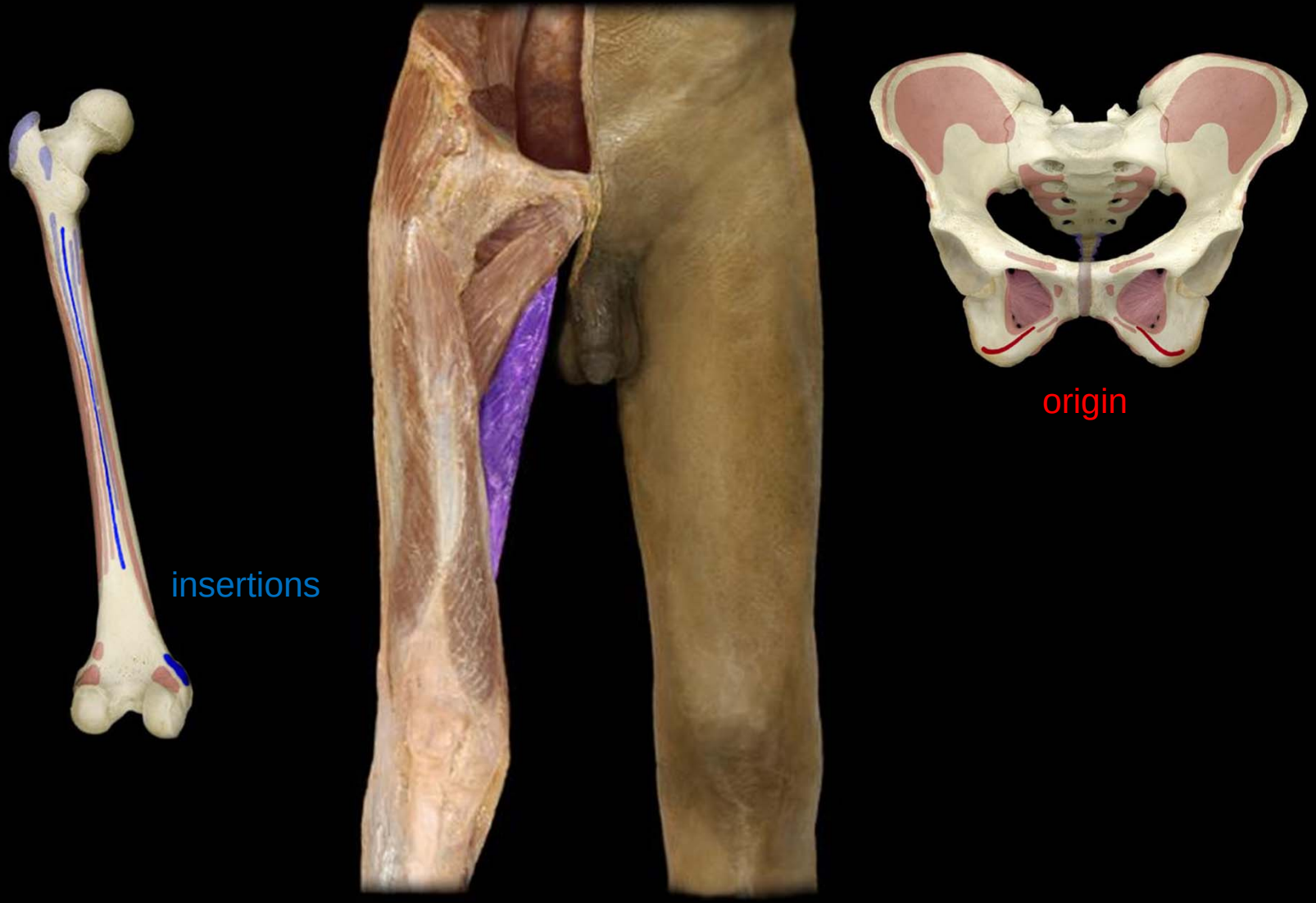

Muscles Acting on the Hip & Femur – Gracilis



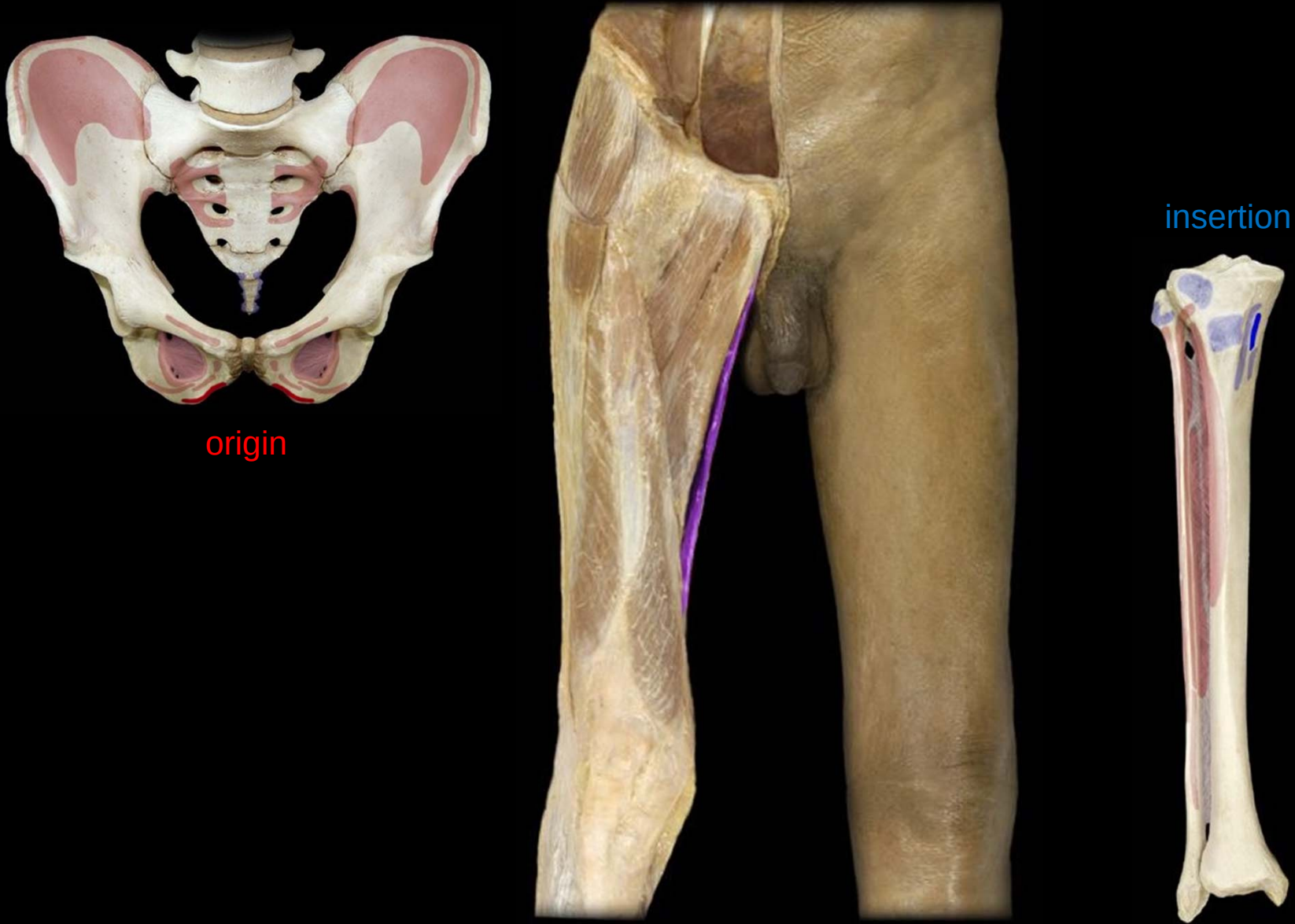

Muscles Acting on the Knee

Anterior (extensor) Compartment

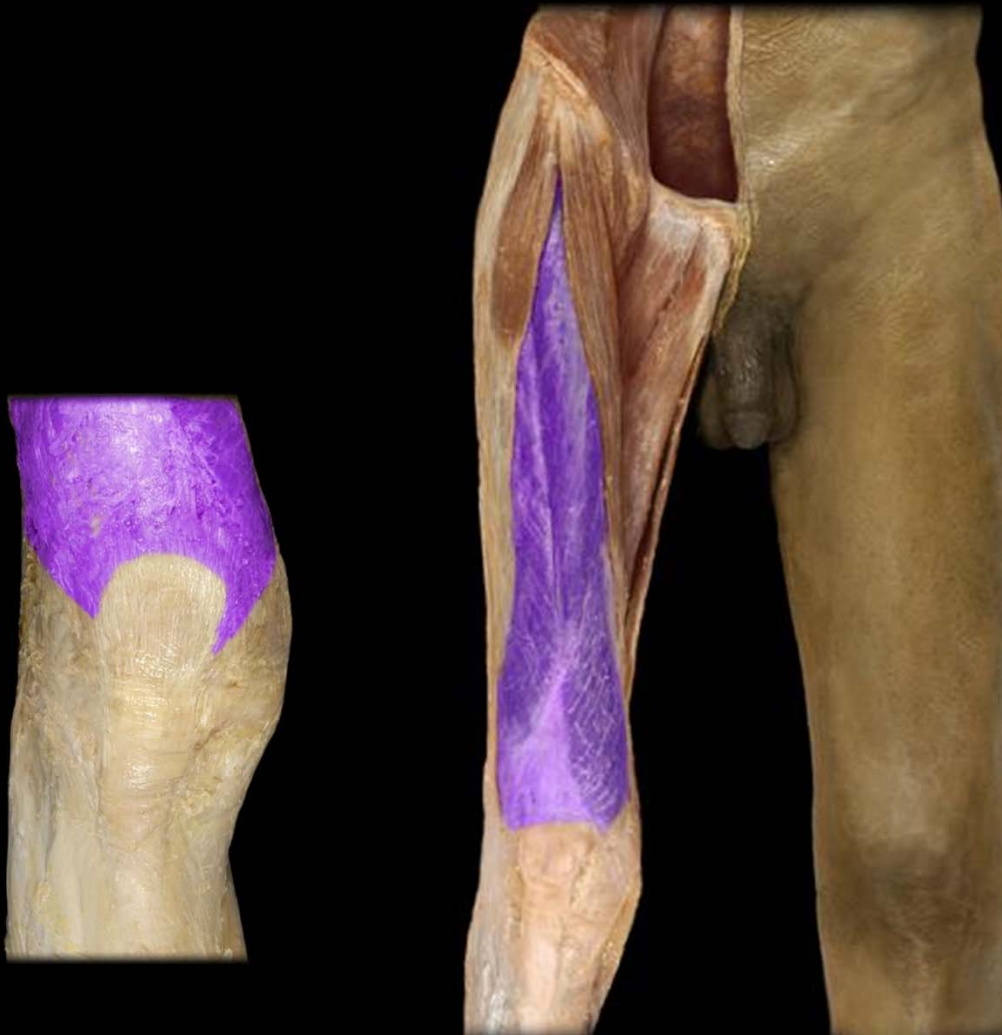

Quadriceps
femoris
group

rectus femoris
vastus lateralis
vastus medialis
vastus intermedius

Muscles Acting on the Knee

Anterior (extensor) Compartment



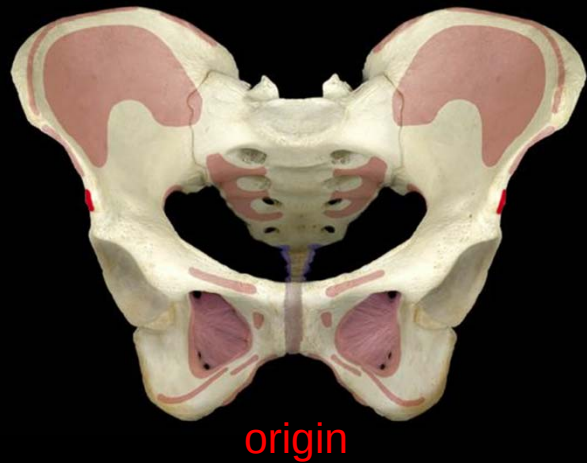

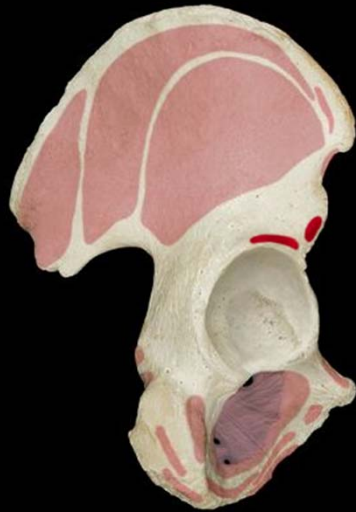

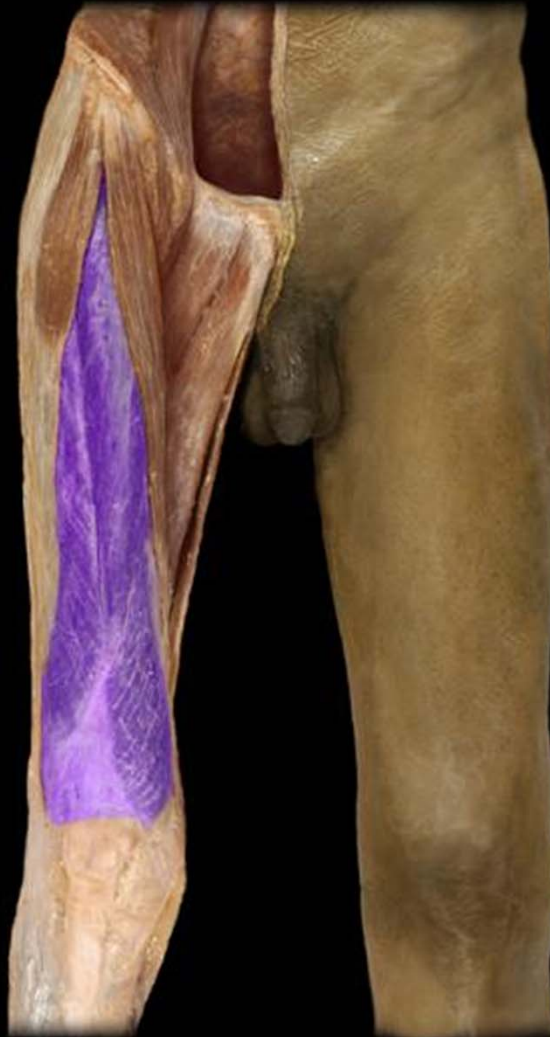

Rectus
femoris

Muscles Acting on the Knee

Anterior (extensor) Compartment



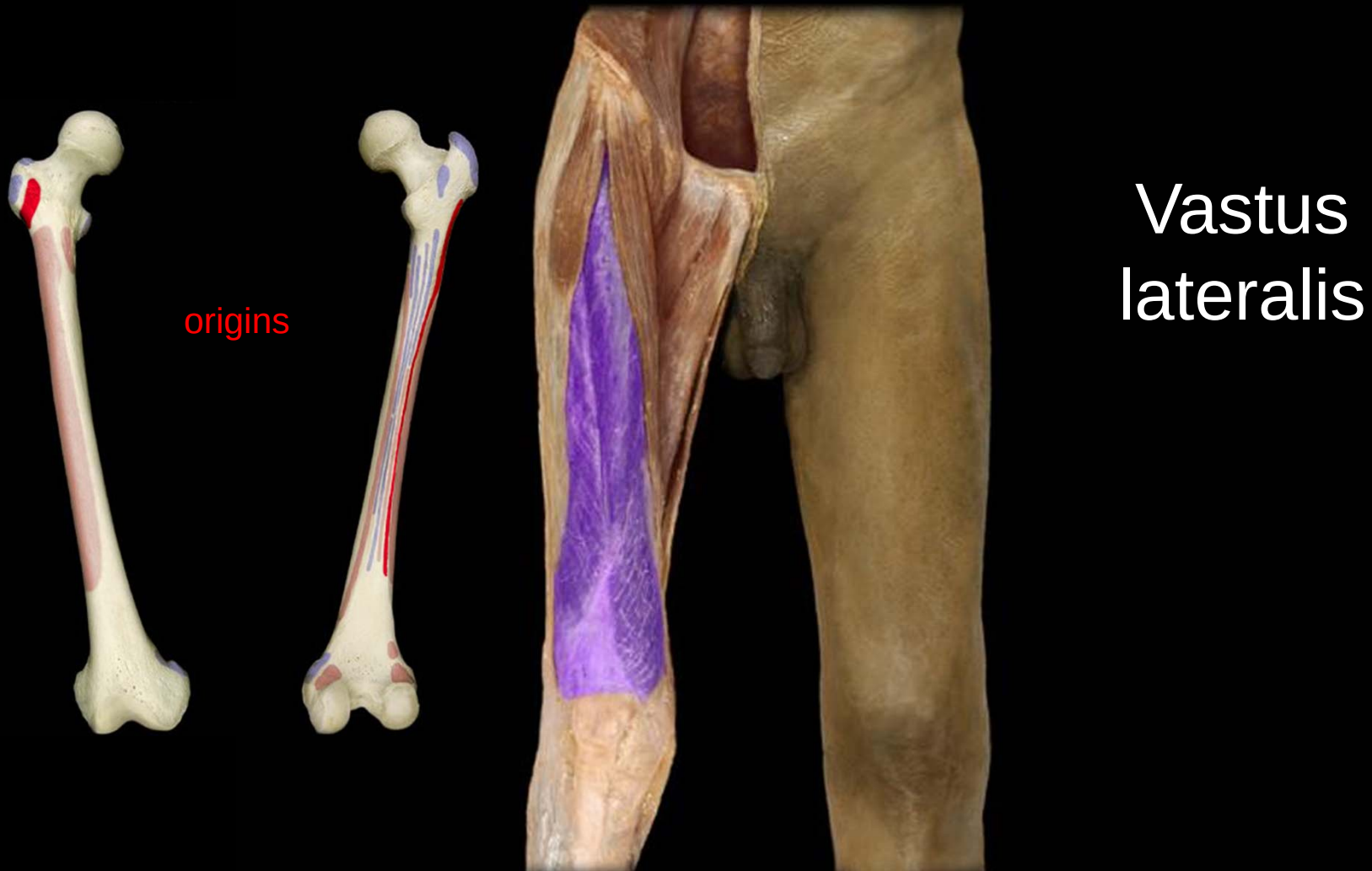

Muscles Acting on the Knee

Anterior (extensor) Compartment



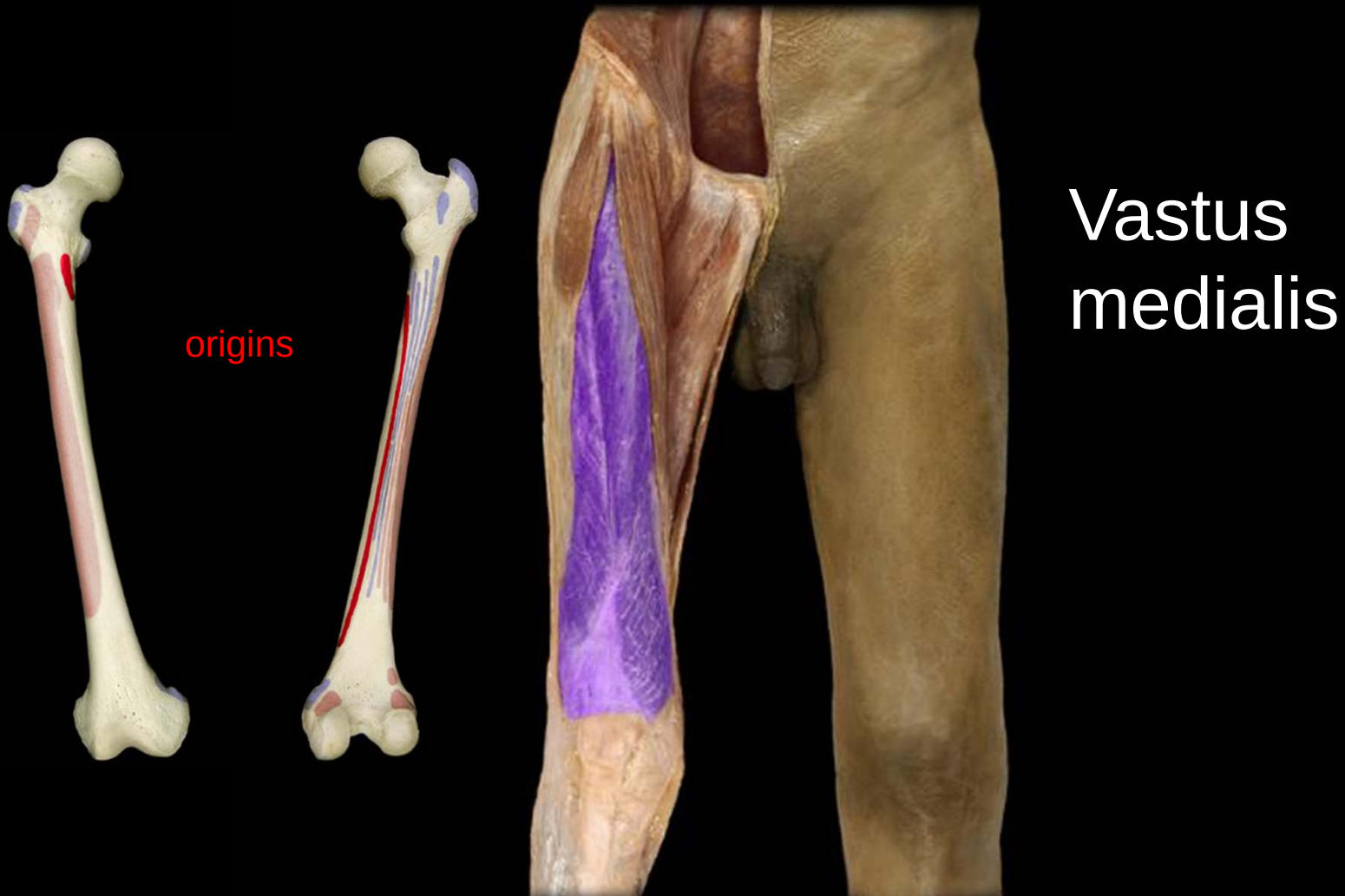

Muscles Acting on the Knee

Anterior (extensor) Compartment

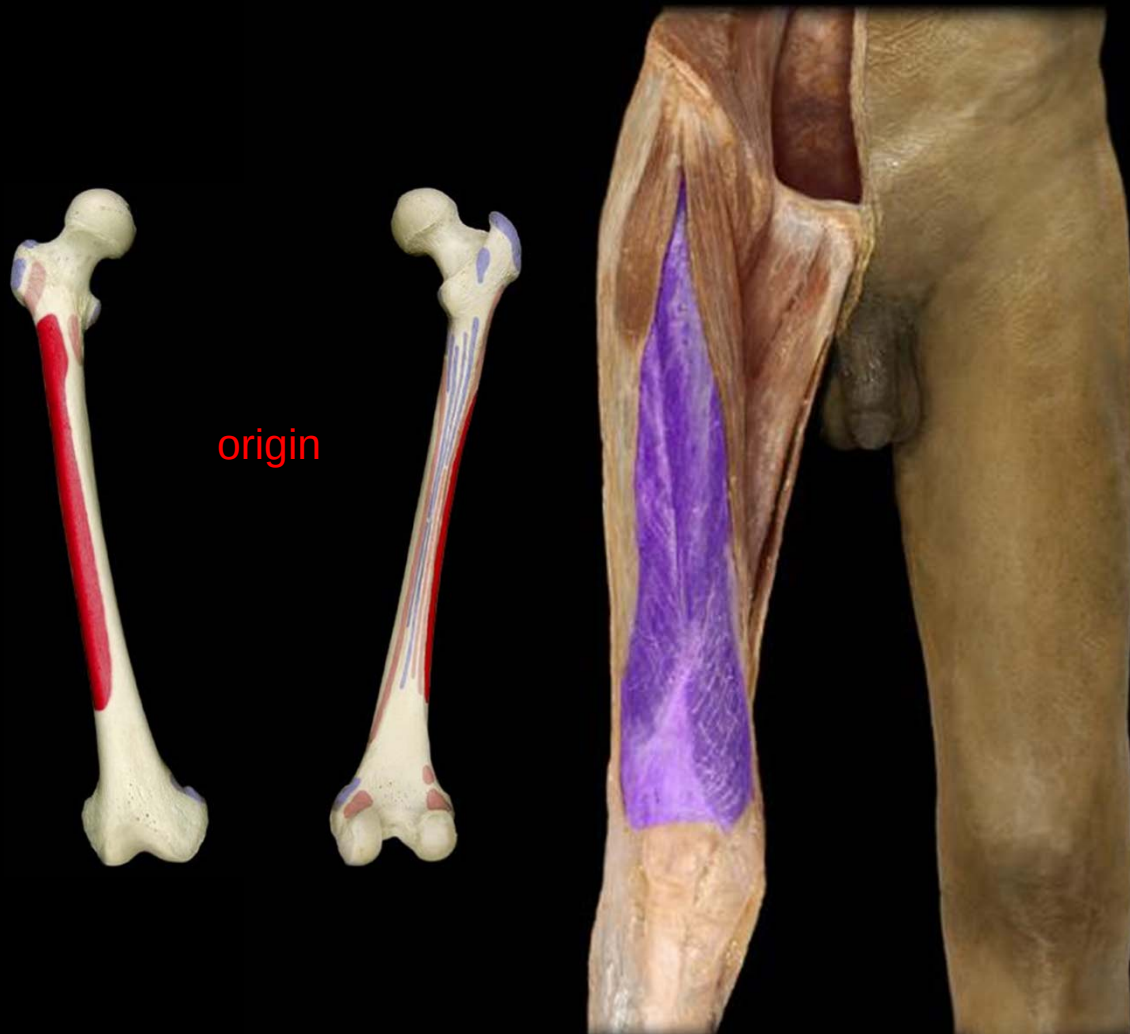

origin

Vastus
intermedius

Muscles Acting on the Knee

Anterior (extensor) Compartment



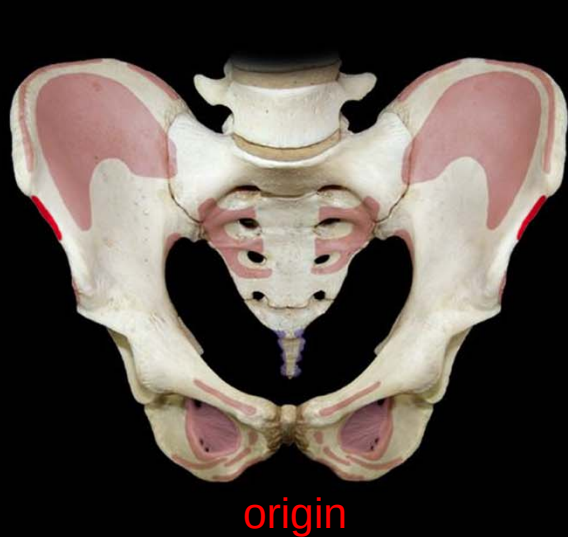

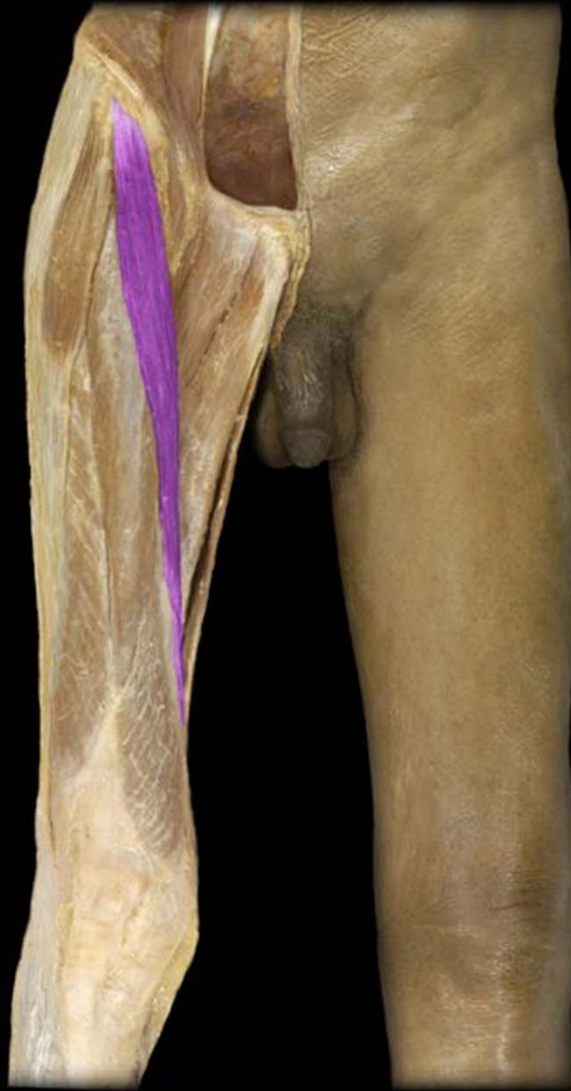

Sartorius

insertion



Muscles Acting on the
Knee
Posterior (flexor)
Compartment

Long head of
Biceps femoris m.

Semitendinosus m.

Hamstring Group

Semimembranosus m.

Short head of Biceps
femoris m.



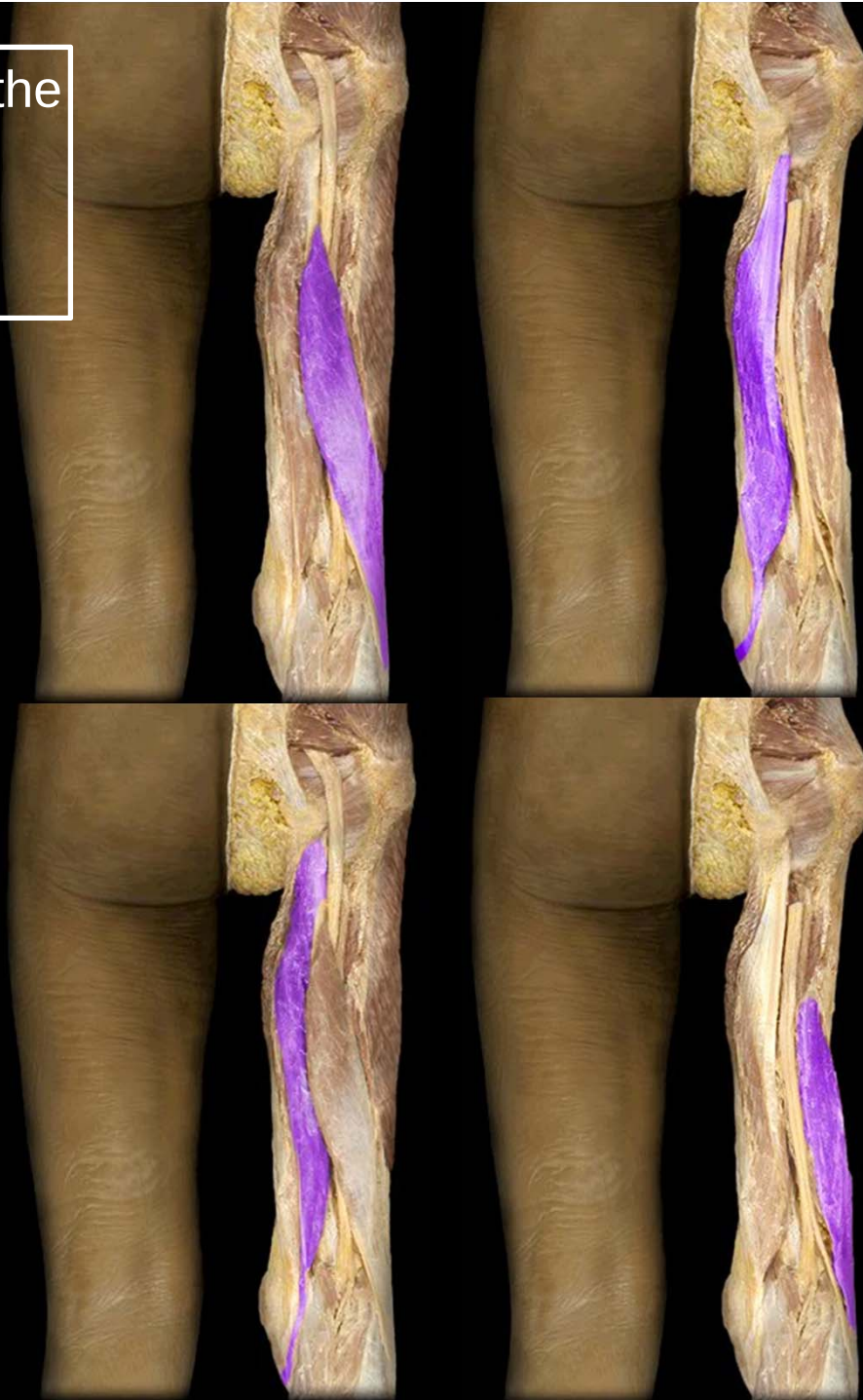

Muscles Acting on the Knee

Posterior (flexor) Compartment

Semitendinosus



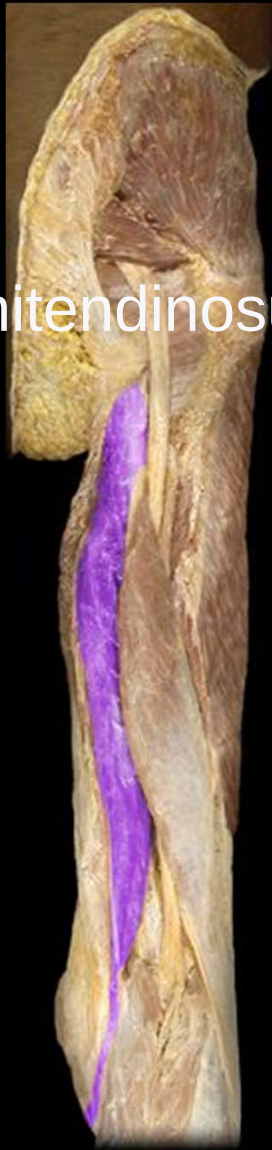

Semimembranosus



Biceps femoris



short head



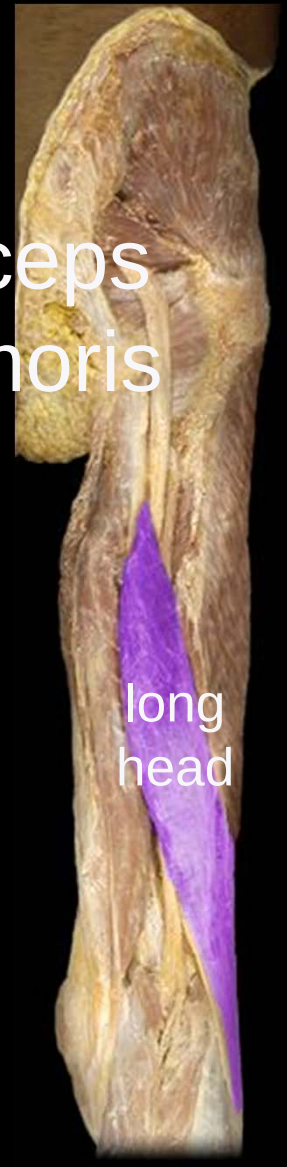

long head

Muscles Acting on the Knee

Posterior (flexor) Compartment



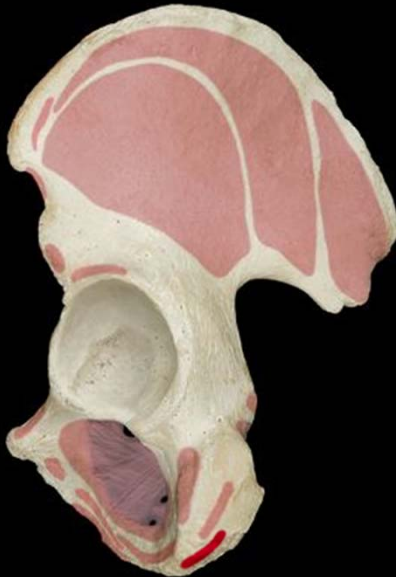

origin

insertion



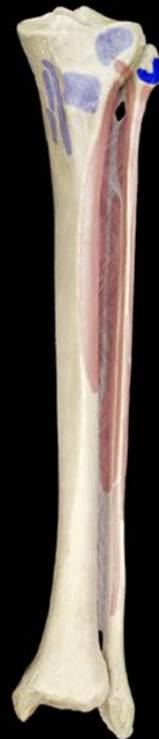

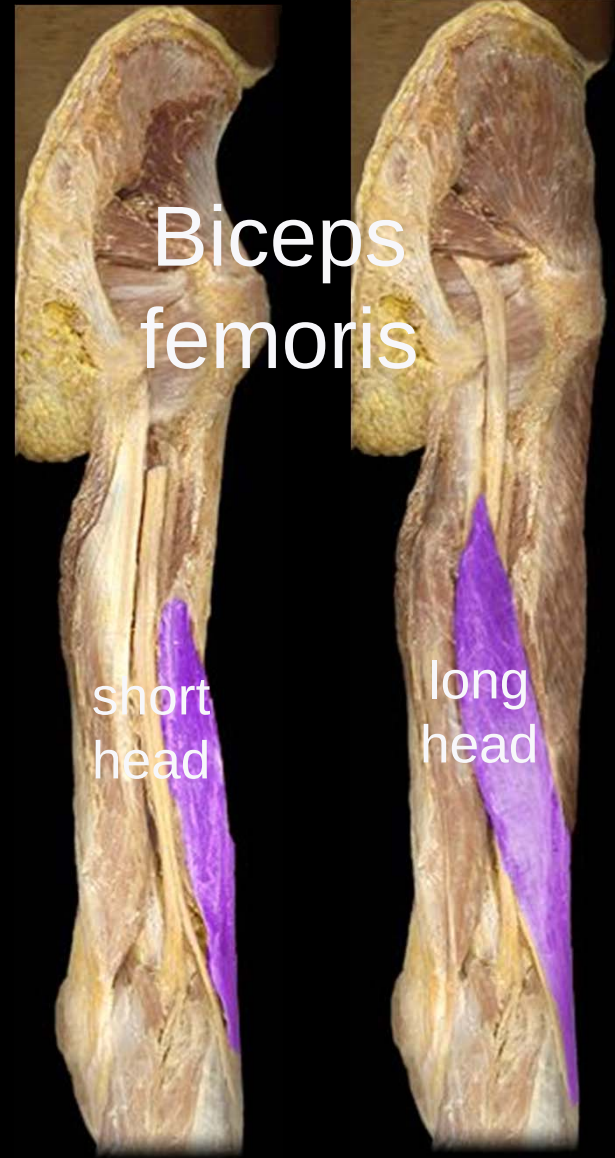

Muscles Acting on the Knee

Posterior (flexor) Compartment



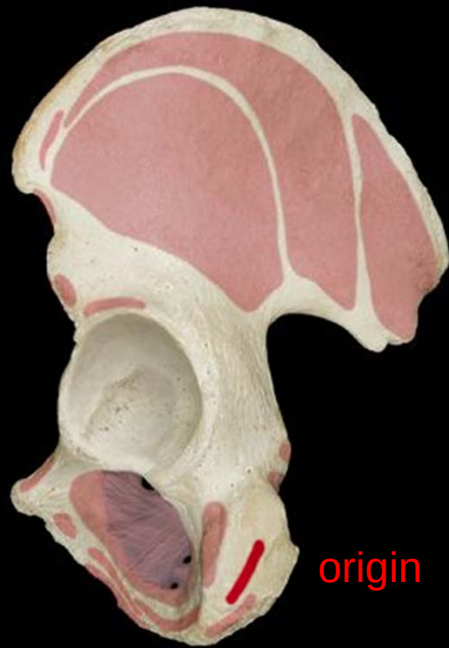

origin

Semimembranosus



insertion



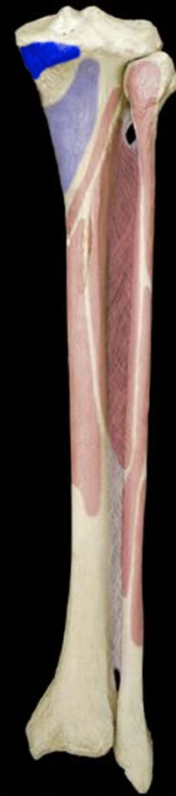

Muscles Acting on the Knee

Posterior (flexor) Compartment



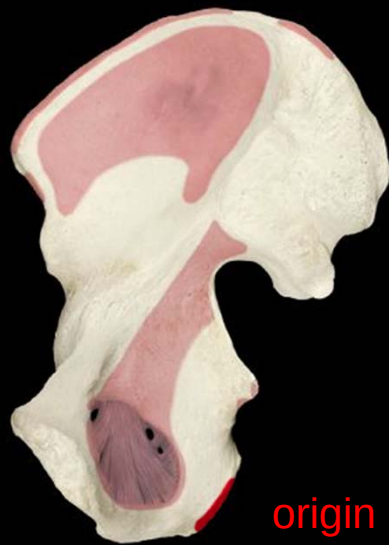

Semitendinosus

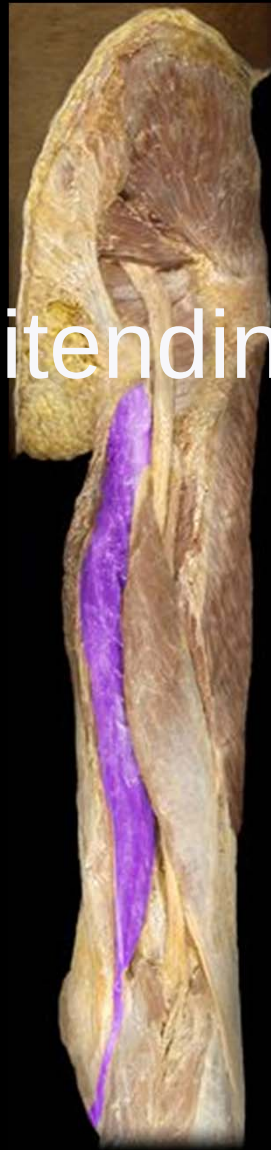

insertion



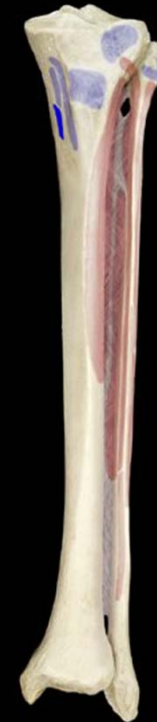

Muscles Acting on the Foot Anterior Compartment

Extensor
digitorum
longus



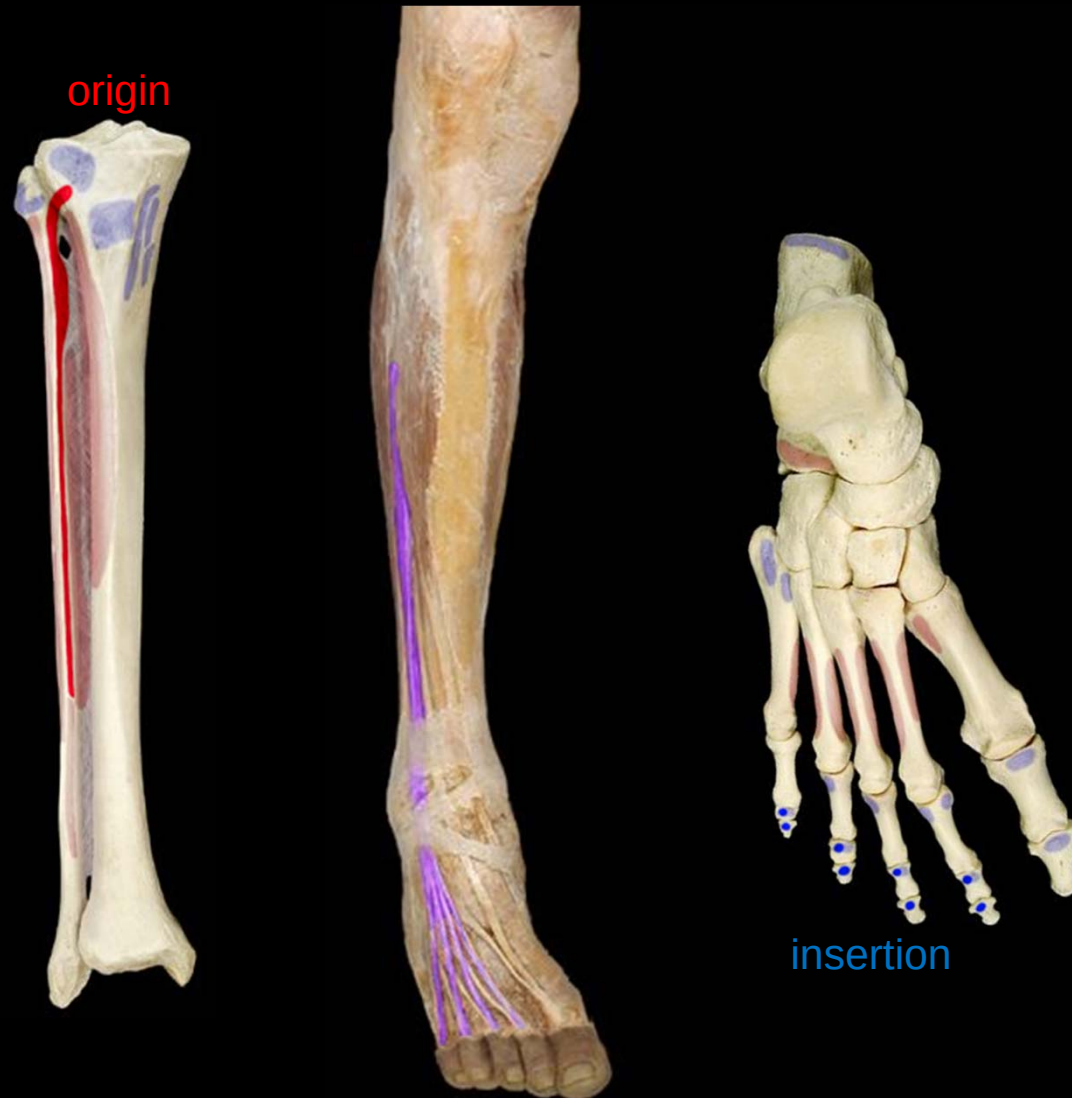

Muscles Acting on the Foot

Anterior Compartment

Tibialis anterior



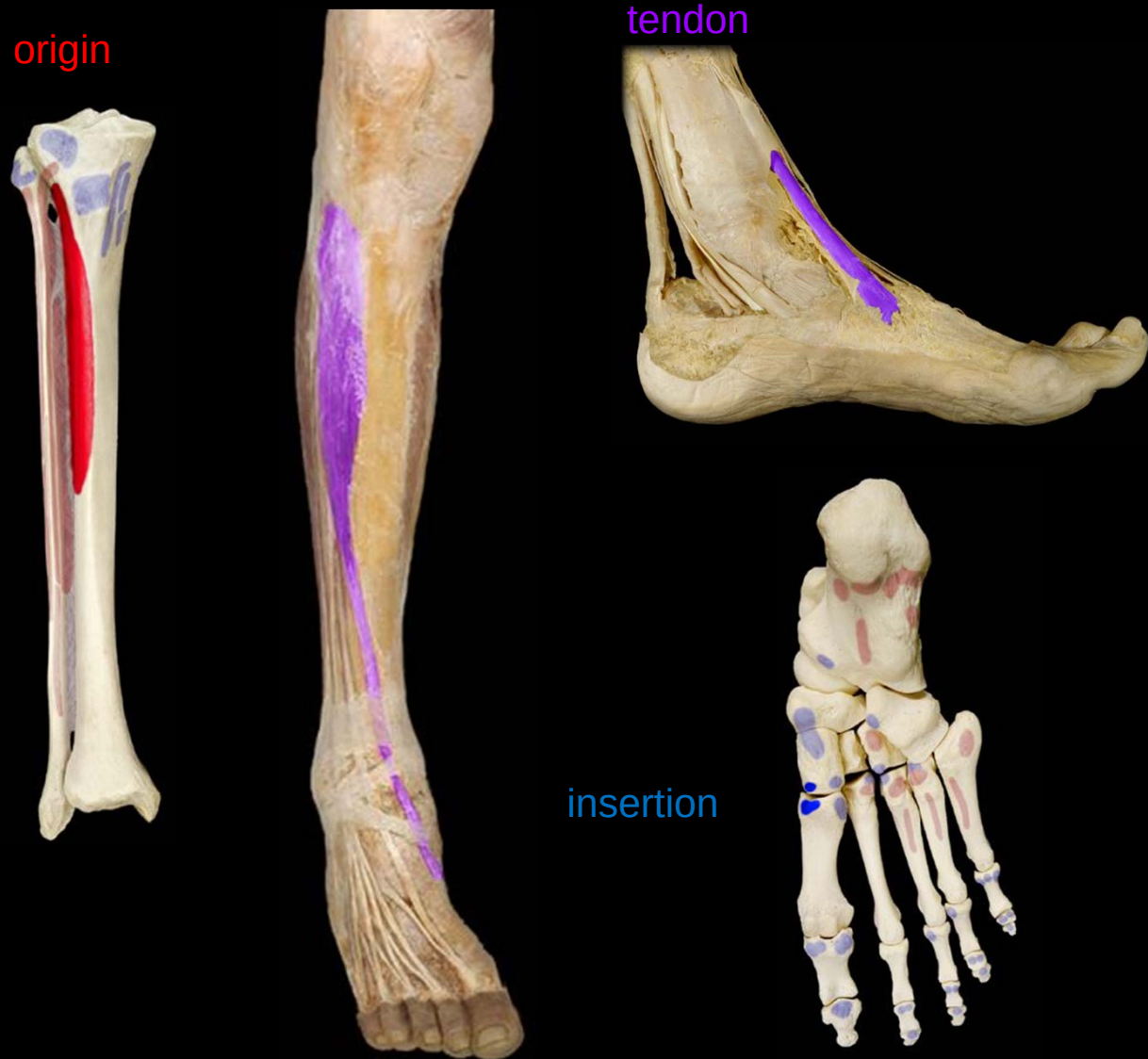

Muscles Acting on the Foot

Posterior Compartment – sup.

Gastrocnemius



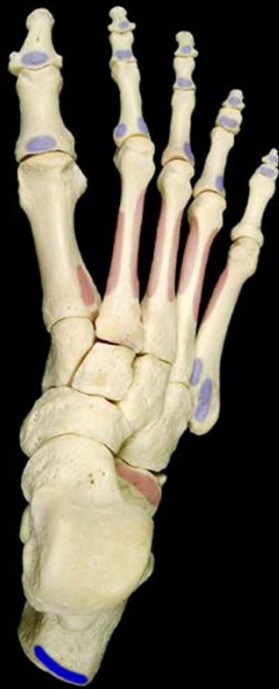

insertion



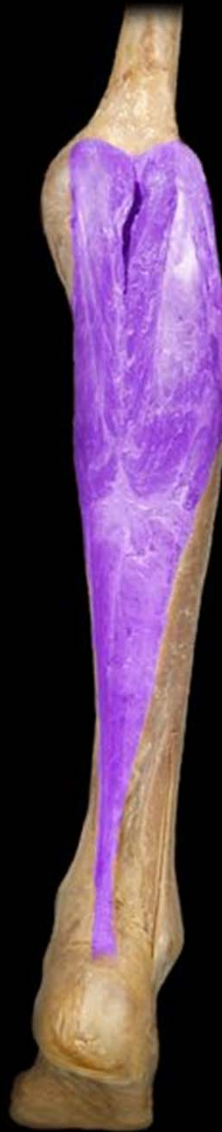

Achilles
tendon



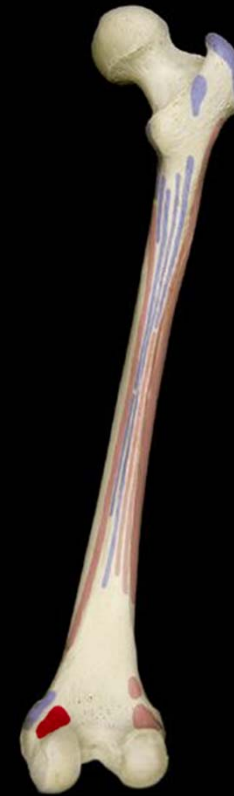

medial
head



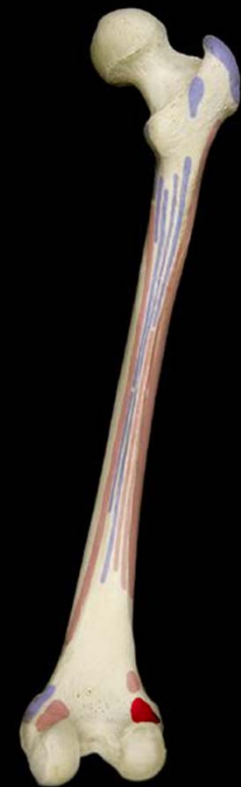

origins

lateral
head

Muscles Acting on the Foot

Posterior Compartment – sup.

Soleus

